



Fig. 1

Prefrontal Area

Fig. 2a

Frontal Lobe



Fig. 2b

Sensorimotor



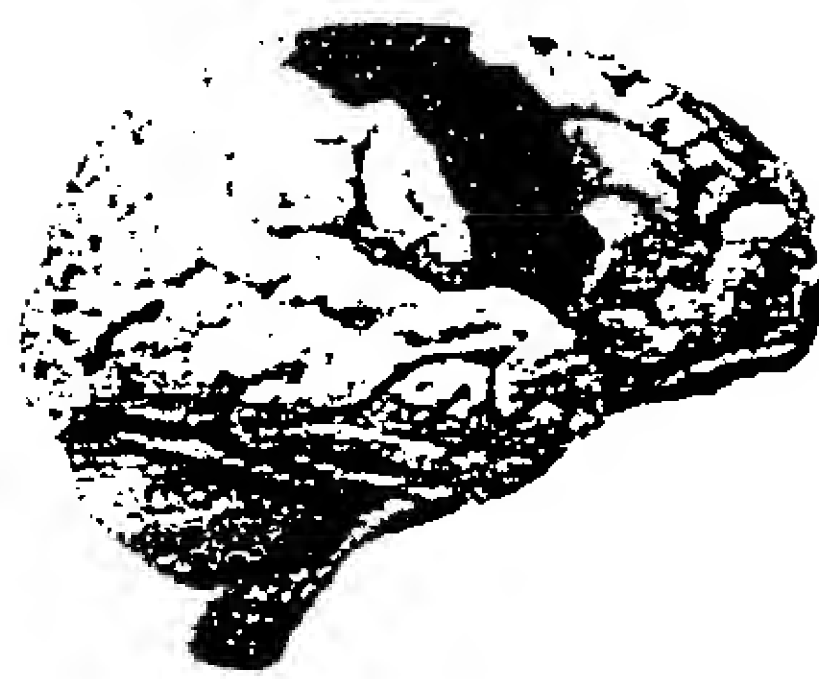

Fig. 2c

Parietal Lobe



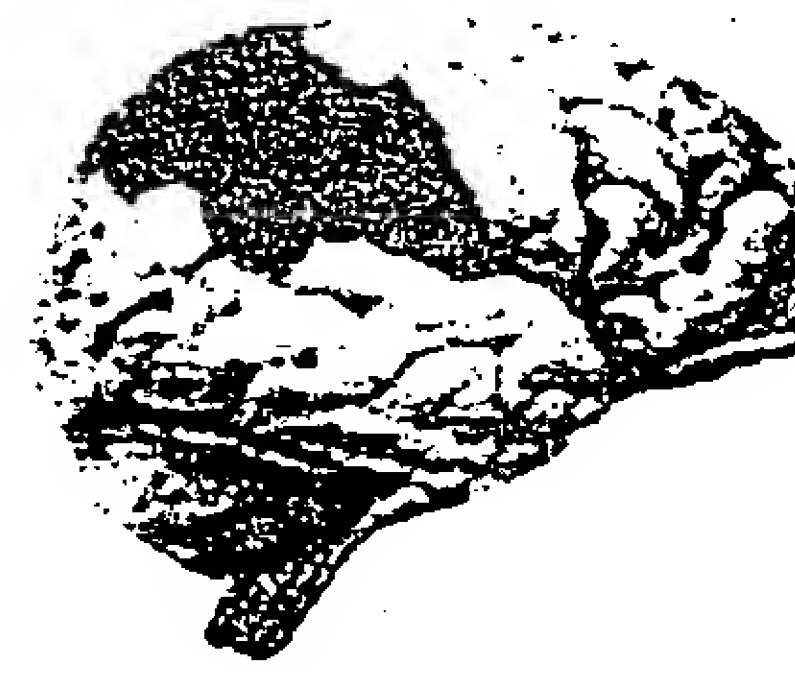

Fig. 2d

Occipital Lobe

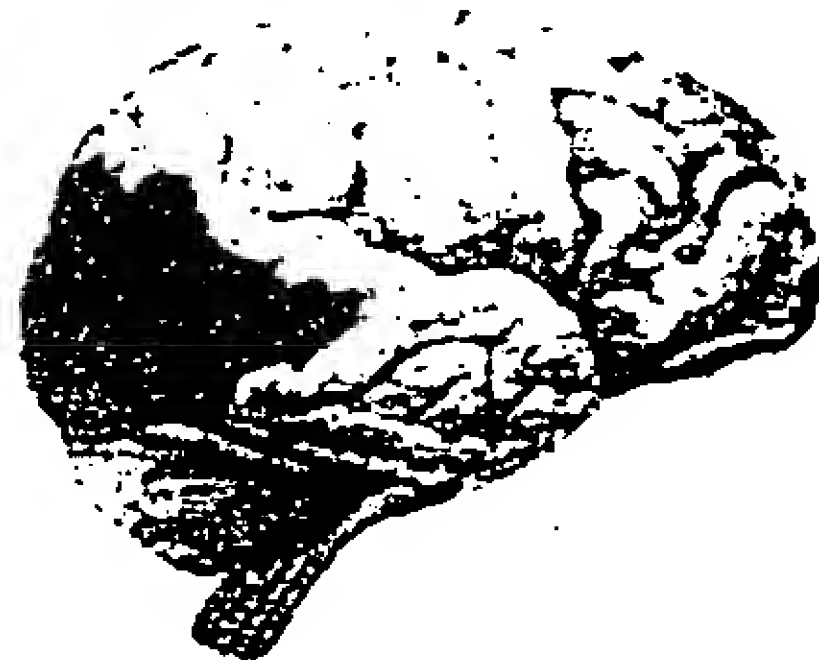

Fig. 2e

Temporal Lobe

Fig. 2f



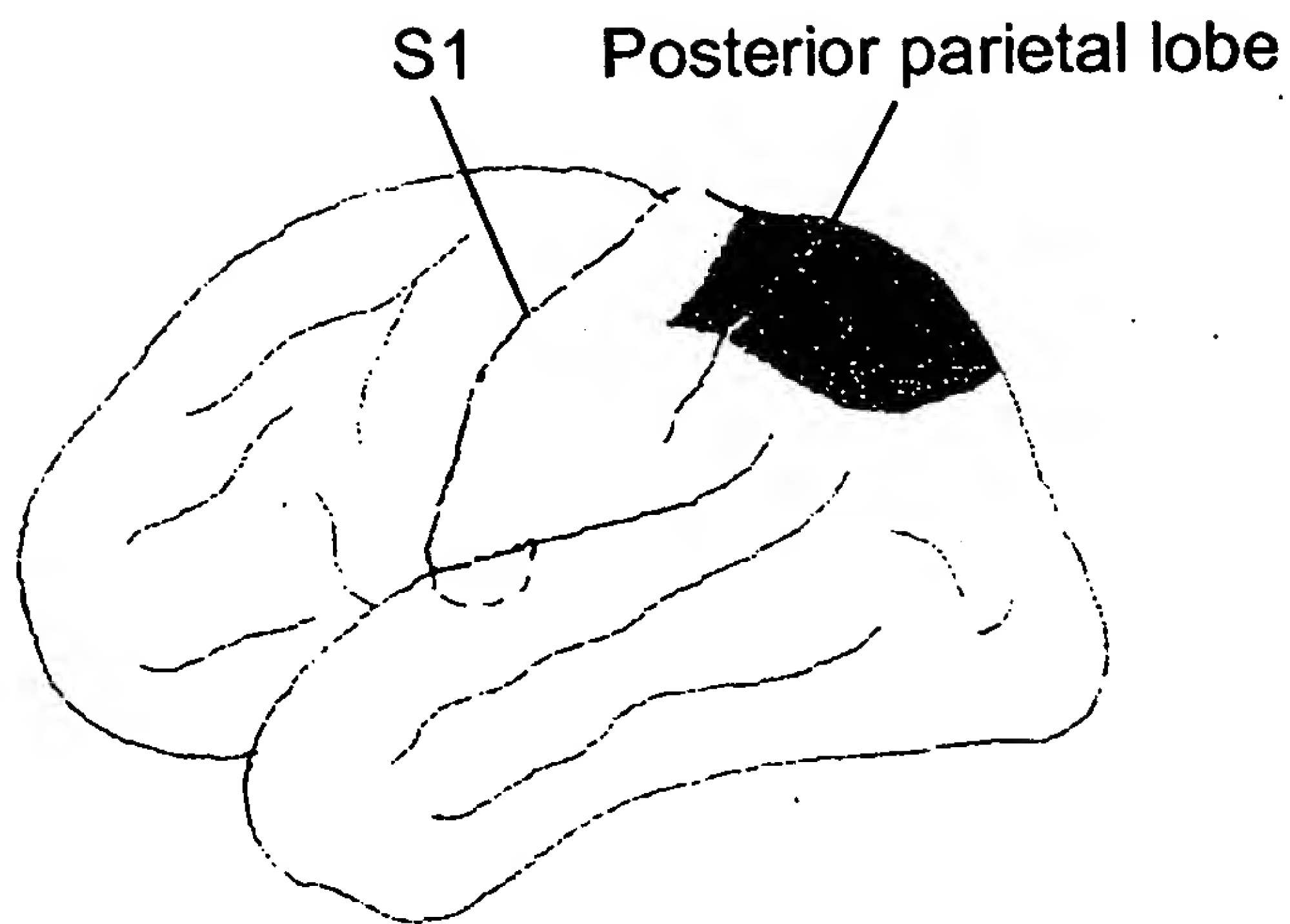

Origin of tract

Fig. 3a



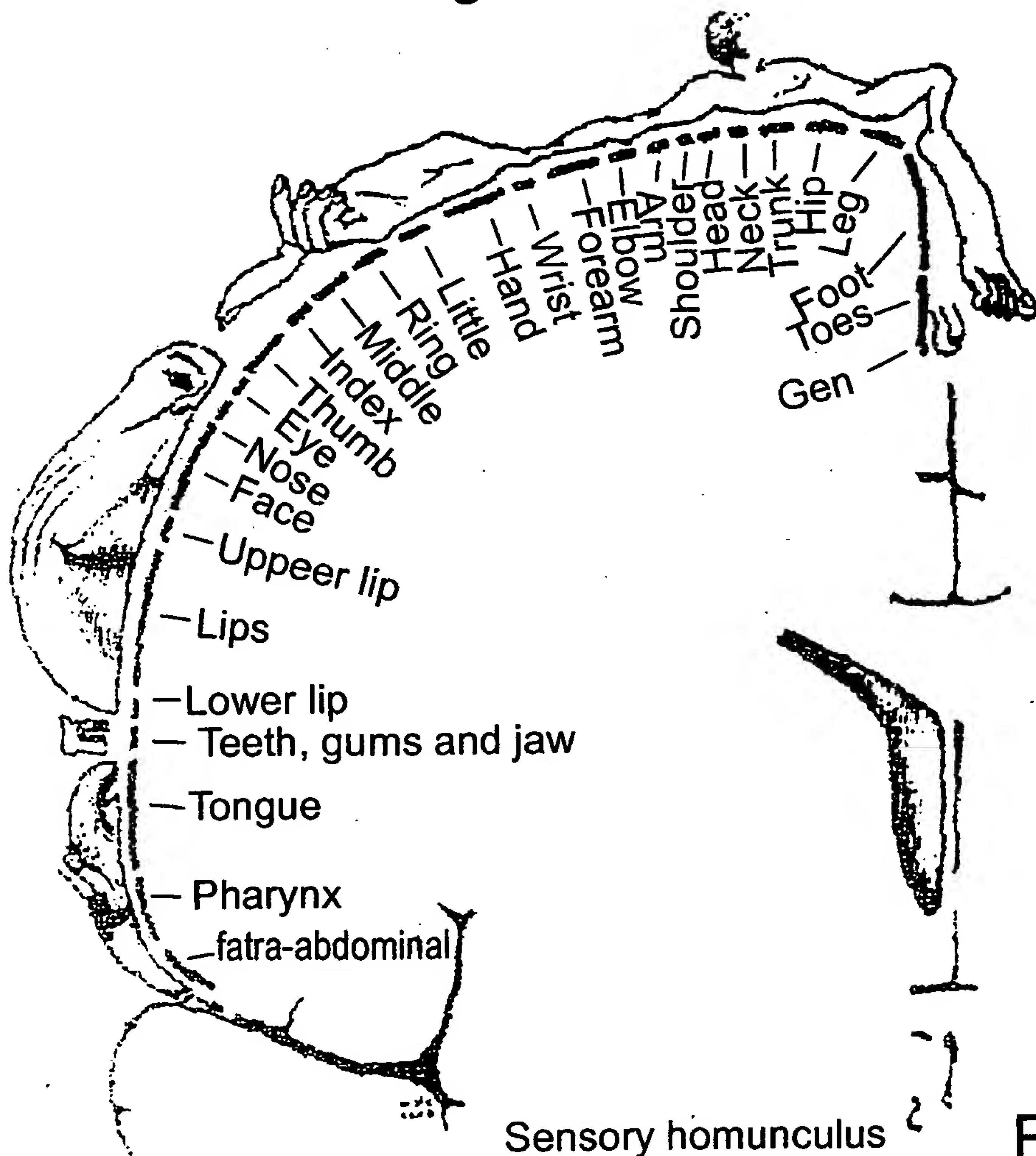

Sensory homunculus

Fig. 3b



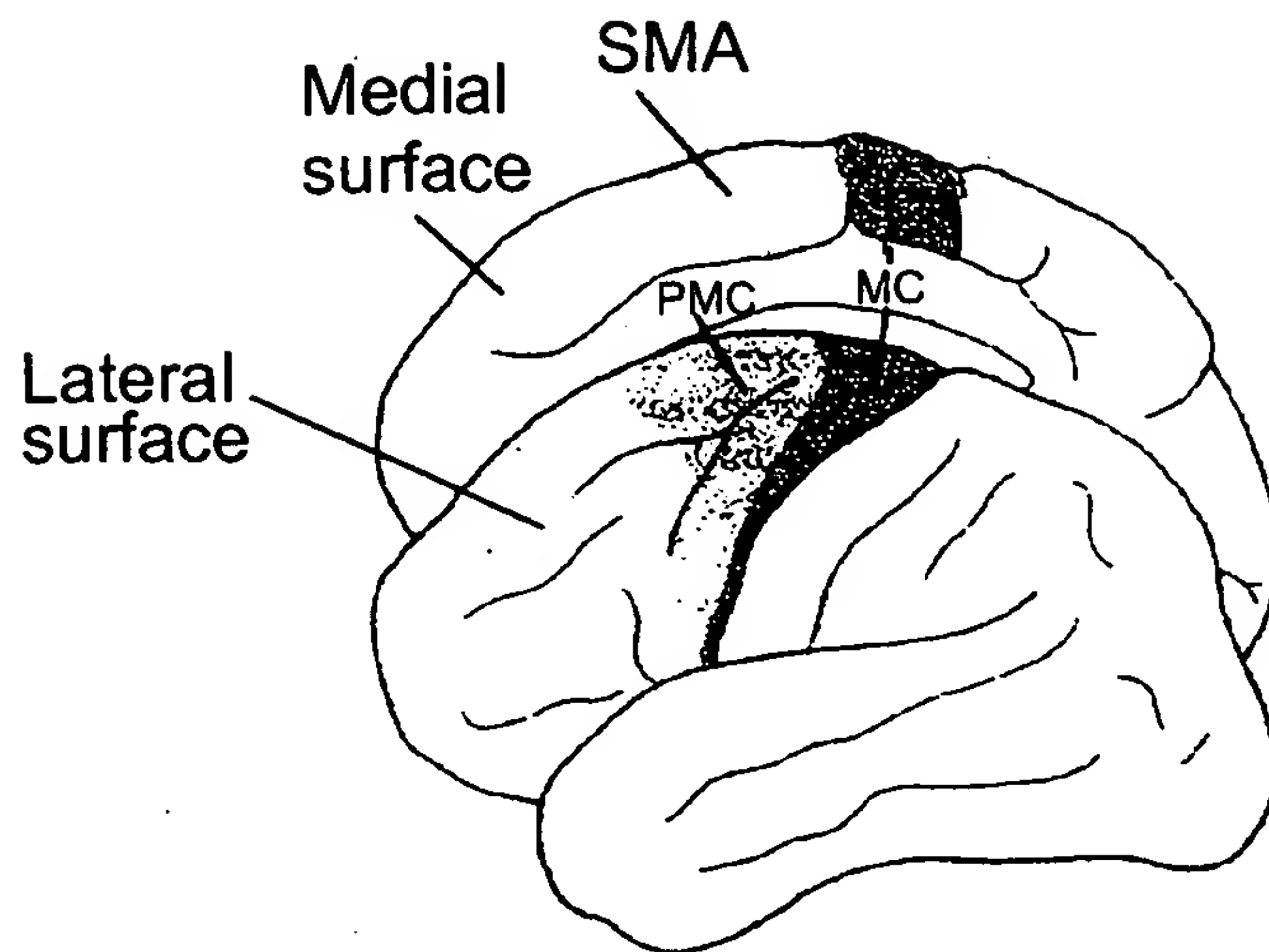

Origin of corticospinal tract

Fig. 4a



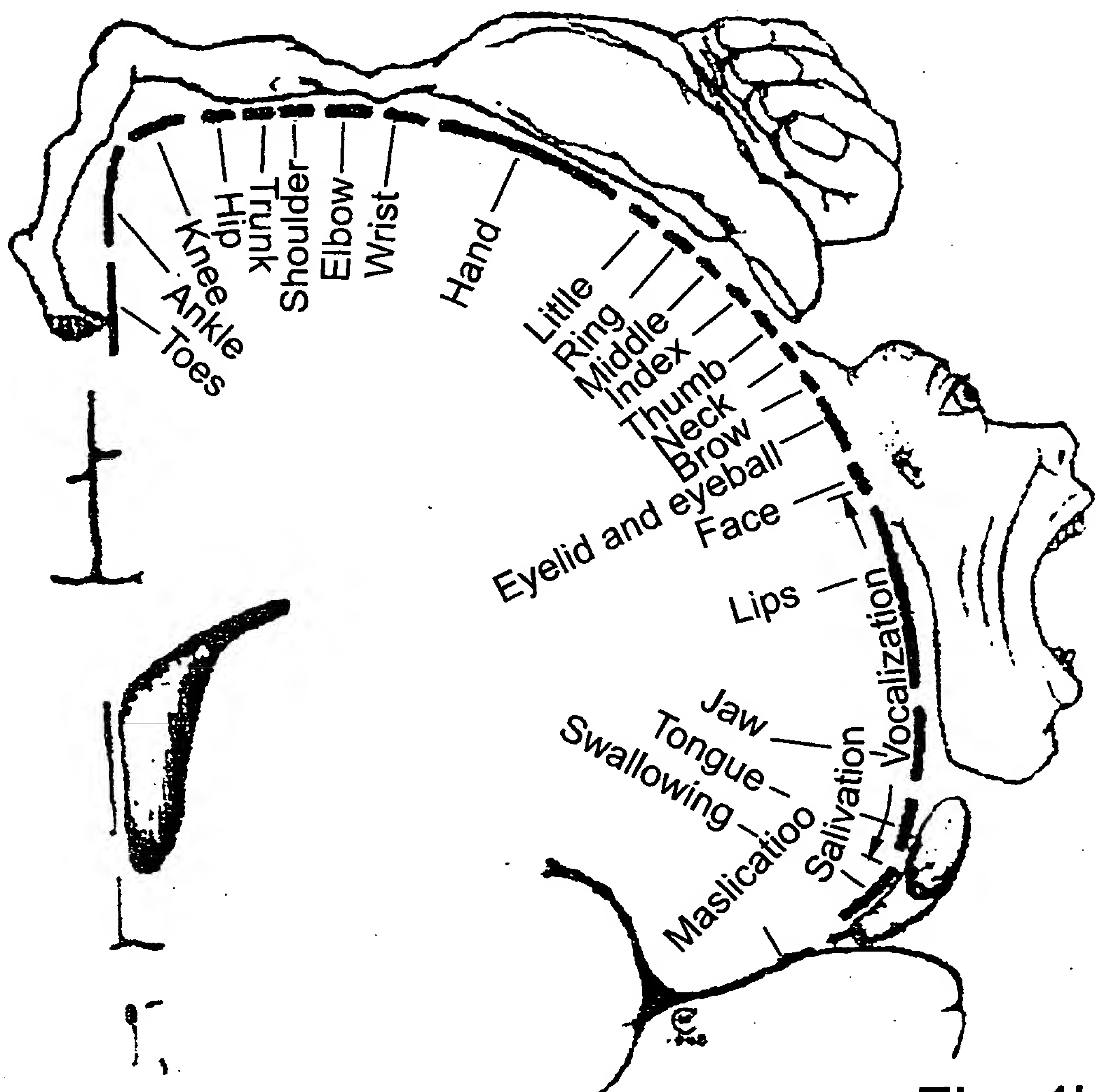

Motor homunculus

Fig. 4b

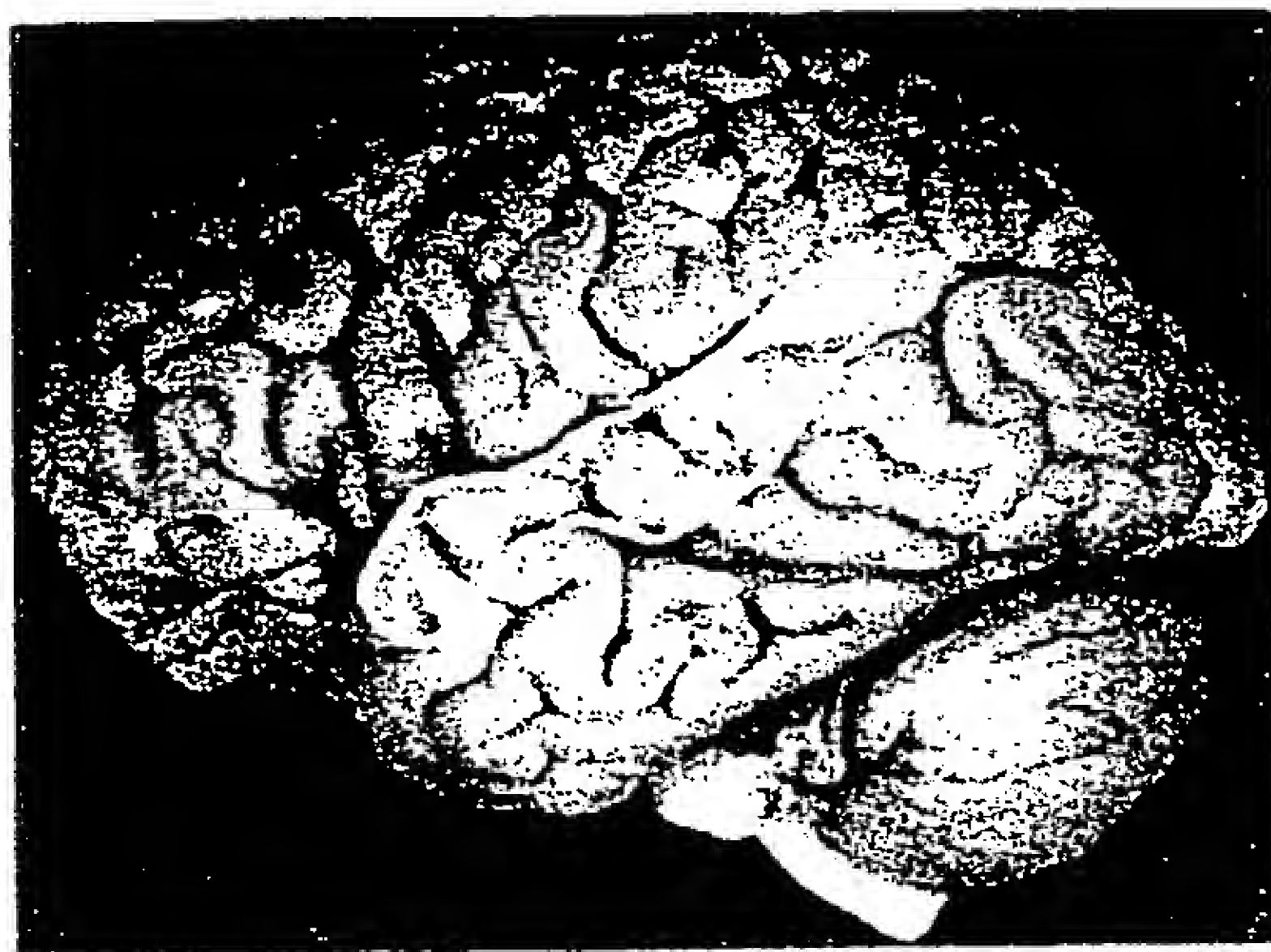

Fig. 5

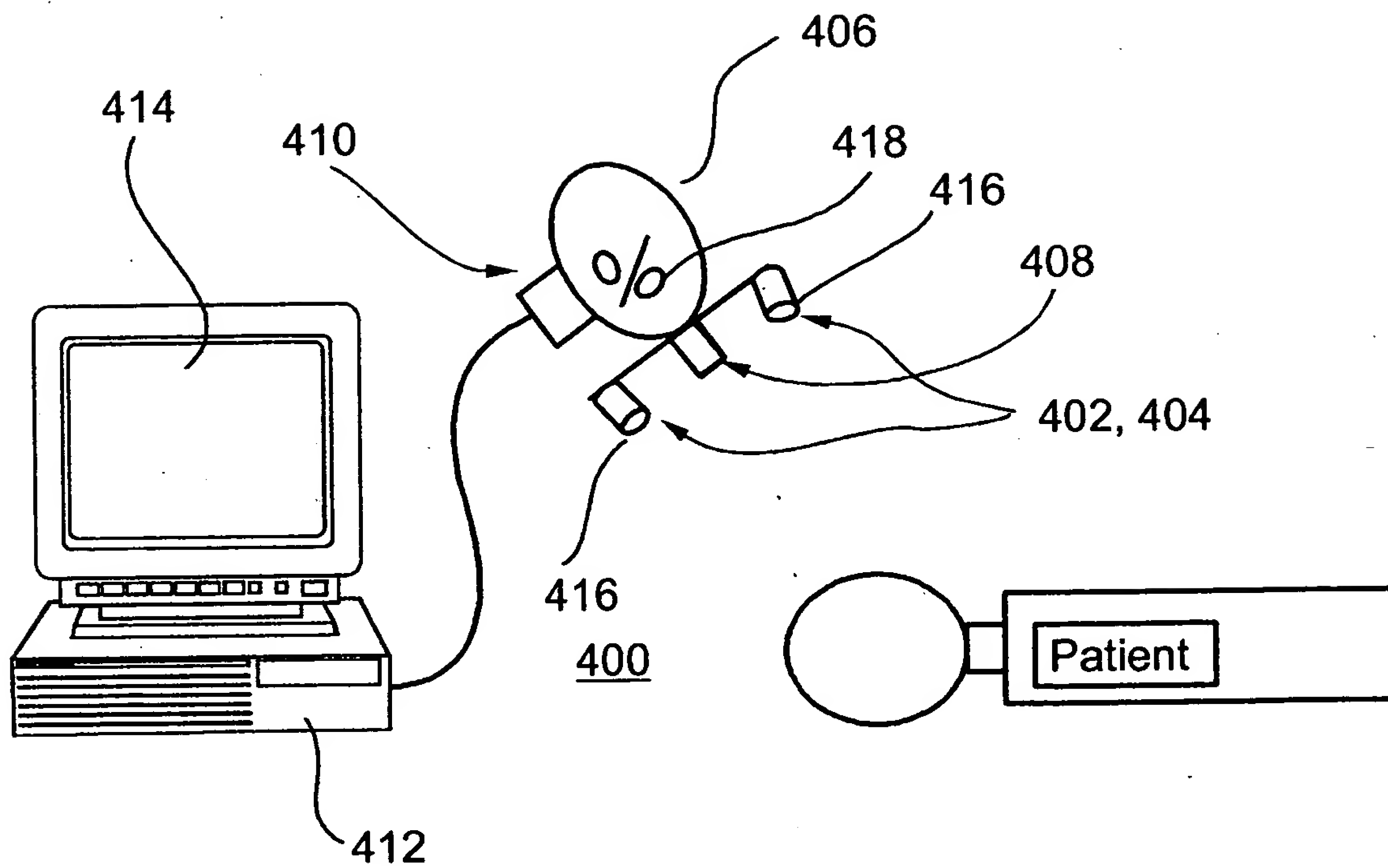

Fig. 6



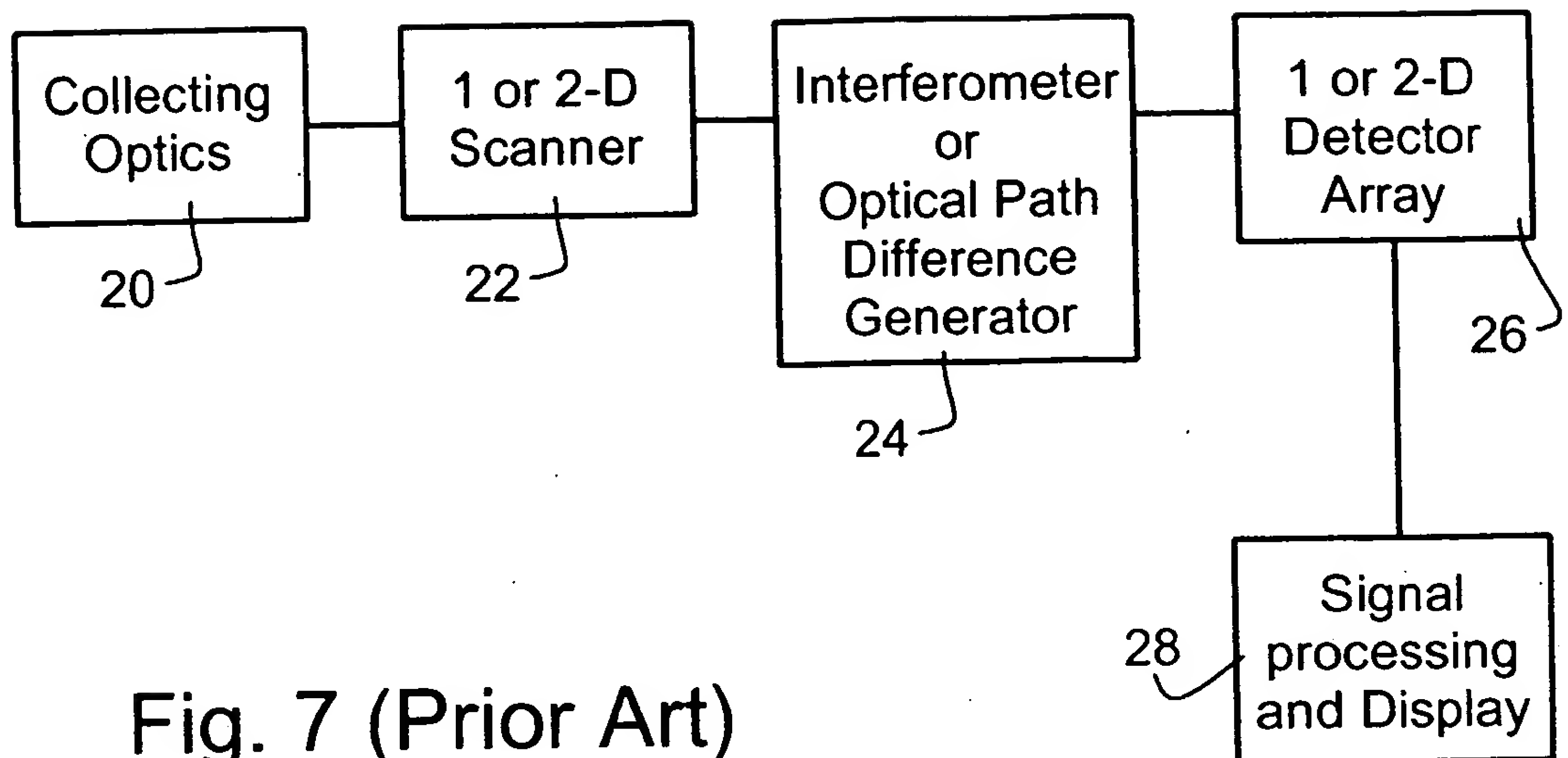

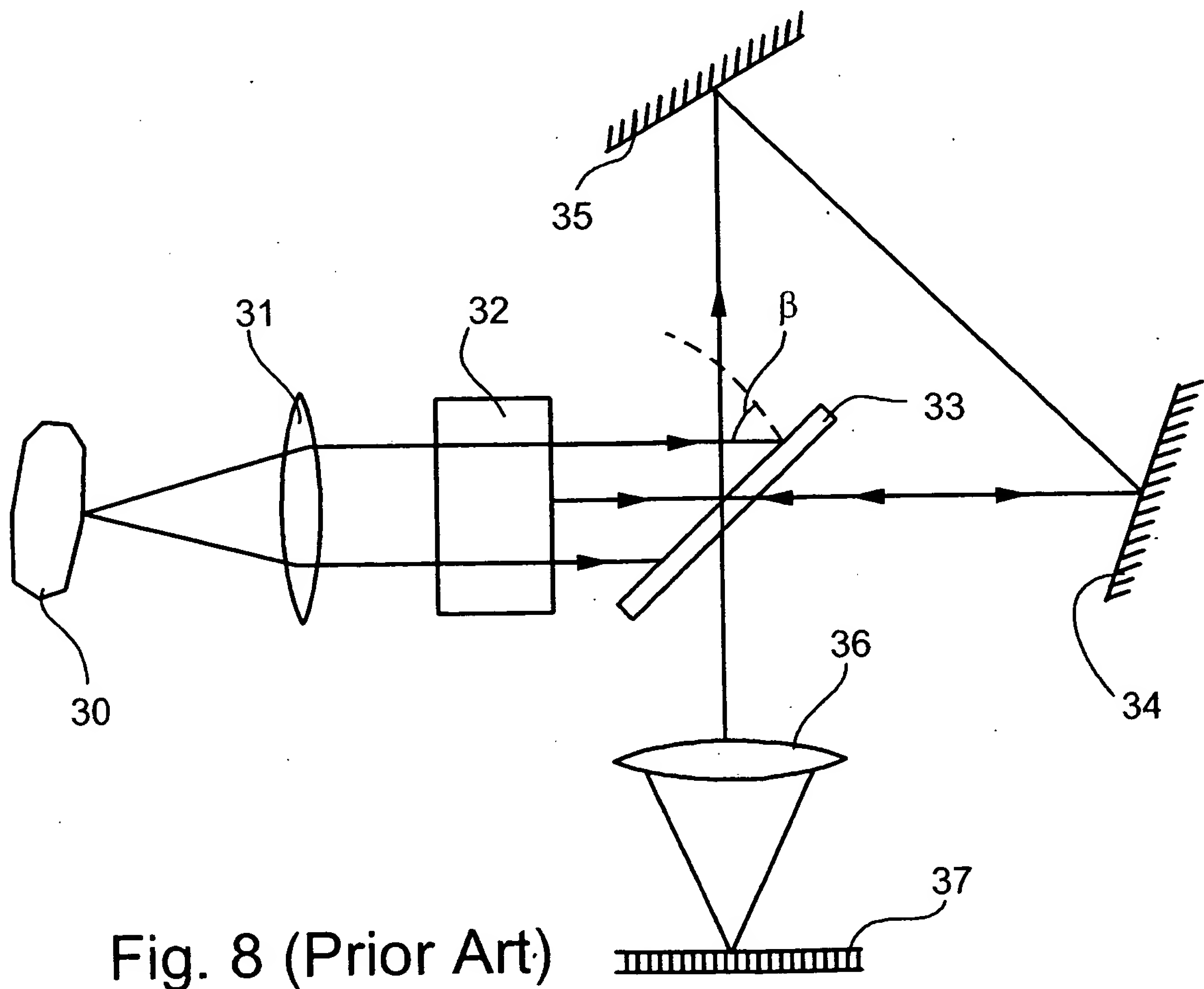

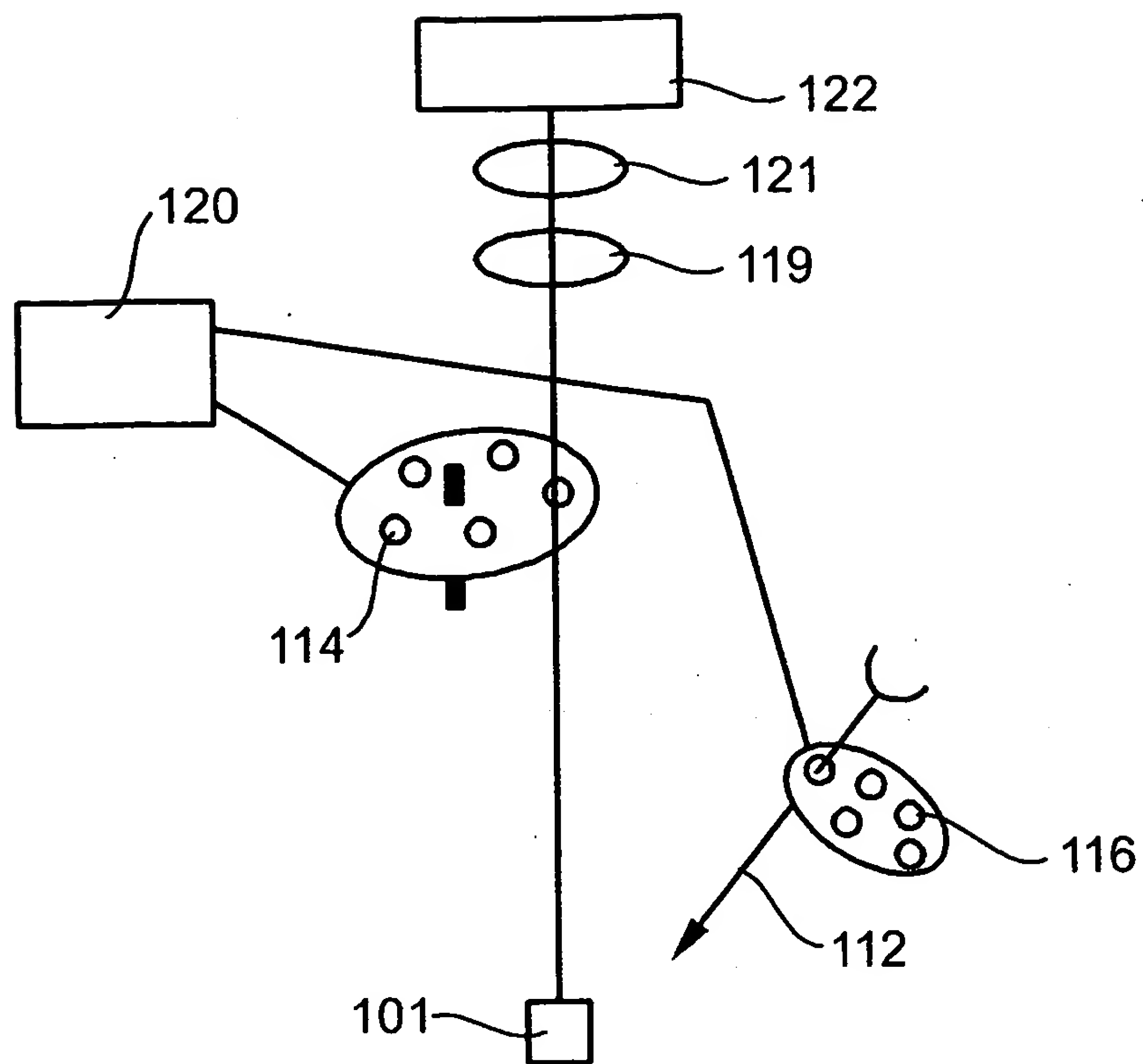

Fig. 9



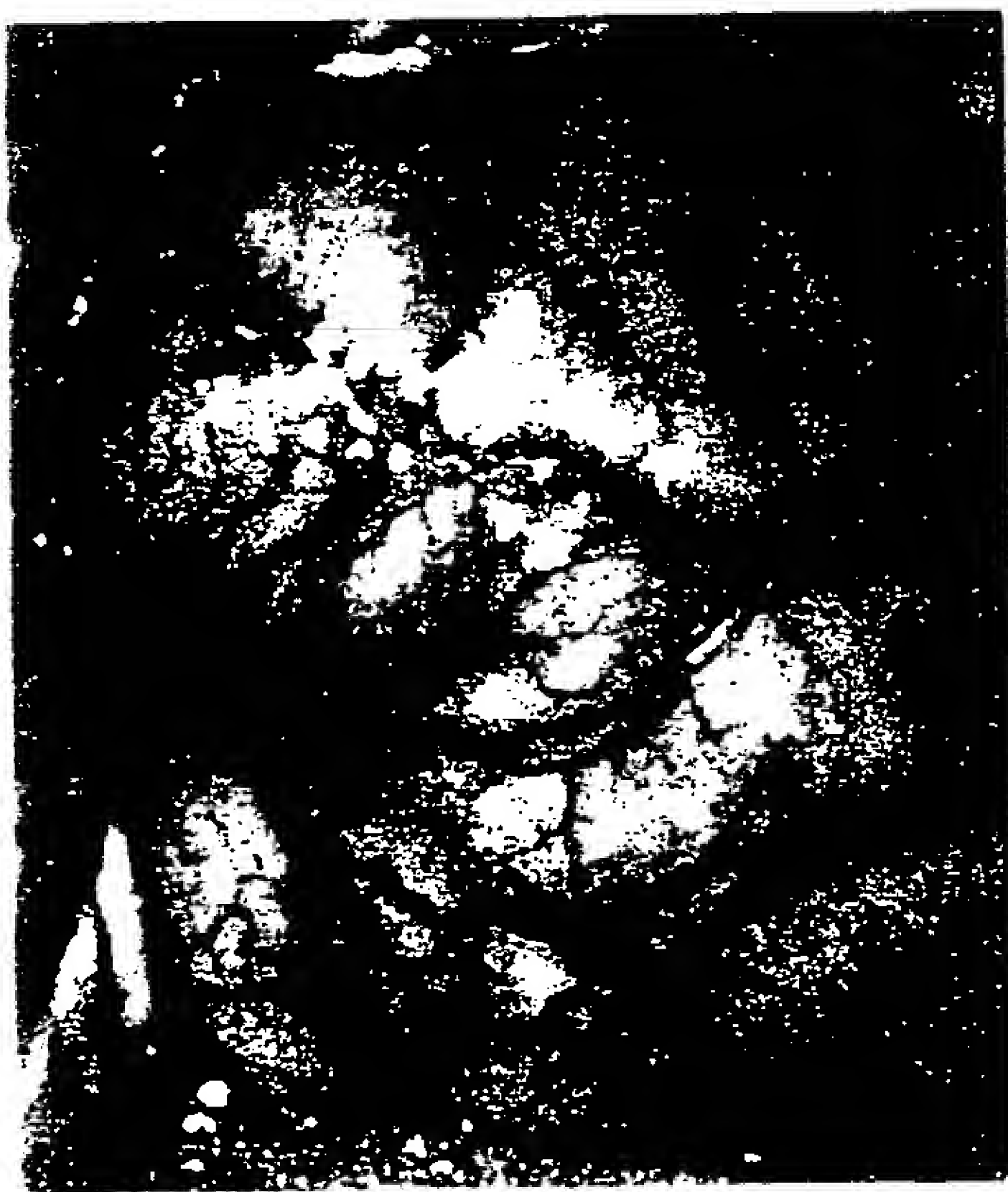

Fig. 10

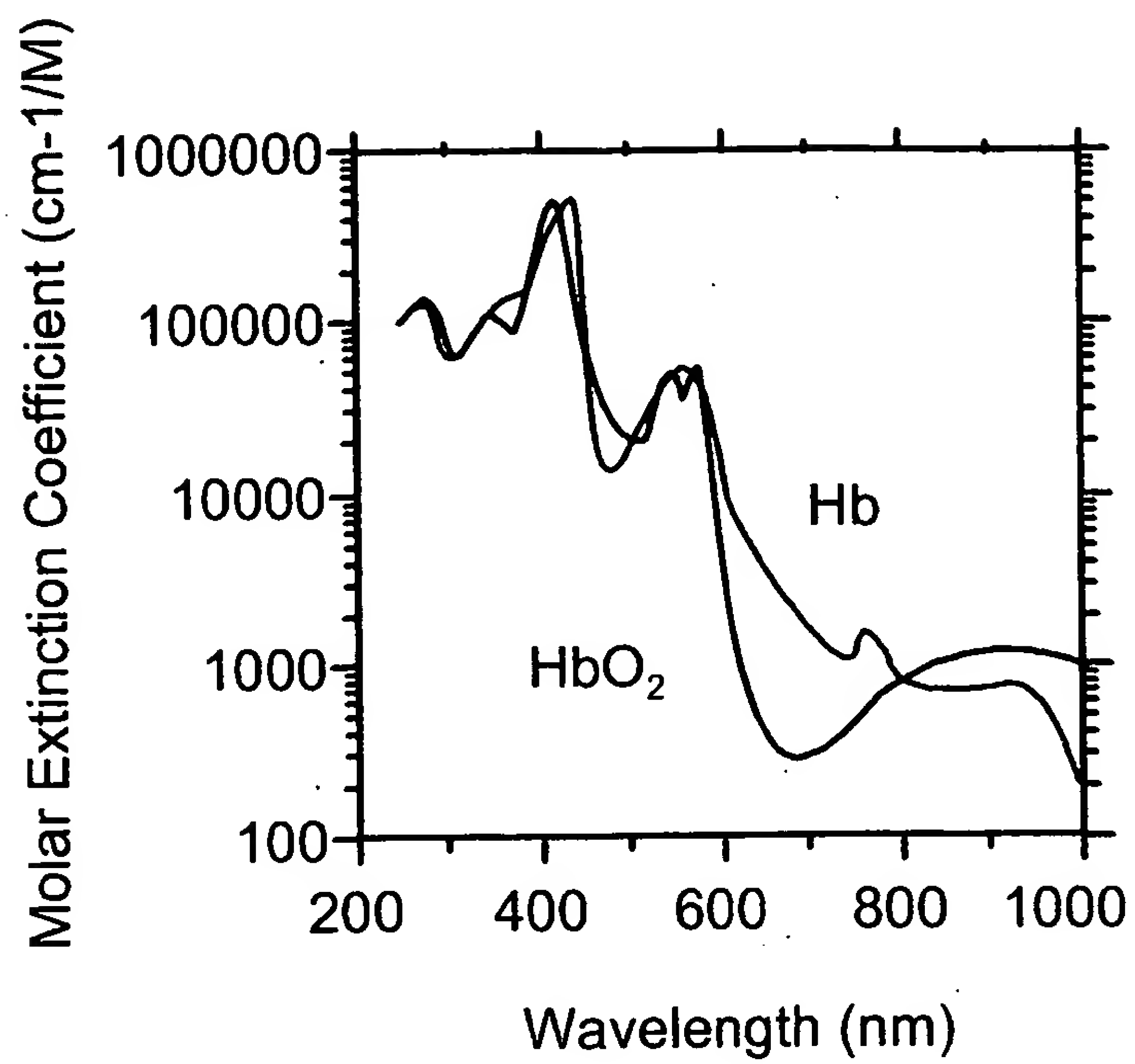

Fig. 11

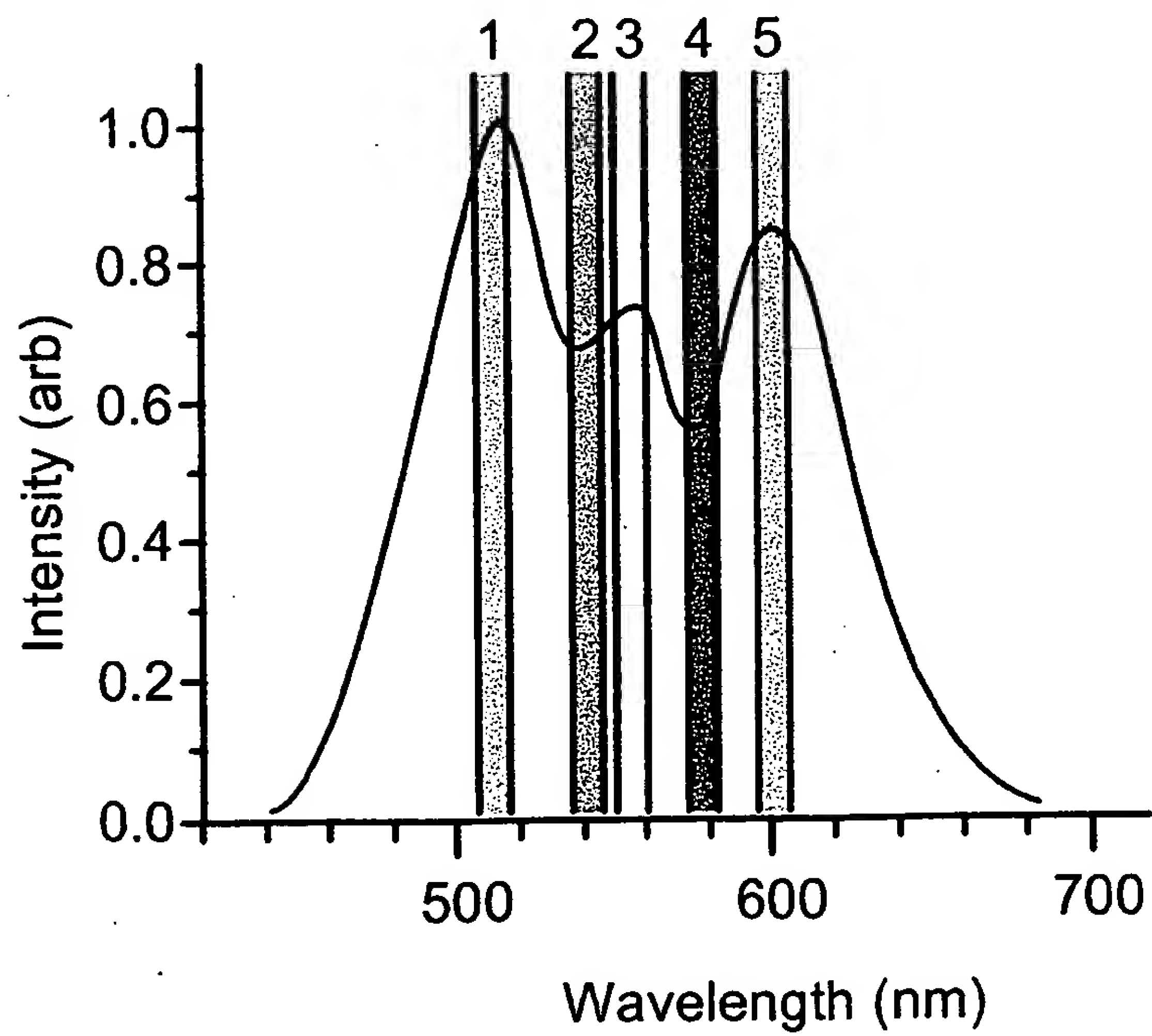

Fig. 12



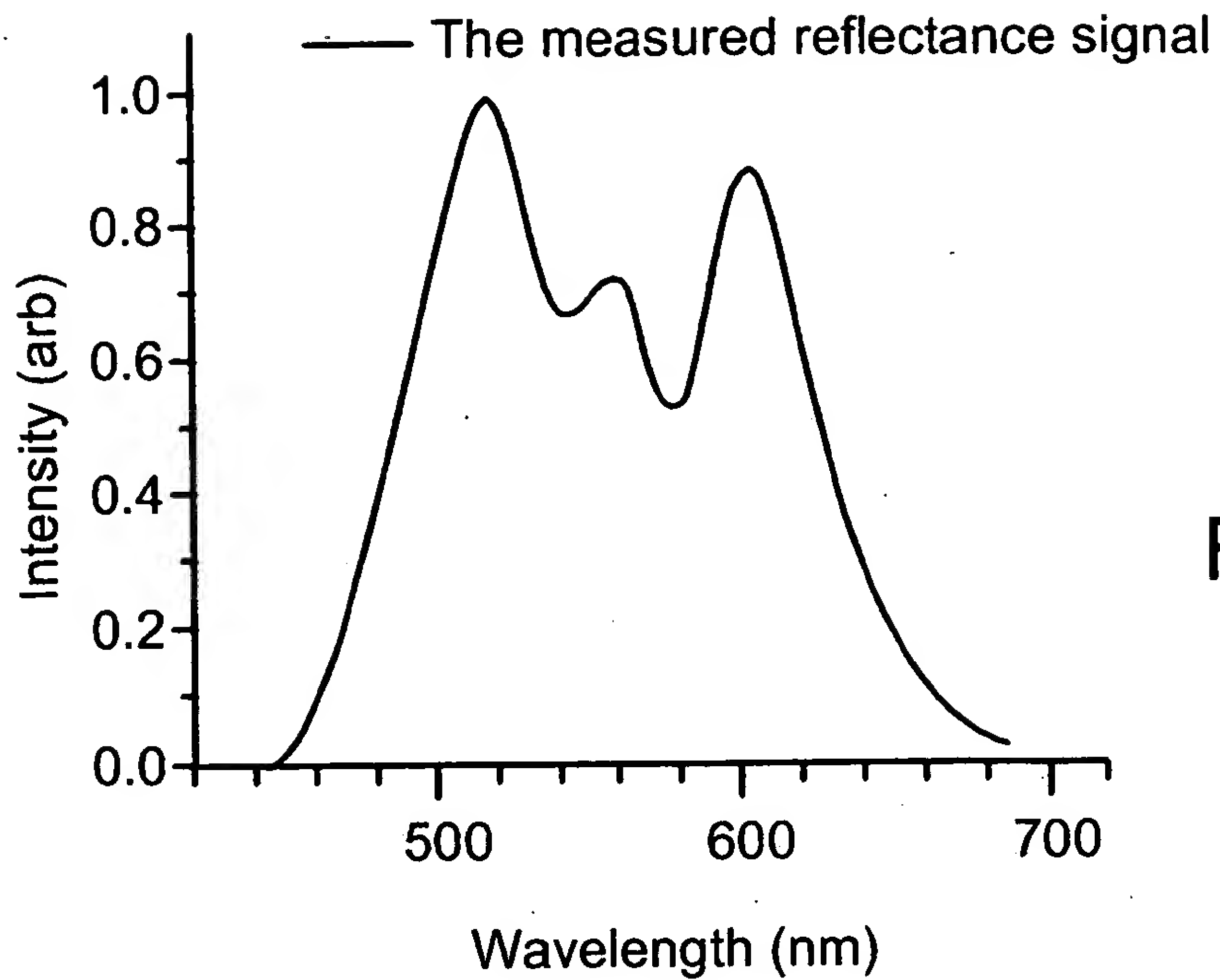

Fig. 13a

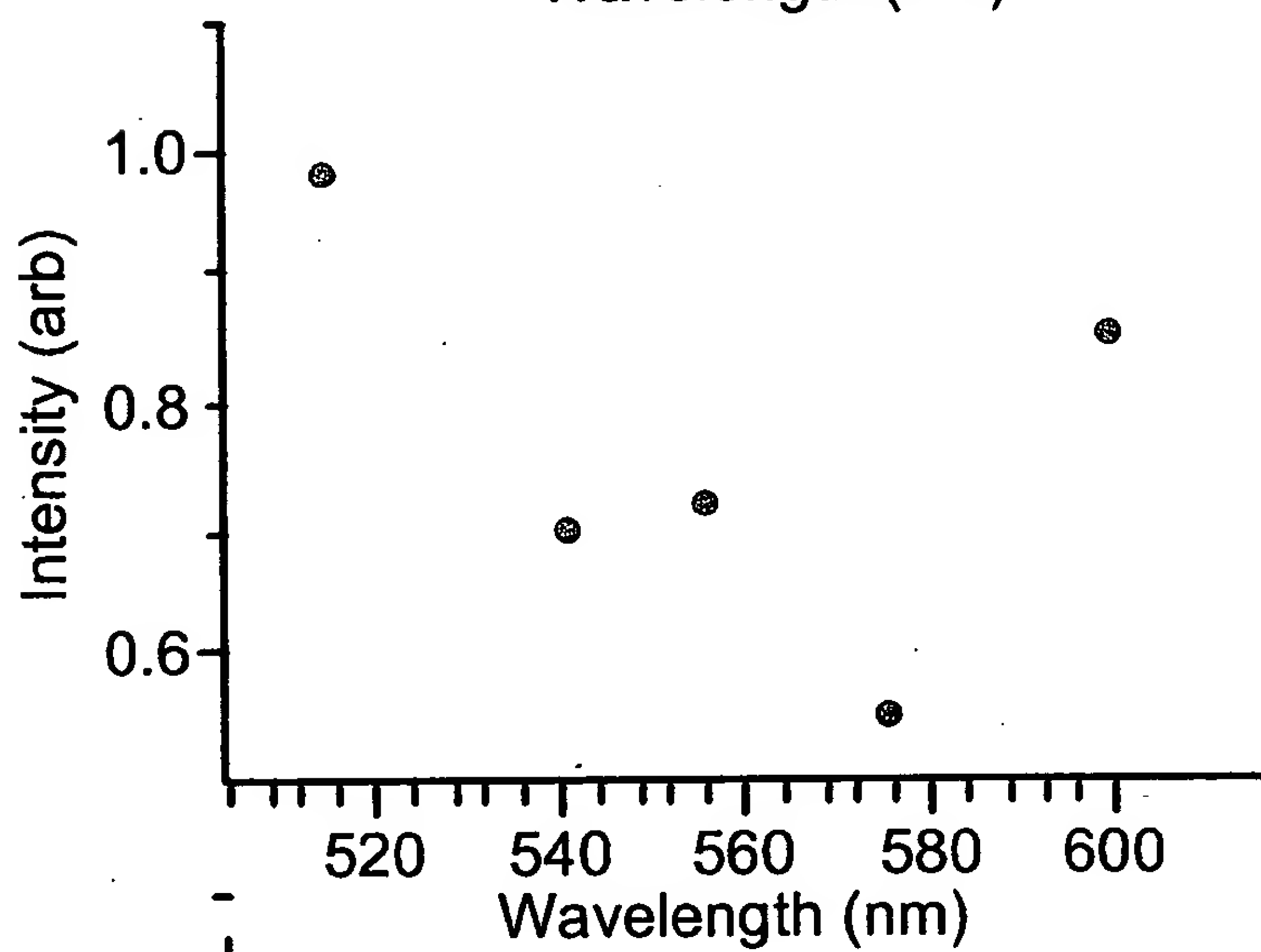

Fig. 13b

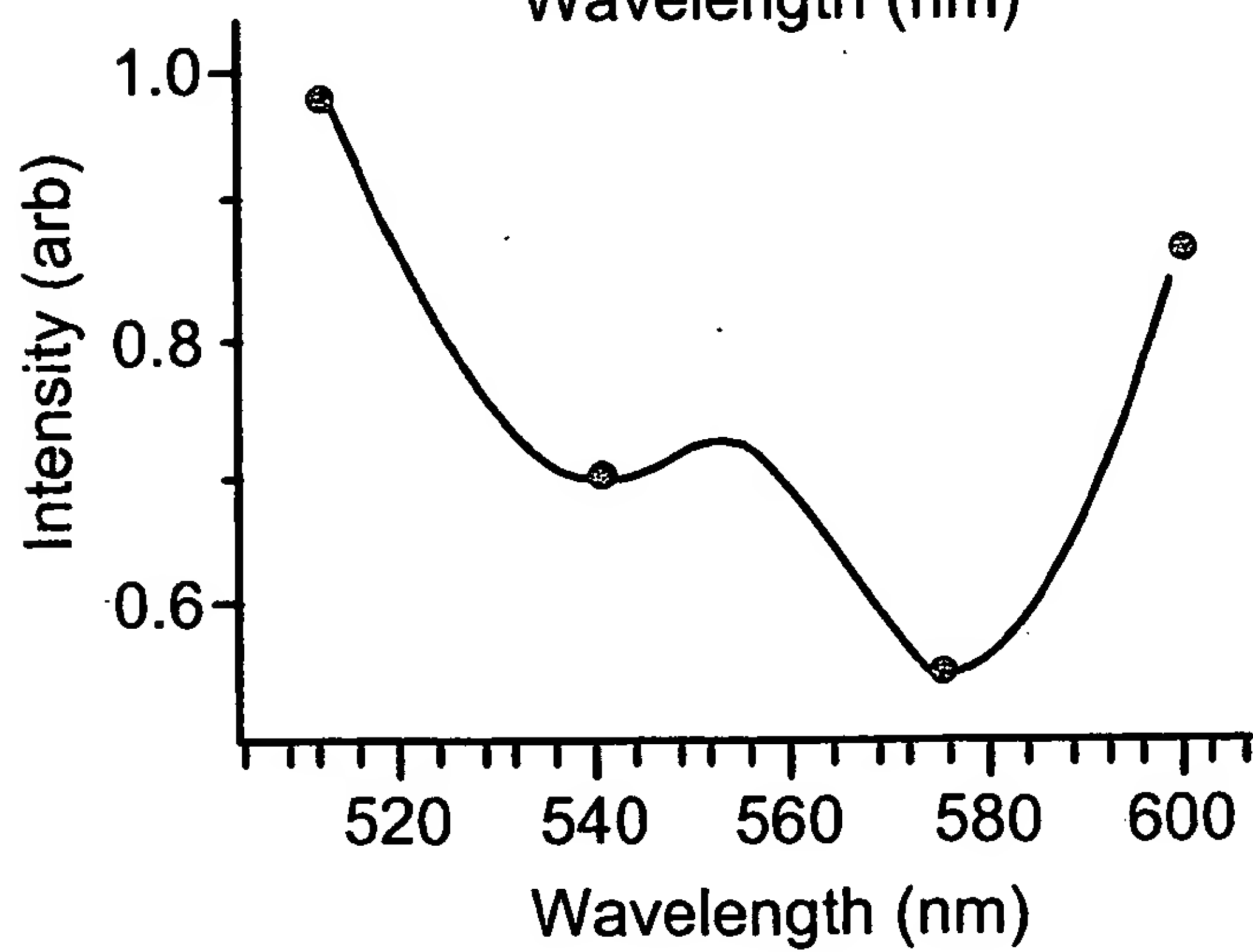

Fig. 13c



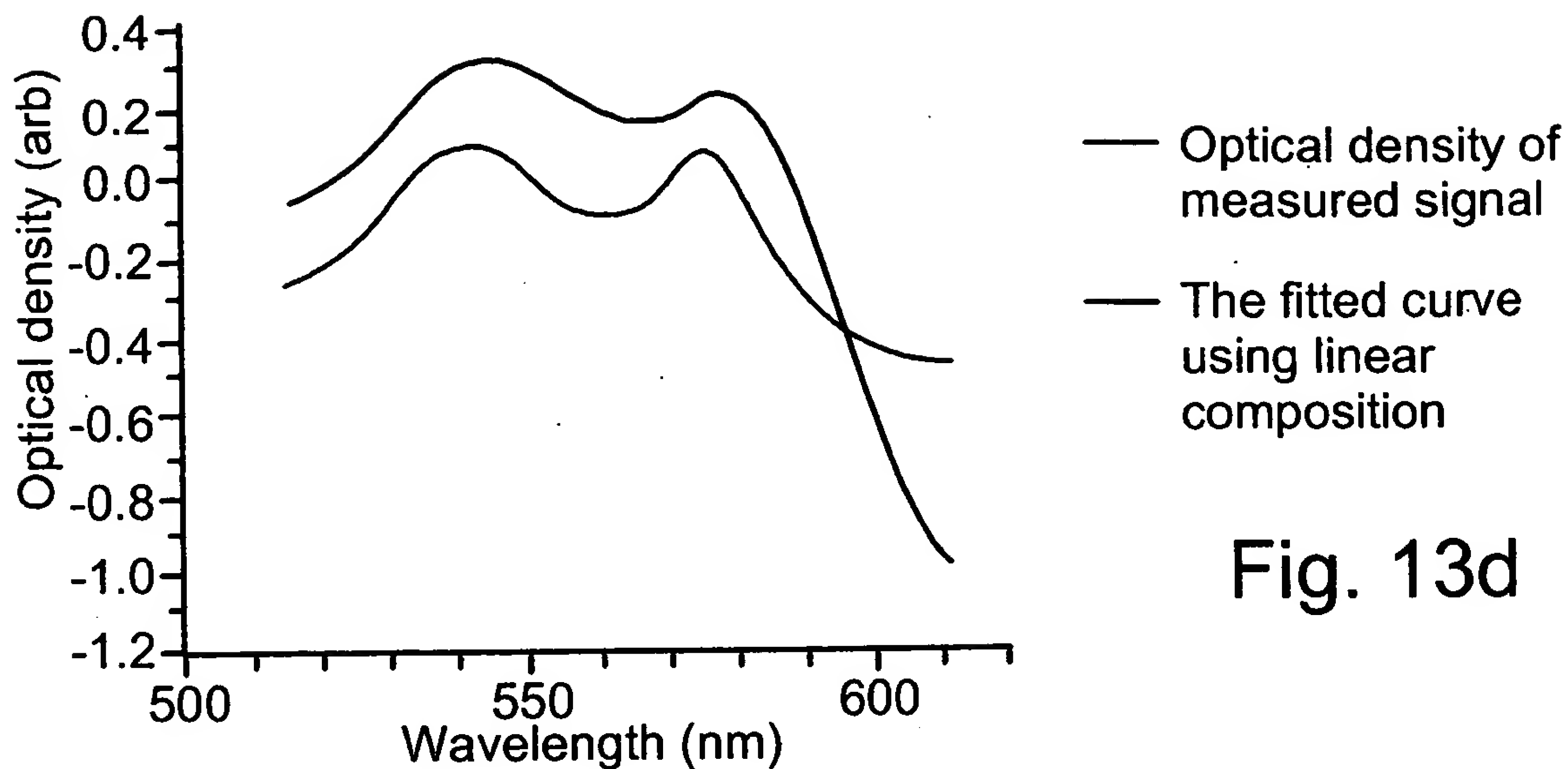

Fig. 13d

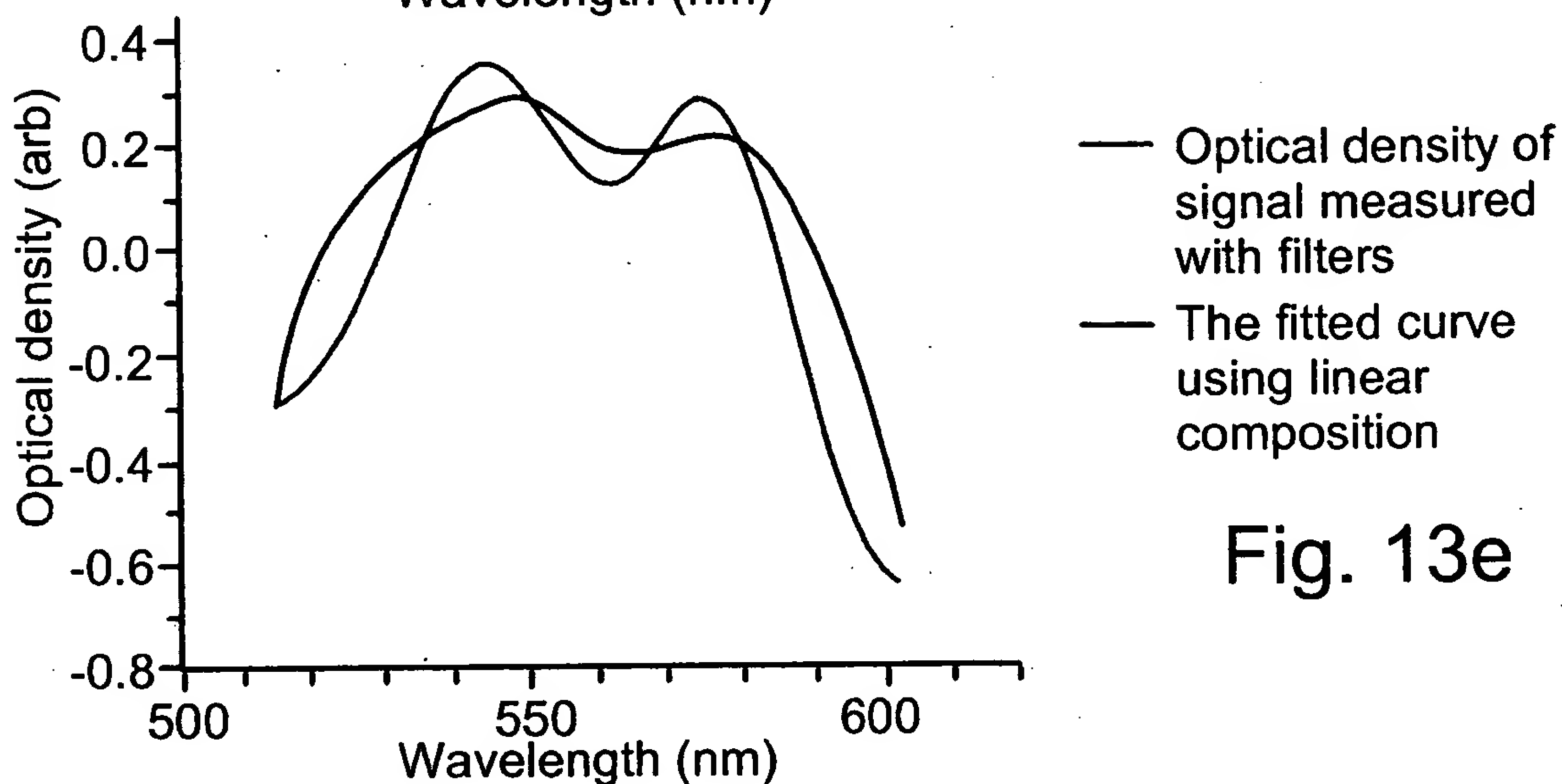

Fig. 13e

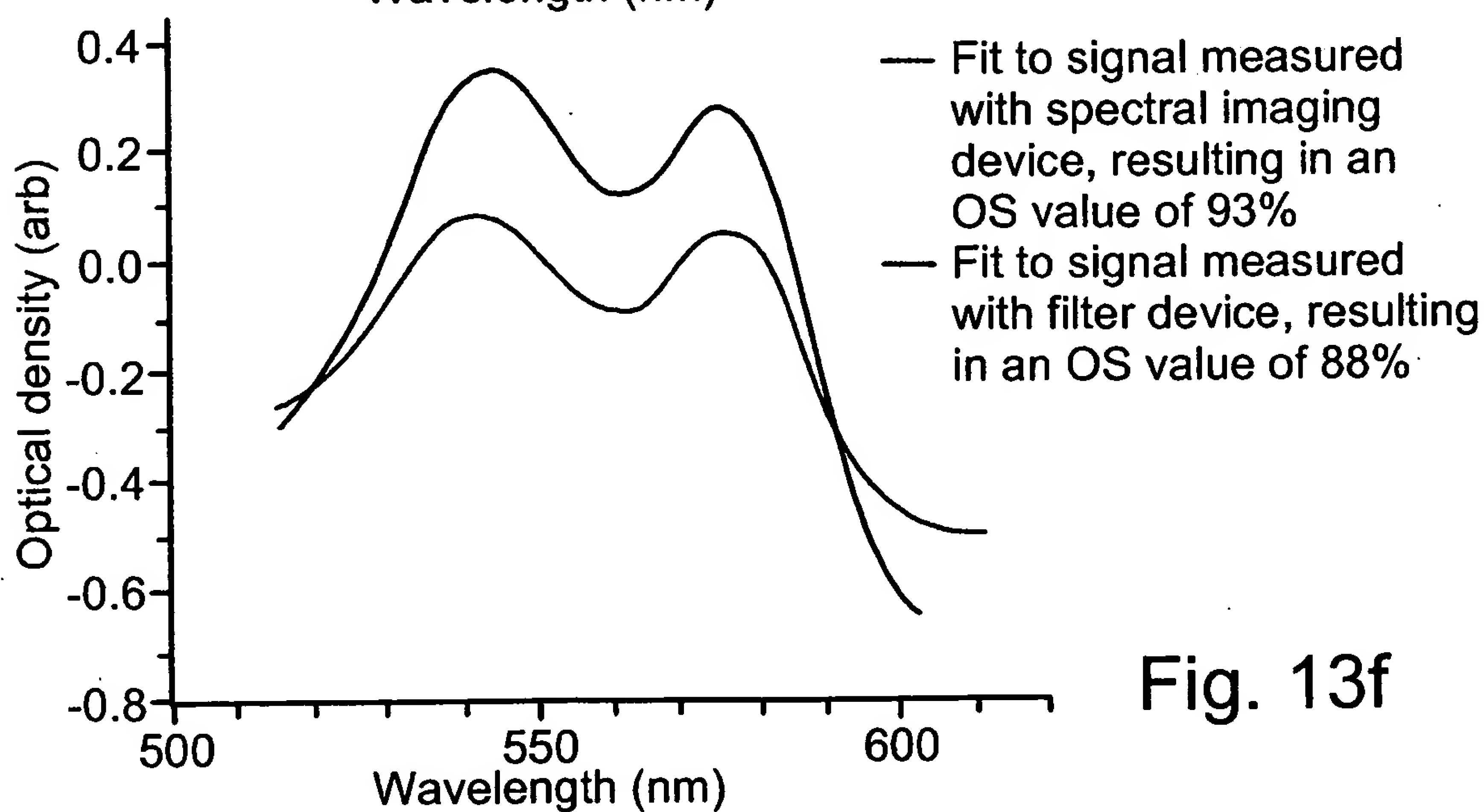

Fig. 13f

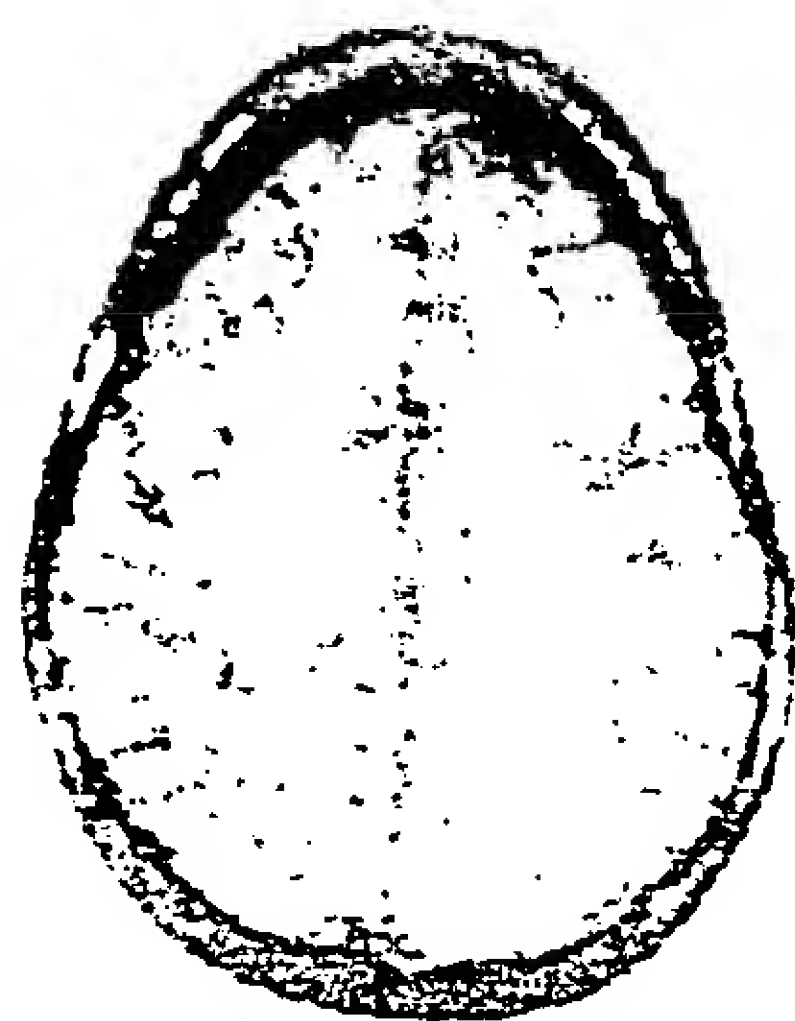

Fig. 14



Fig. 15



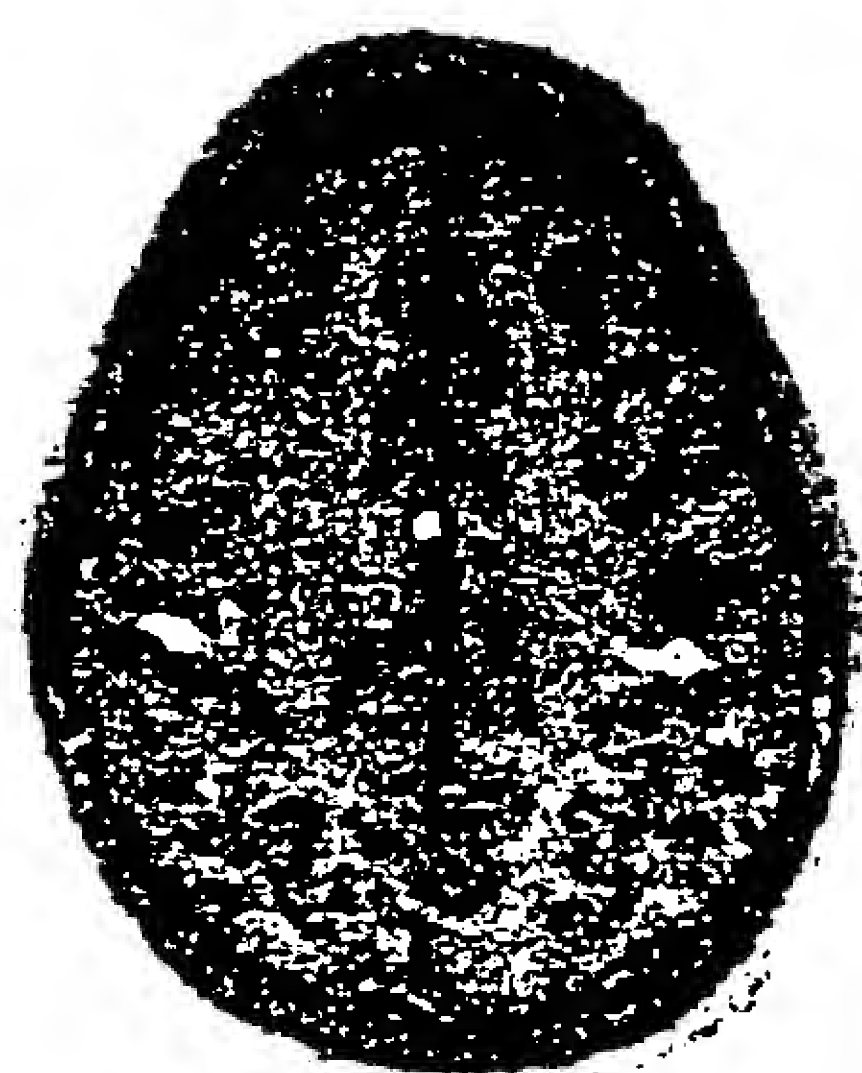

Fig. 16

[illegible]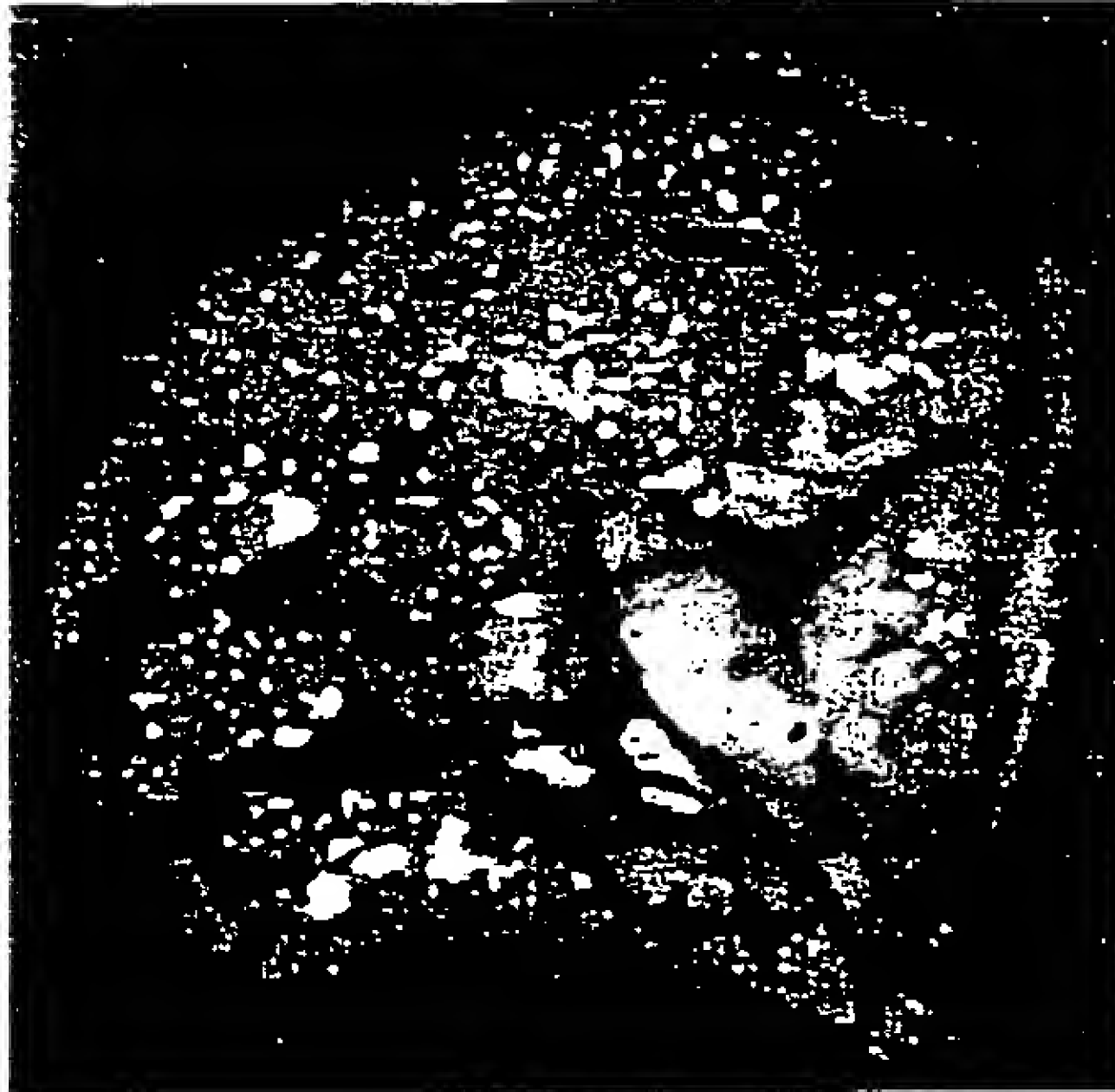 [illegible]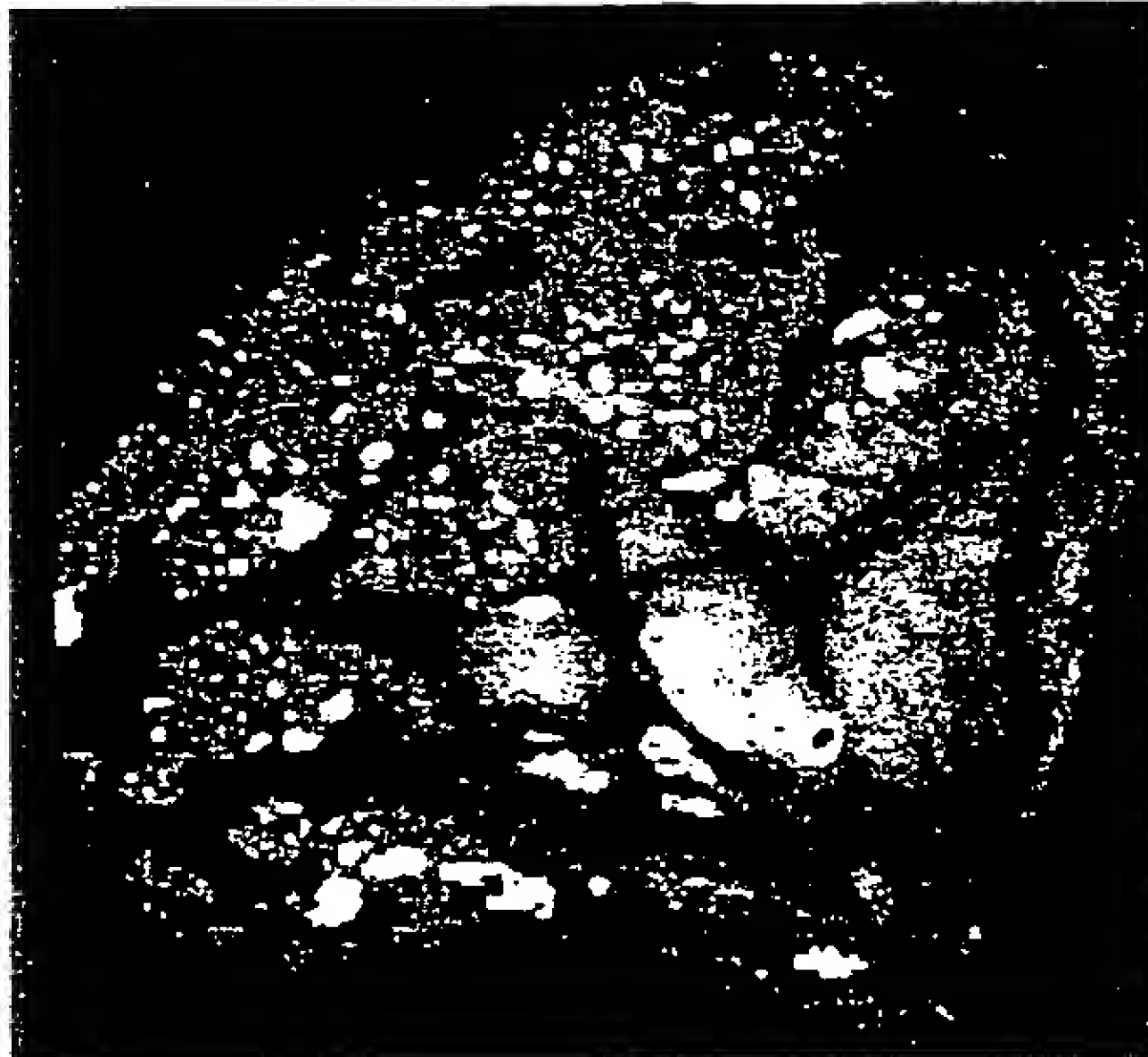 [illegible]

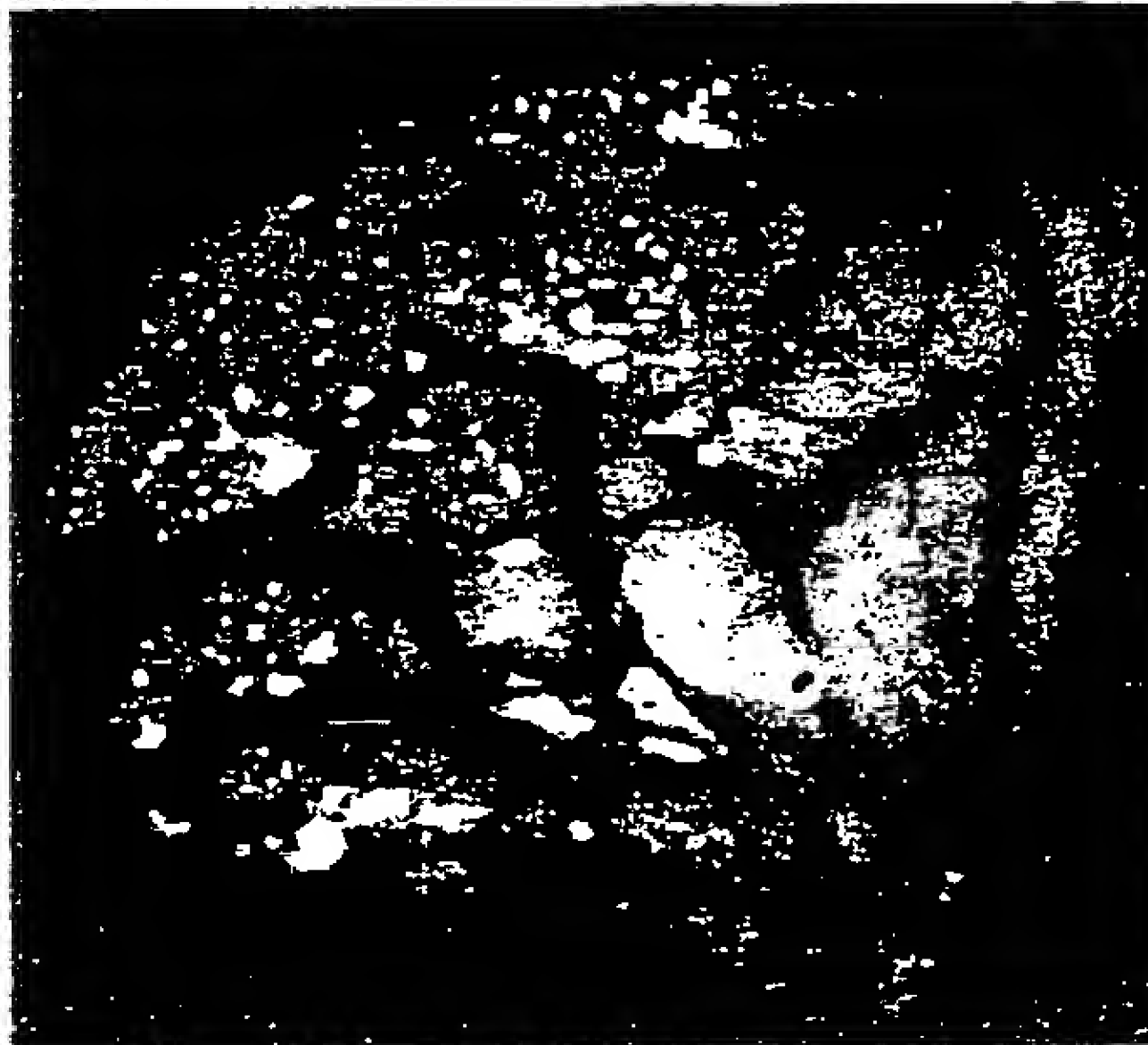

Fig. 20



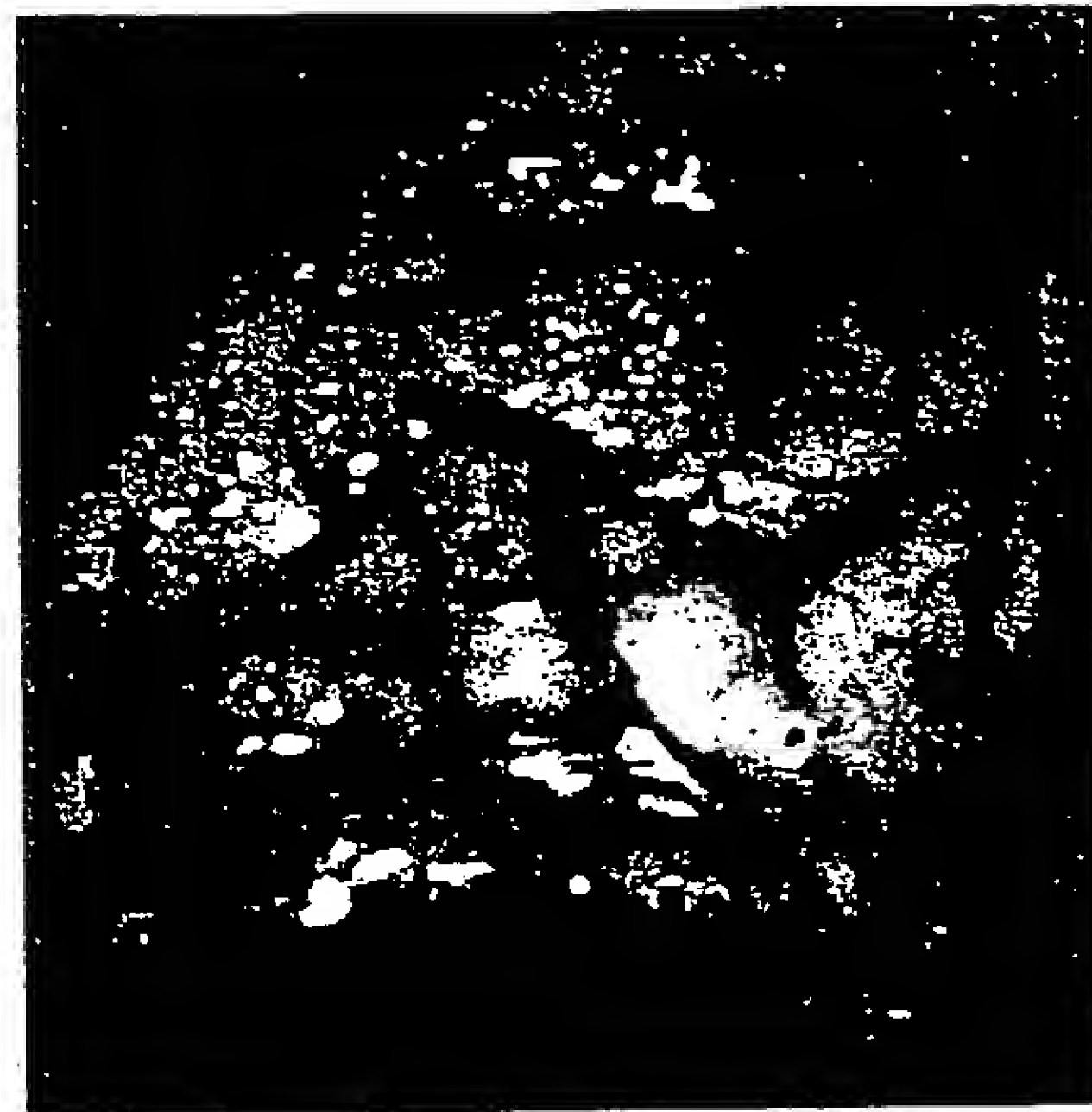

Fig. 21



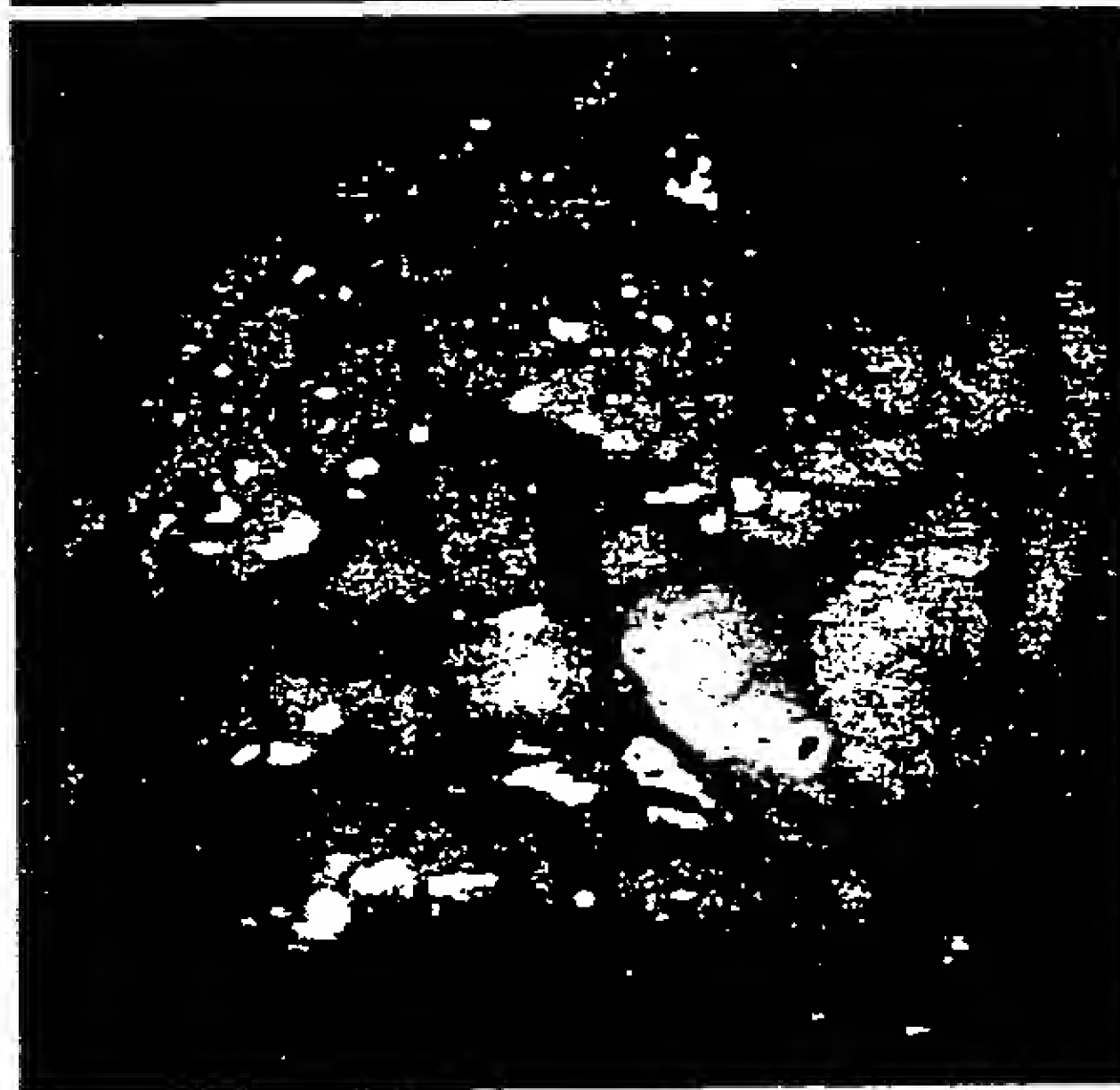

Fig. 22



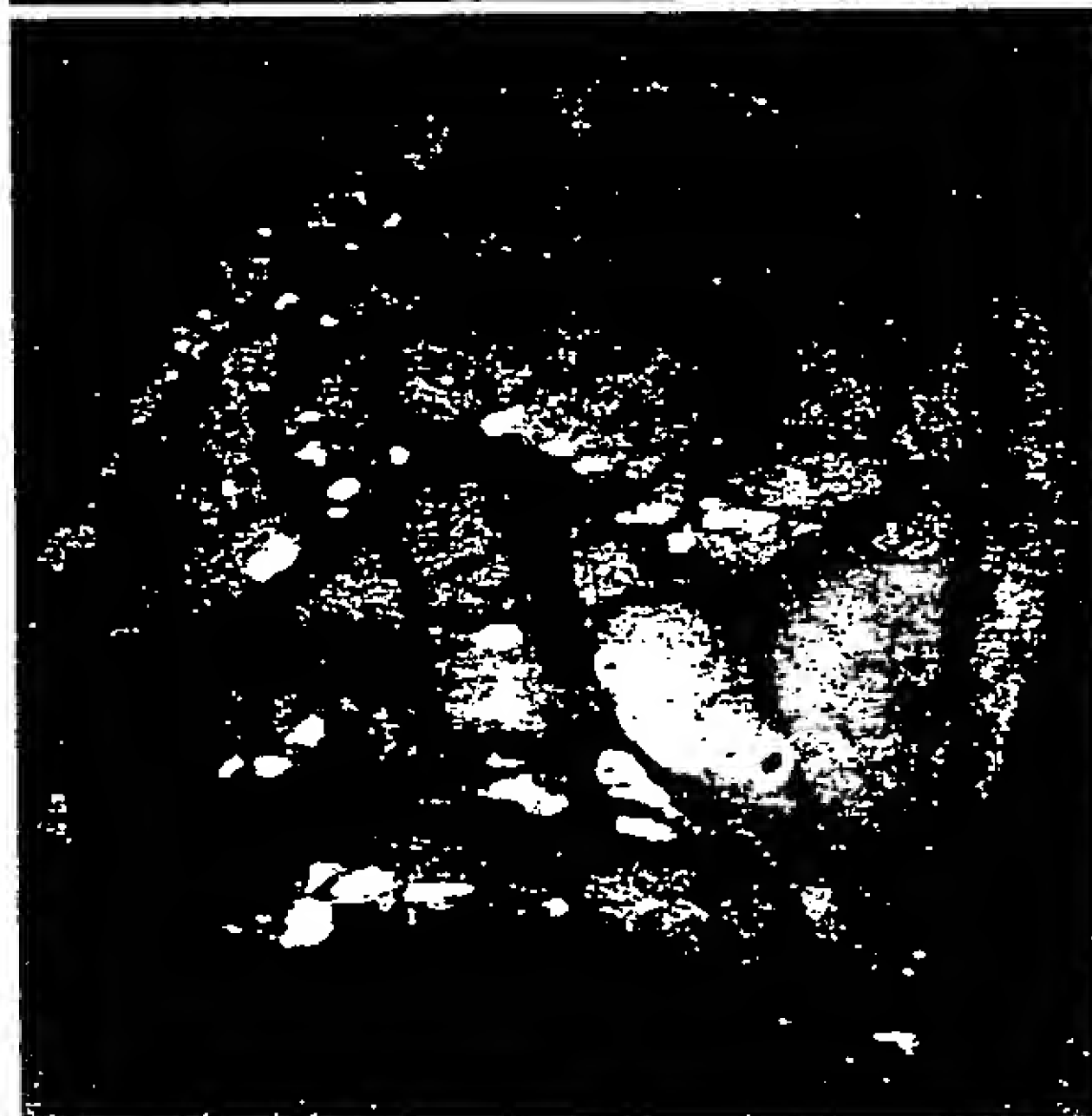

Fig. 23



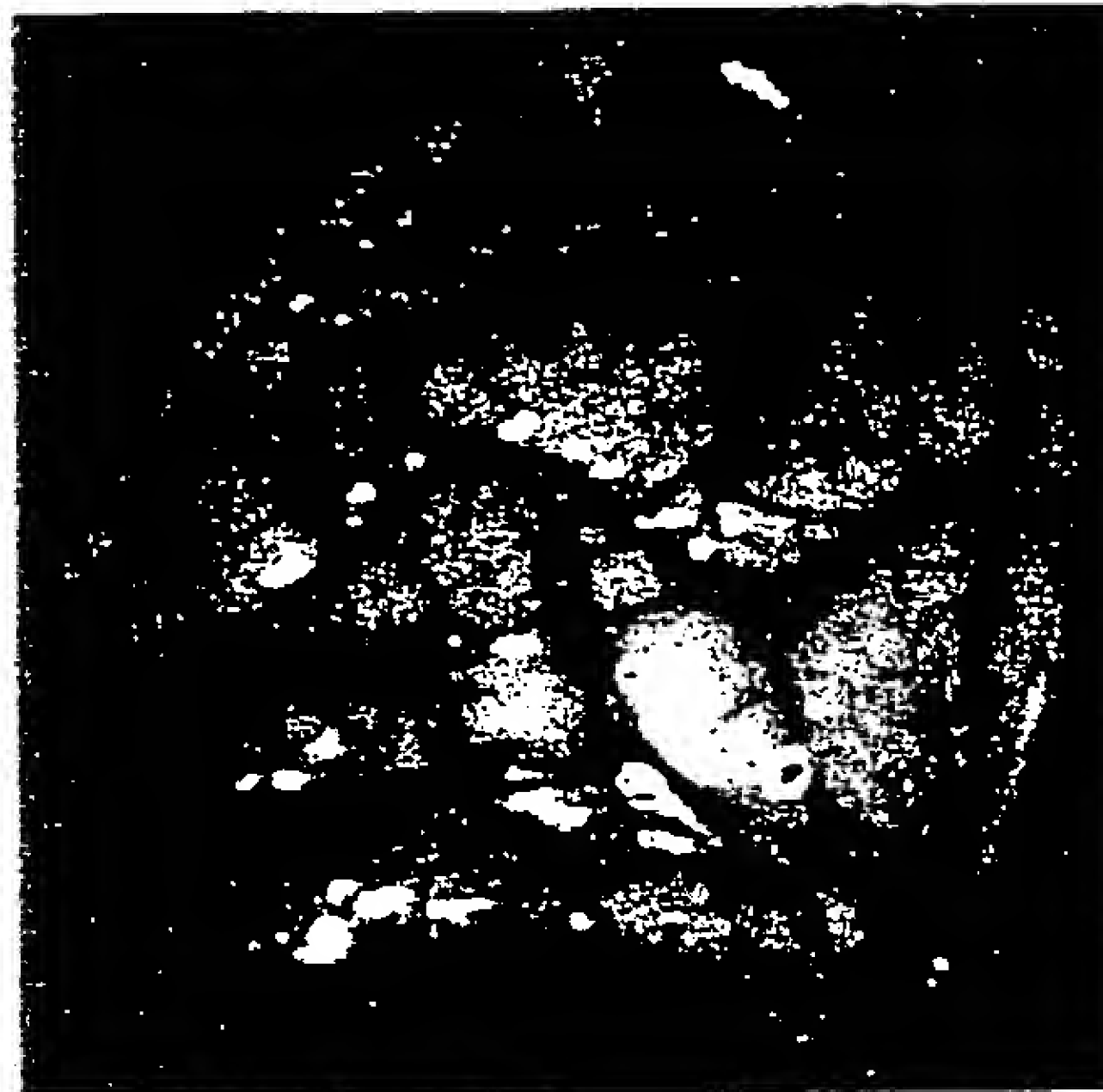

Fig. 24



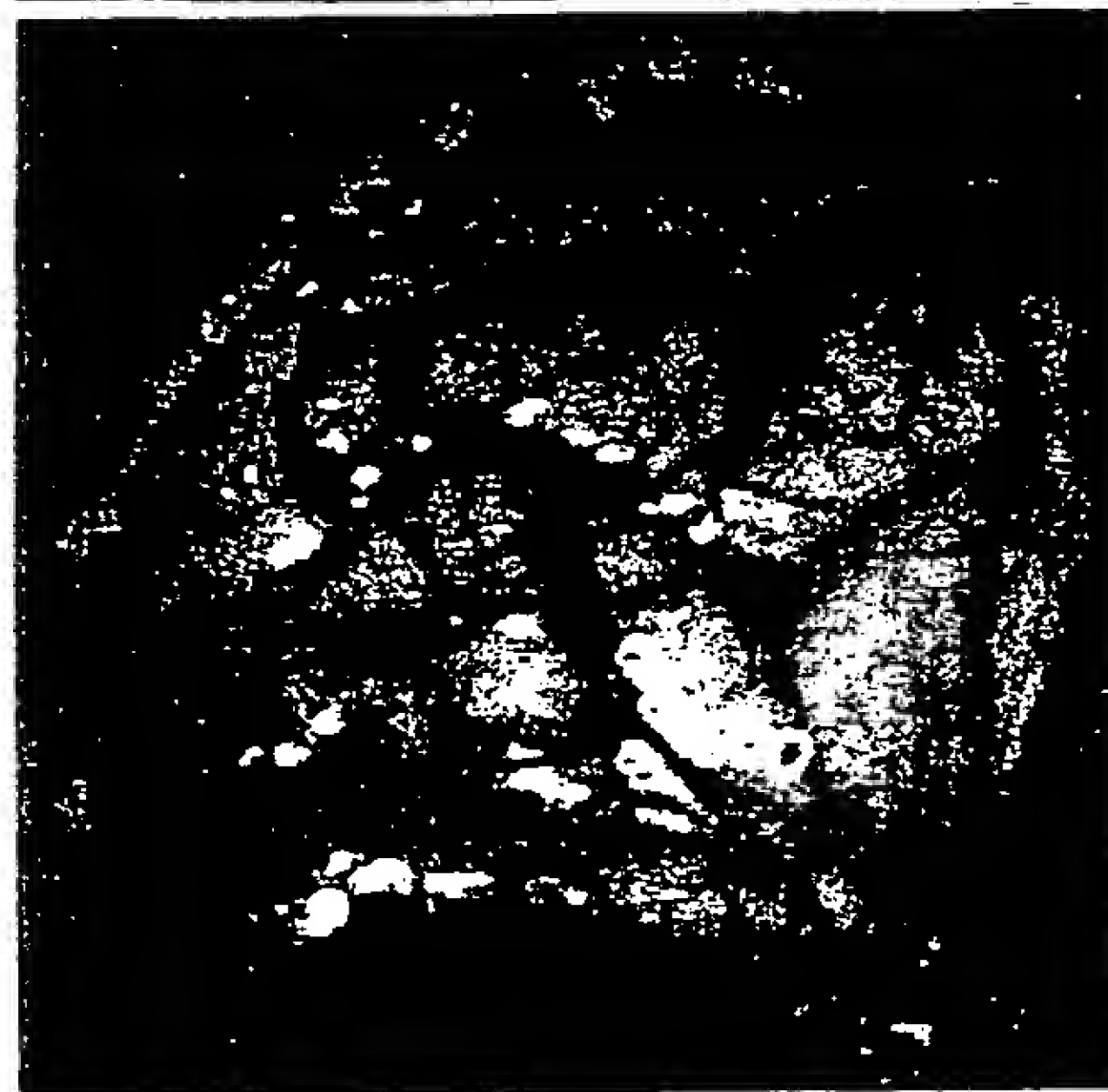

Fig. 25



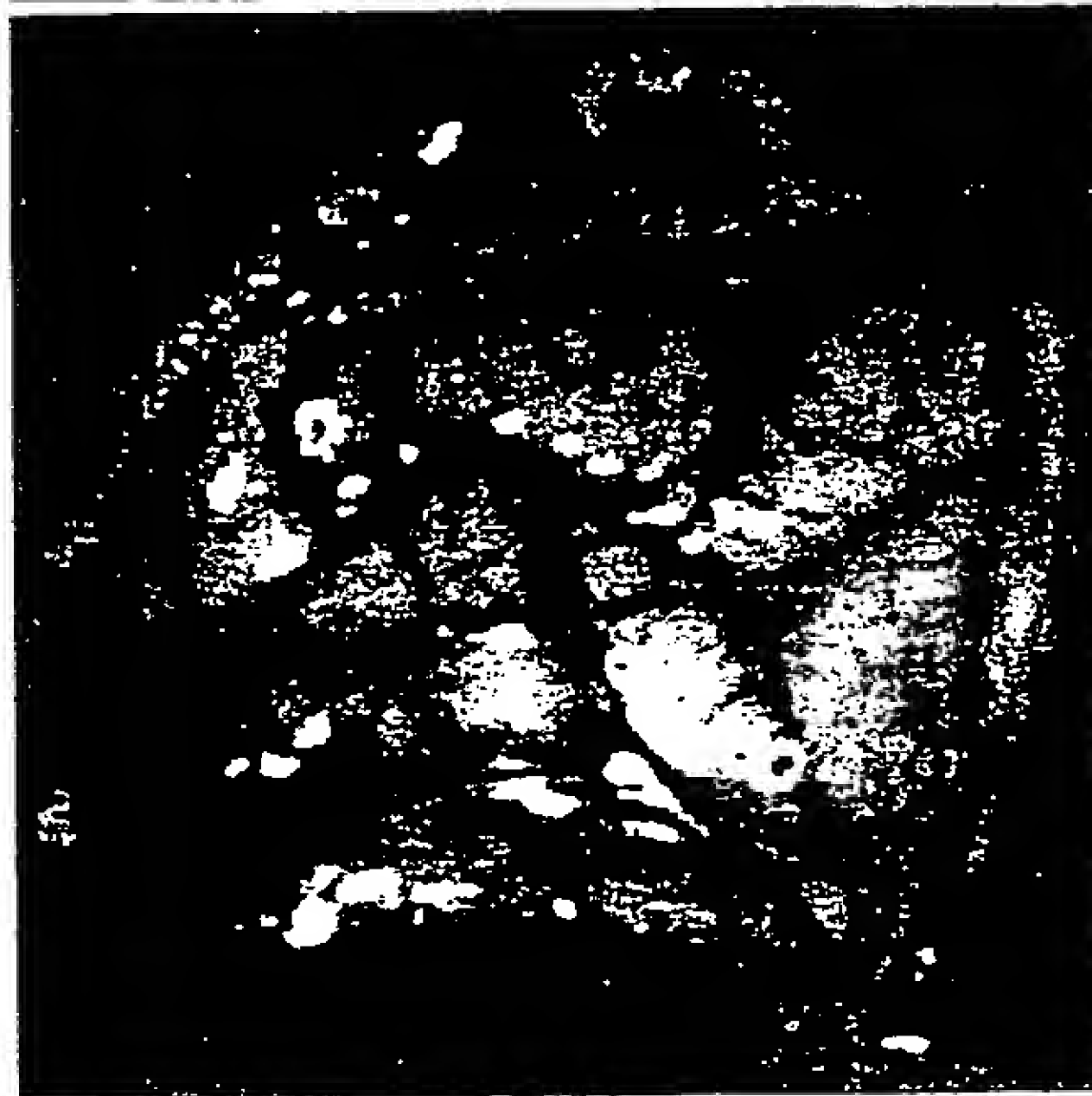

Fig. 26



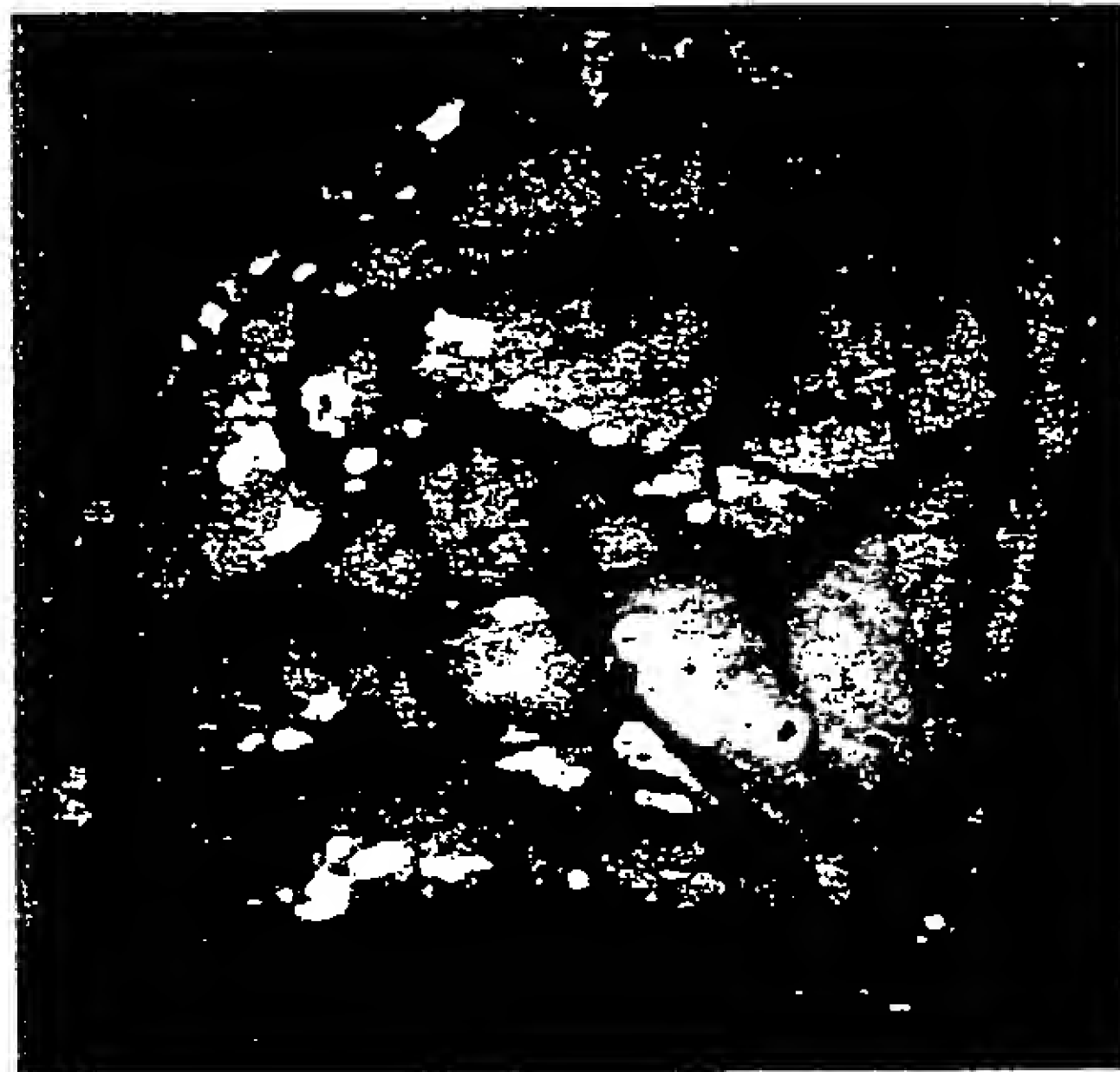

Fig. 27

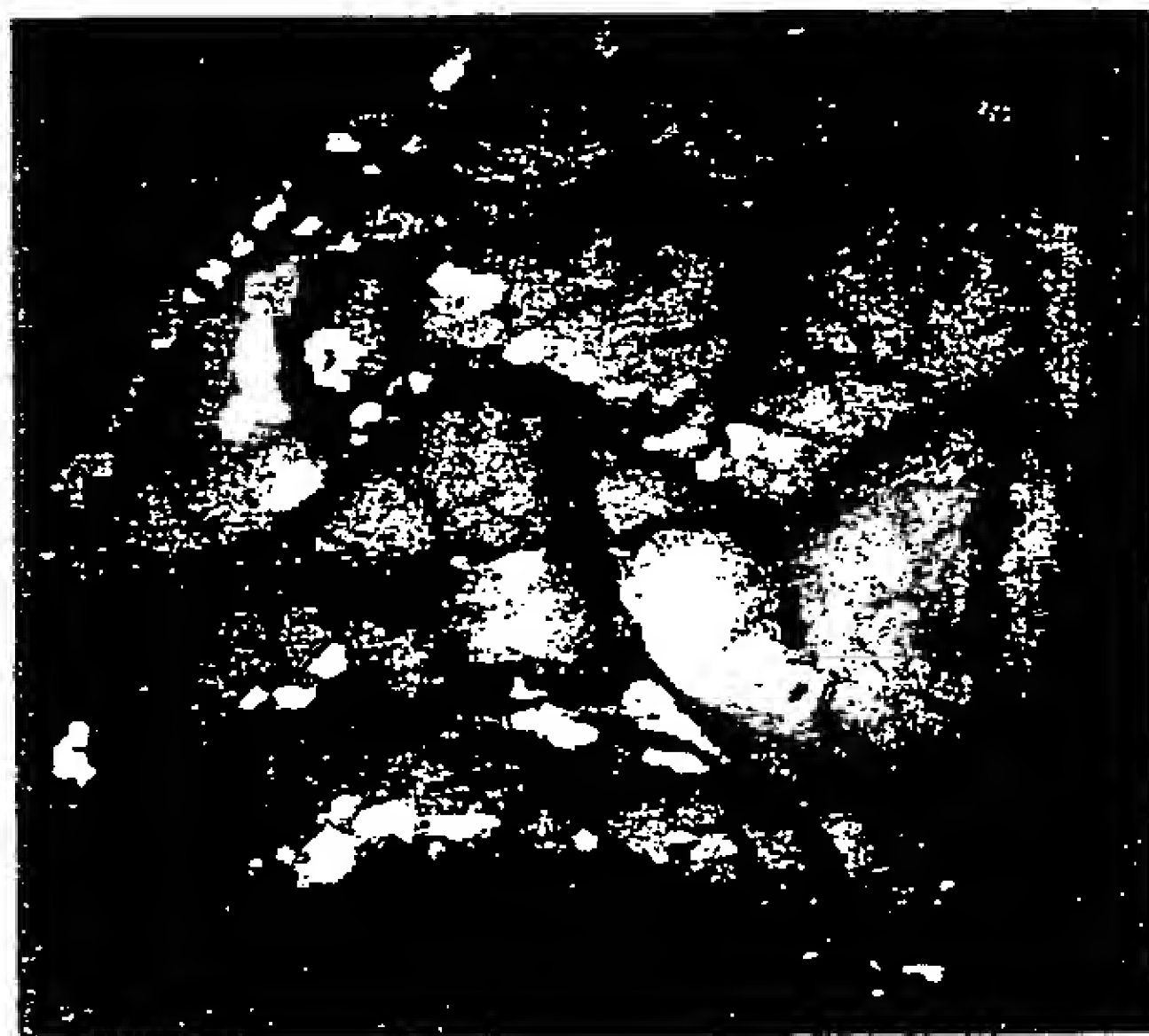

Fig. 28



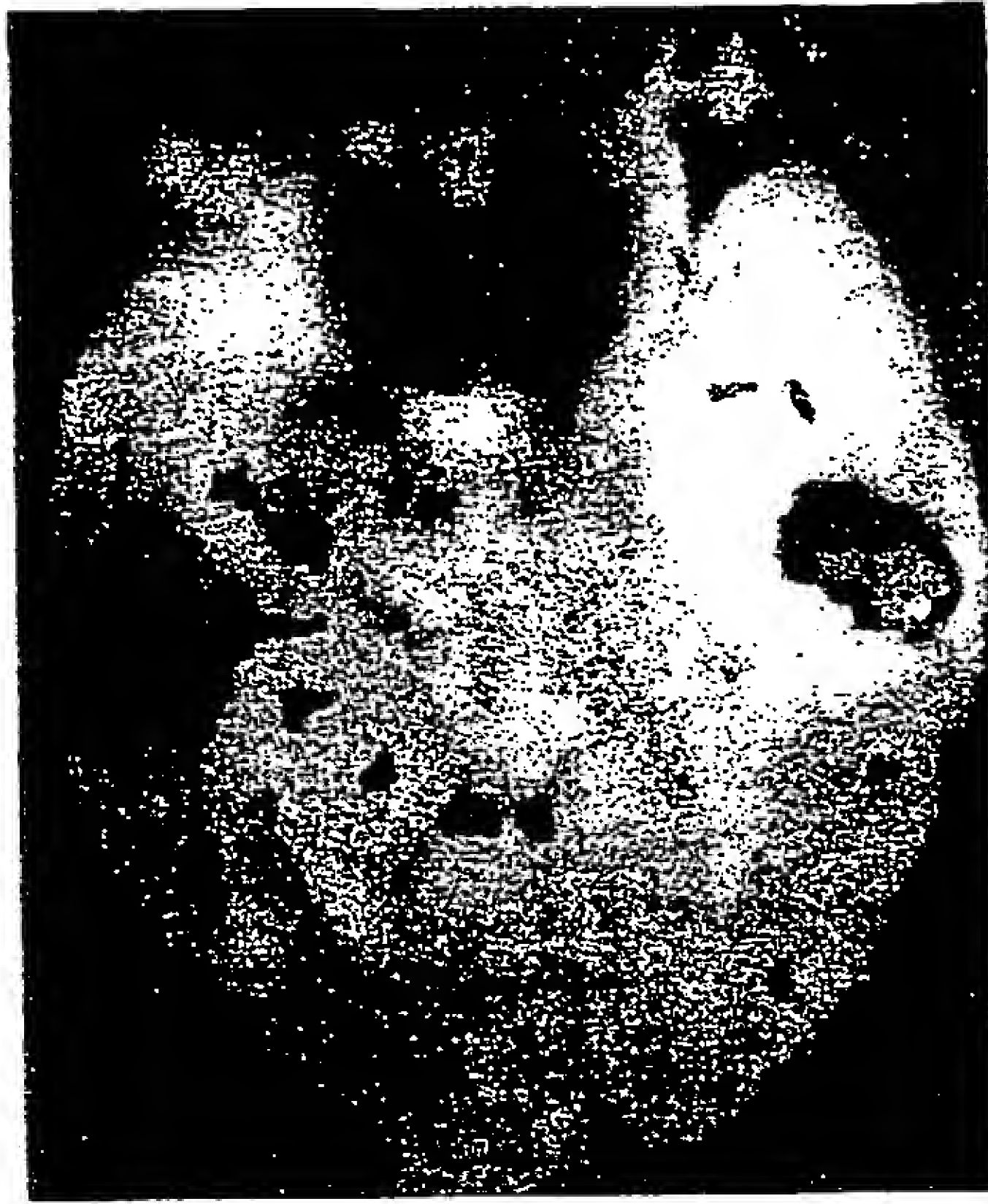

Fig. 29

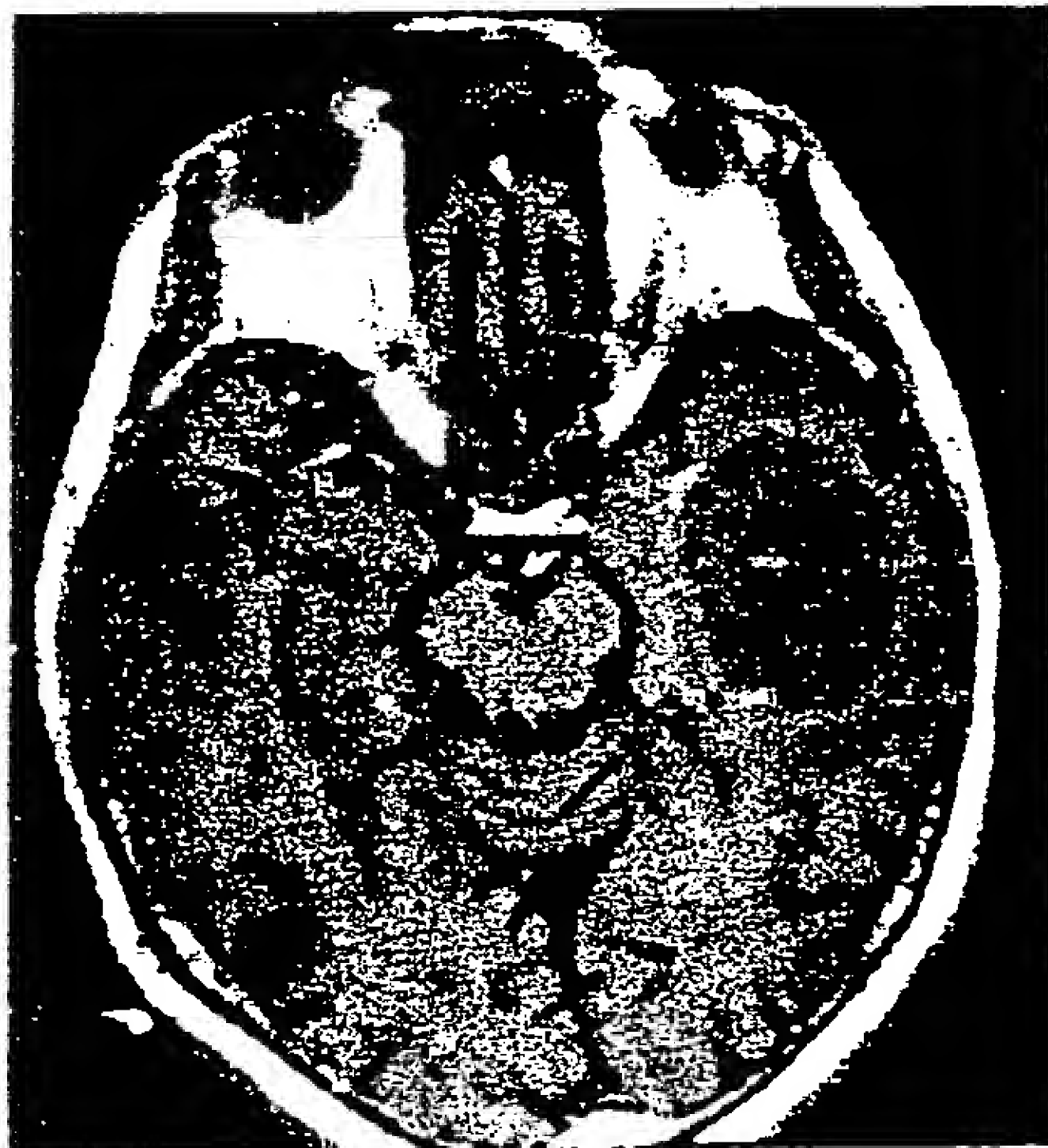

Fig. 30







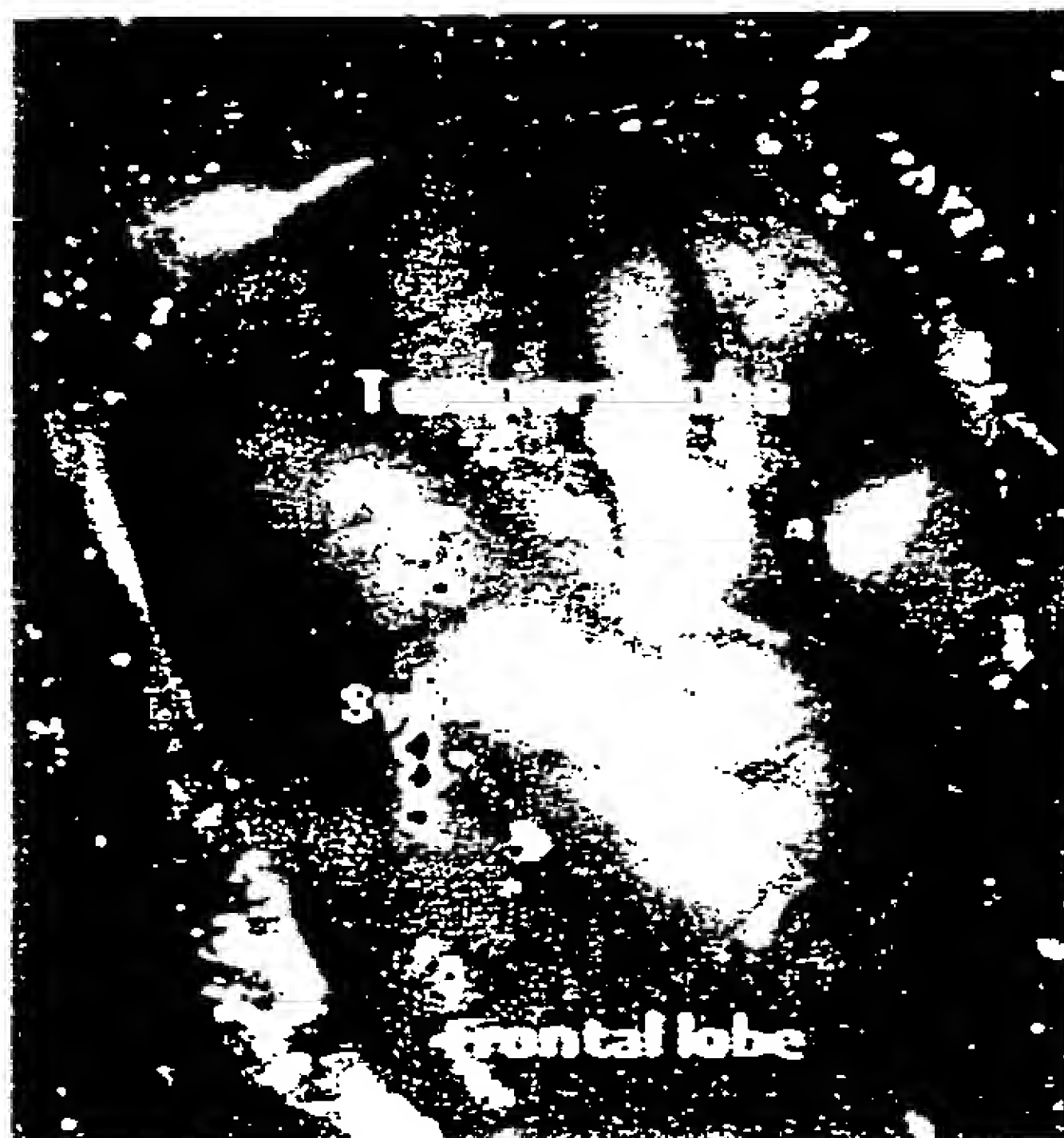

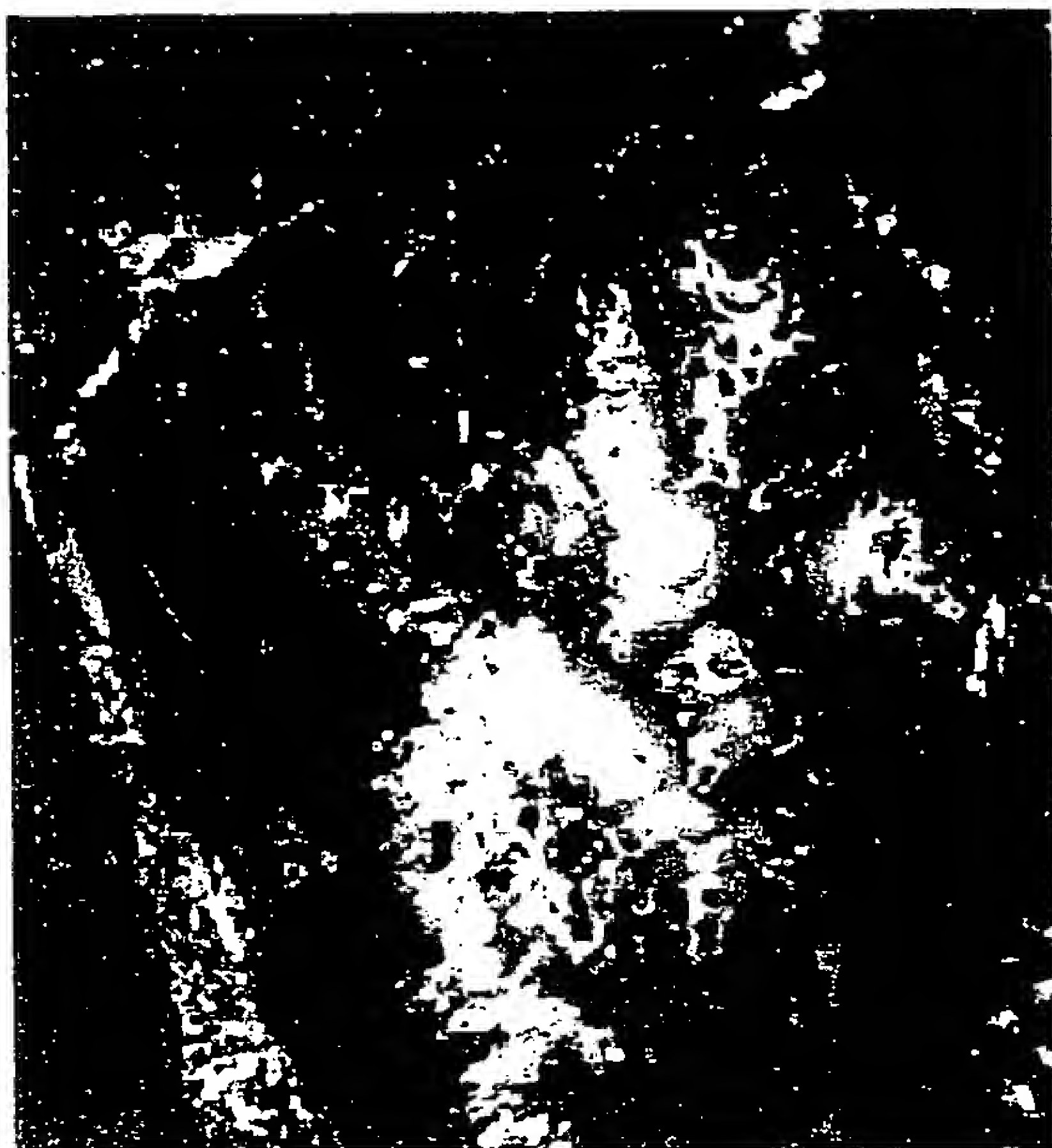

Fig. 31



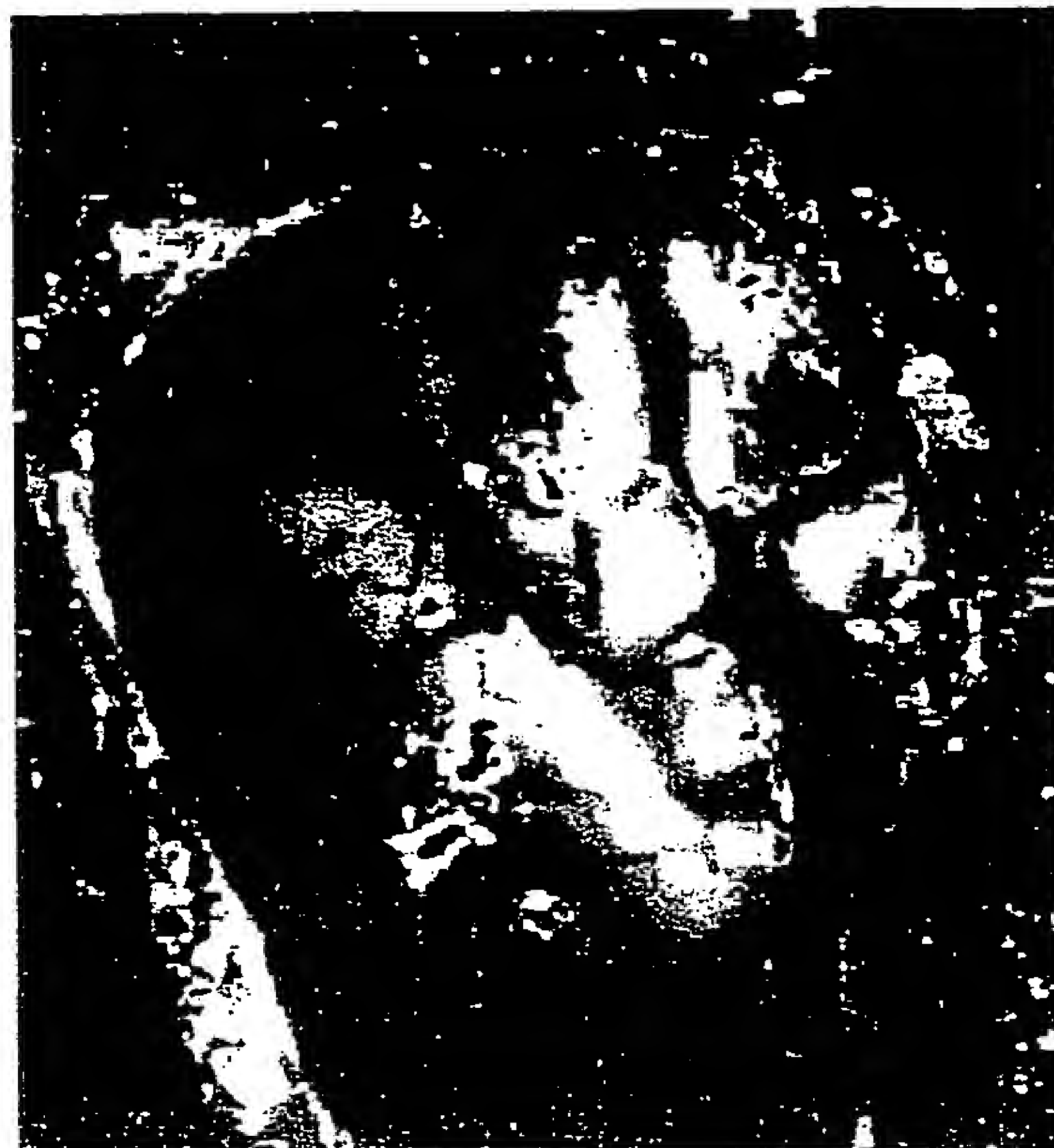

Fig. 32

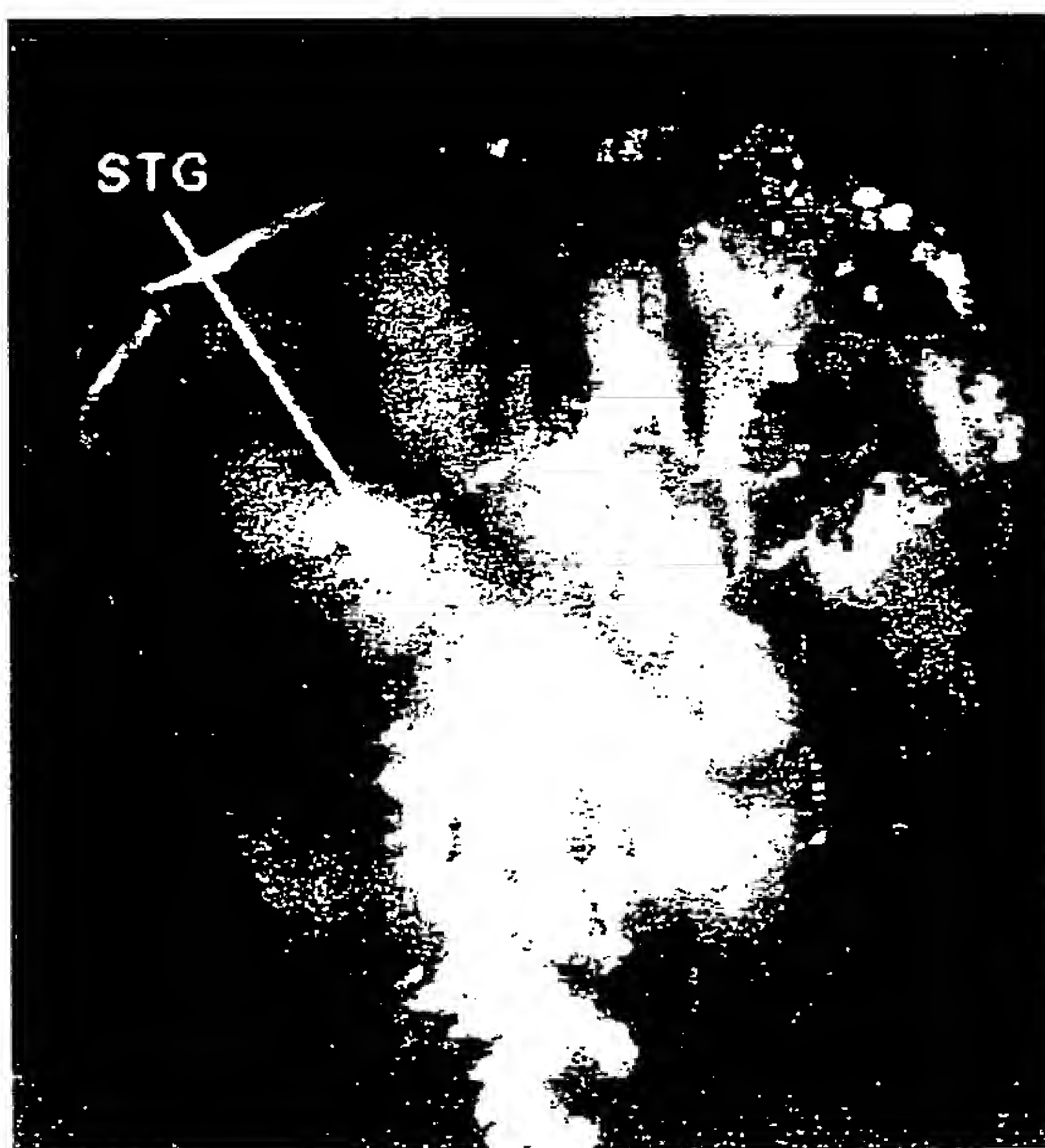

Fig. 33

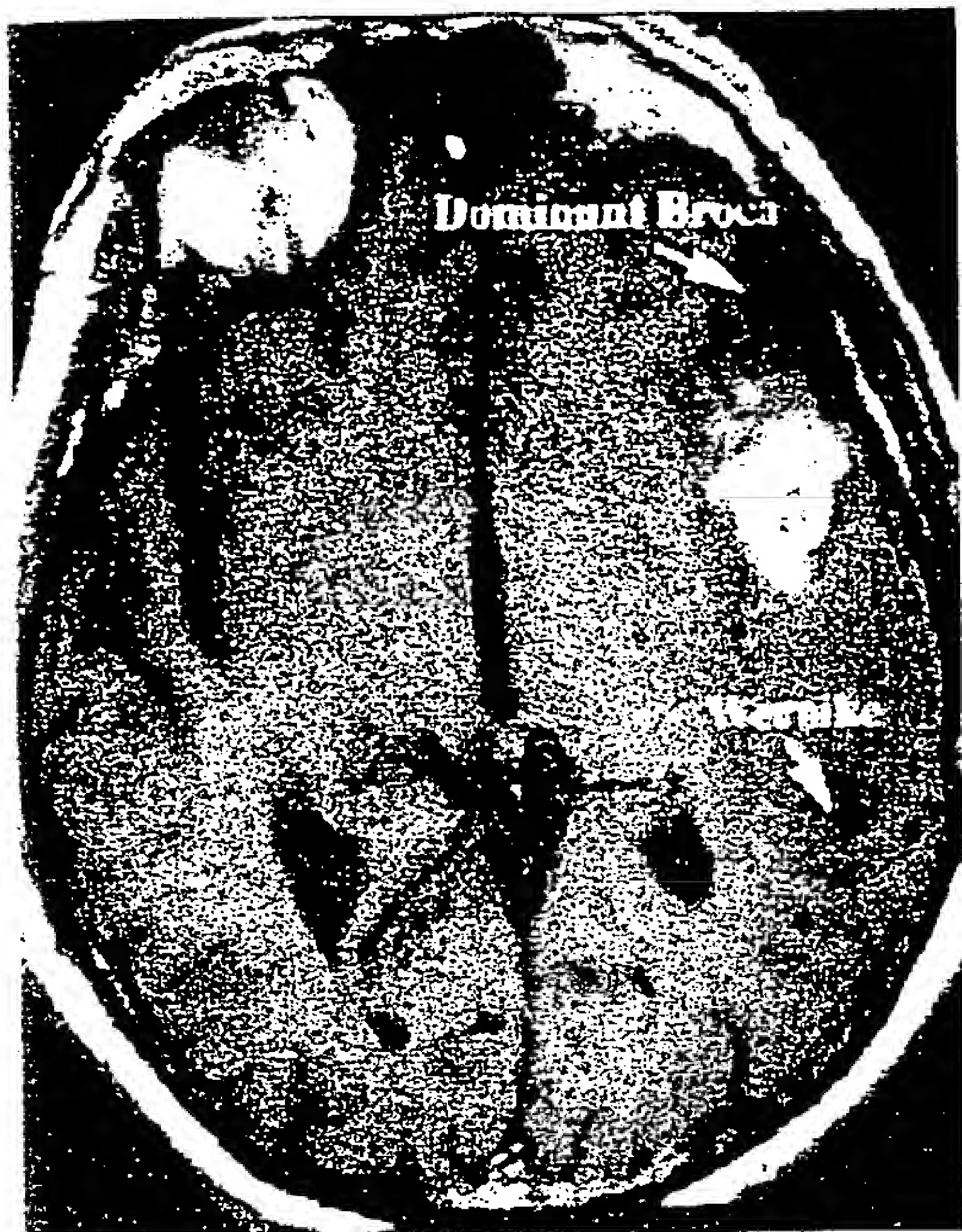

Fig. 34

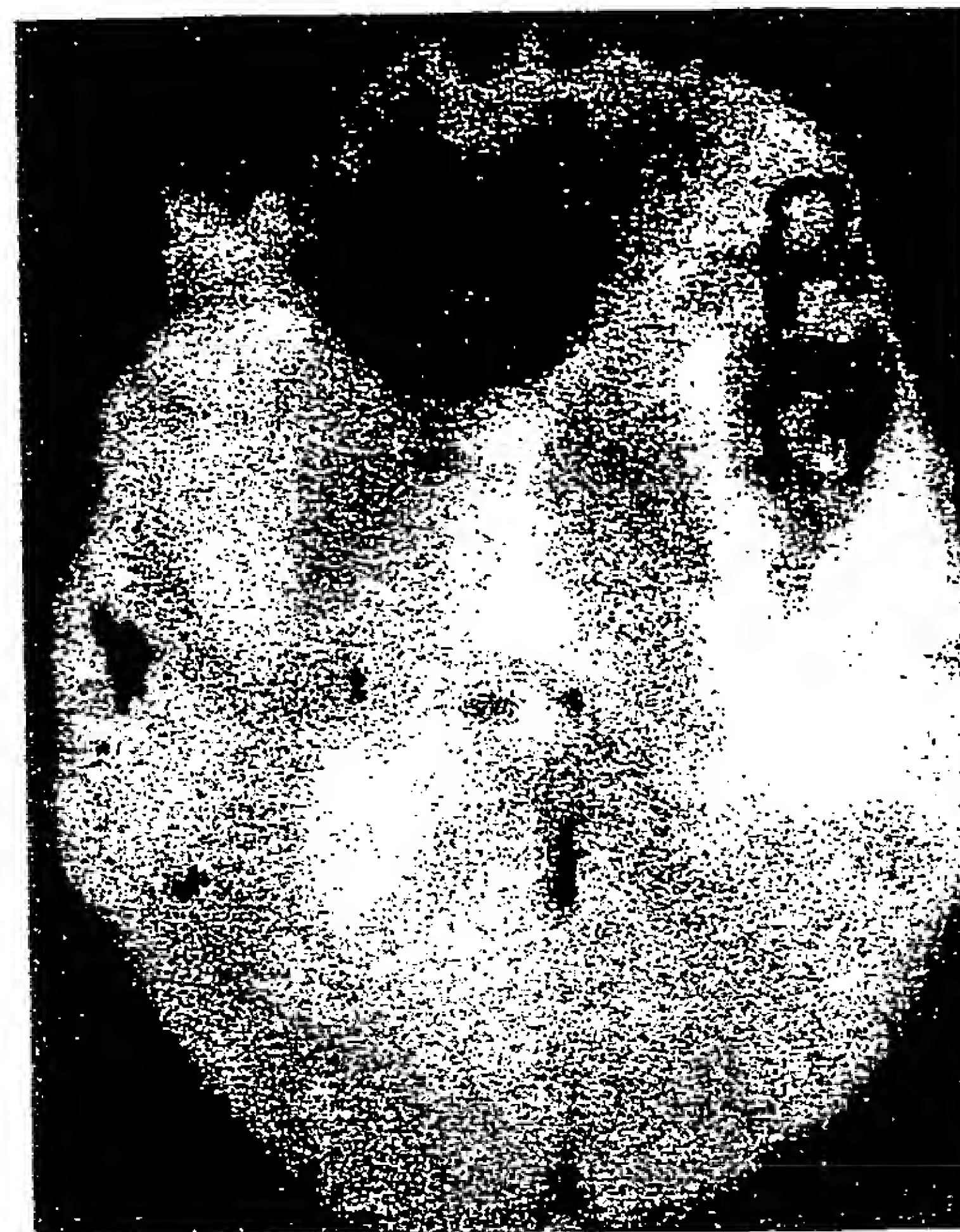

Fig. 35



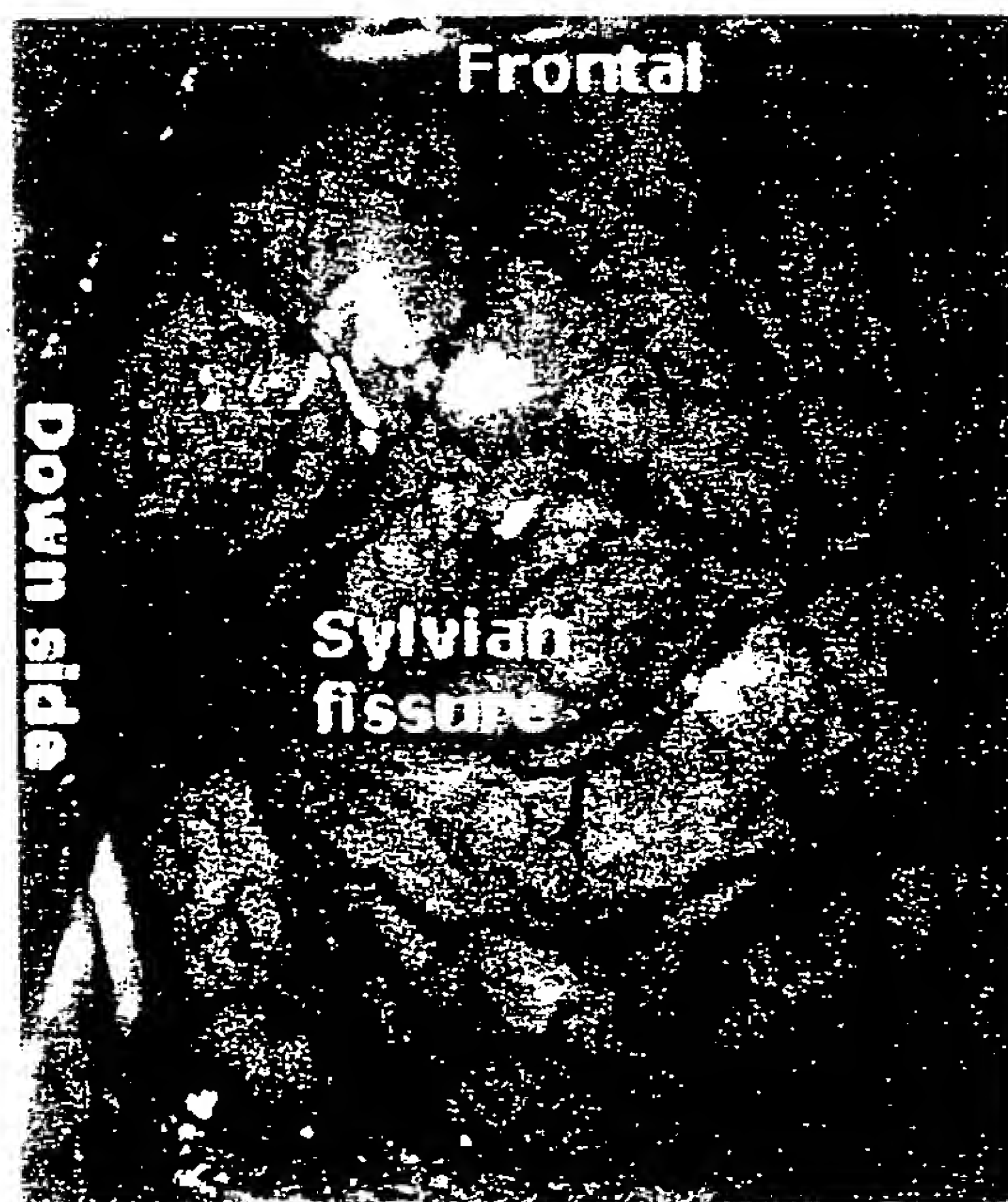

Fig. 36

Fig. 37



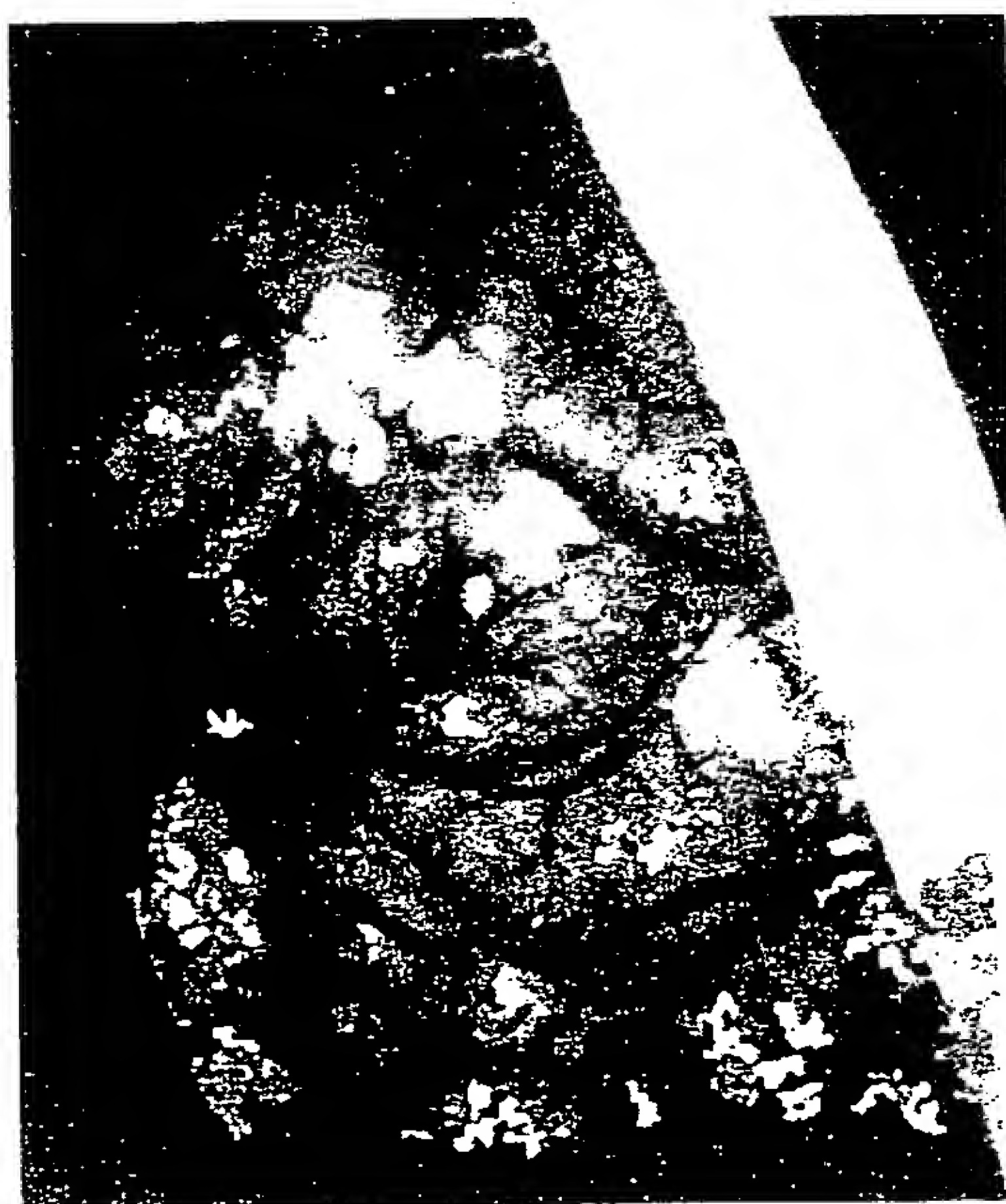

Fig. 38



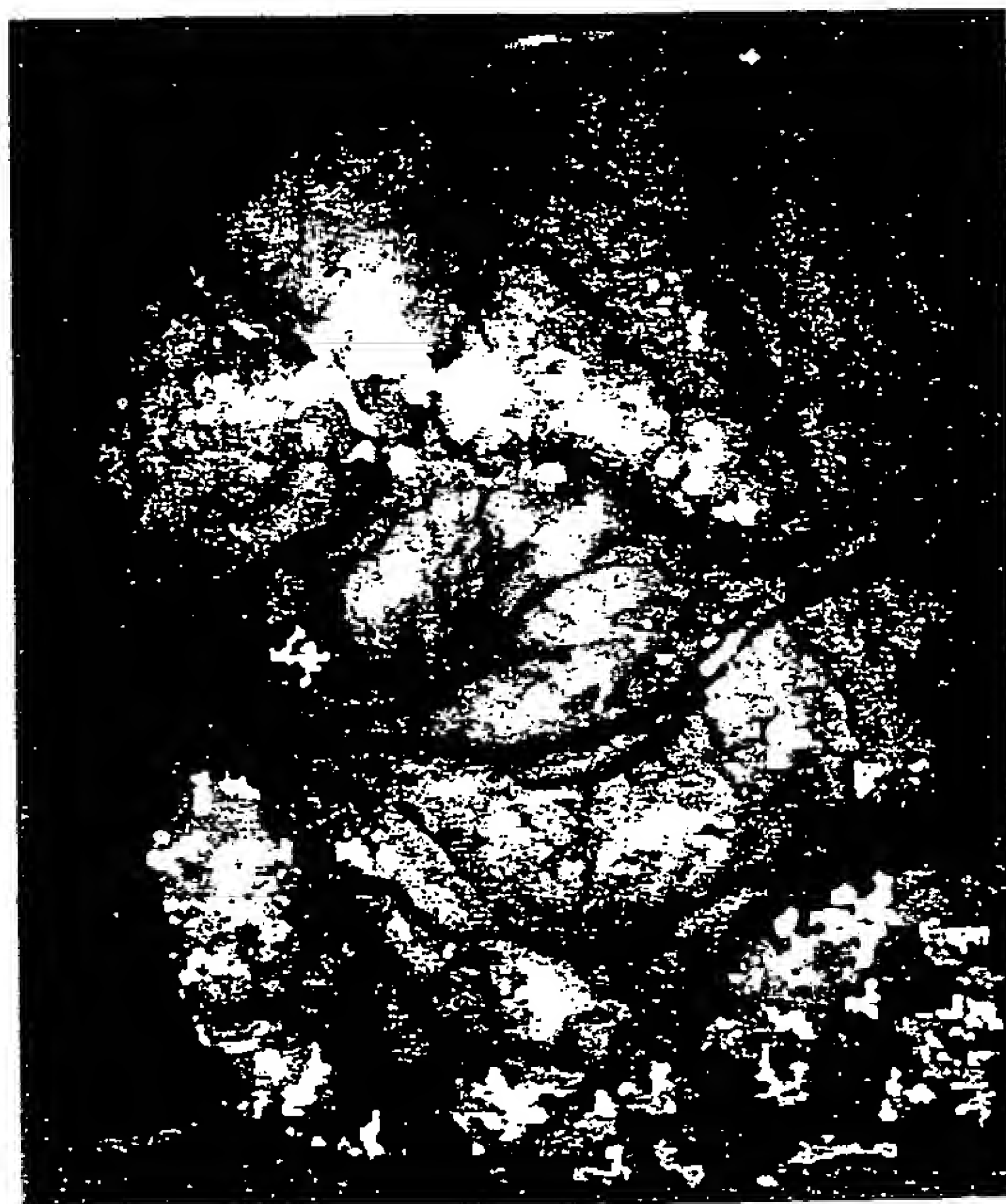

Fig. 39





Fig. 40



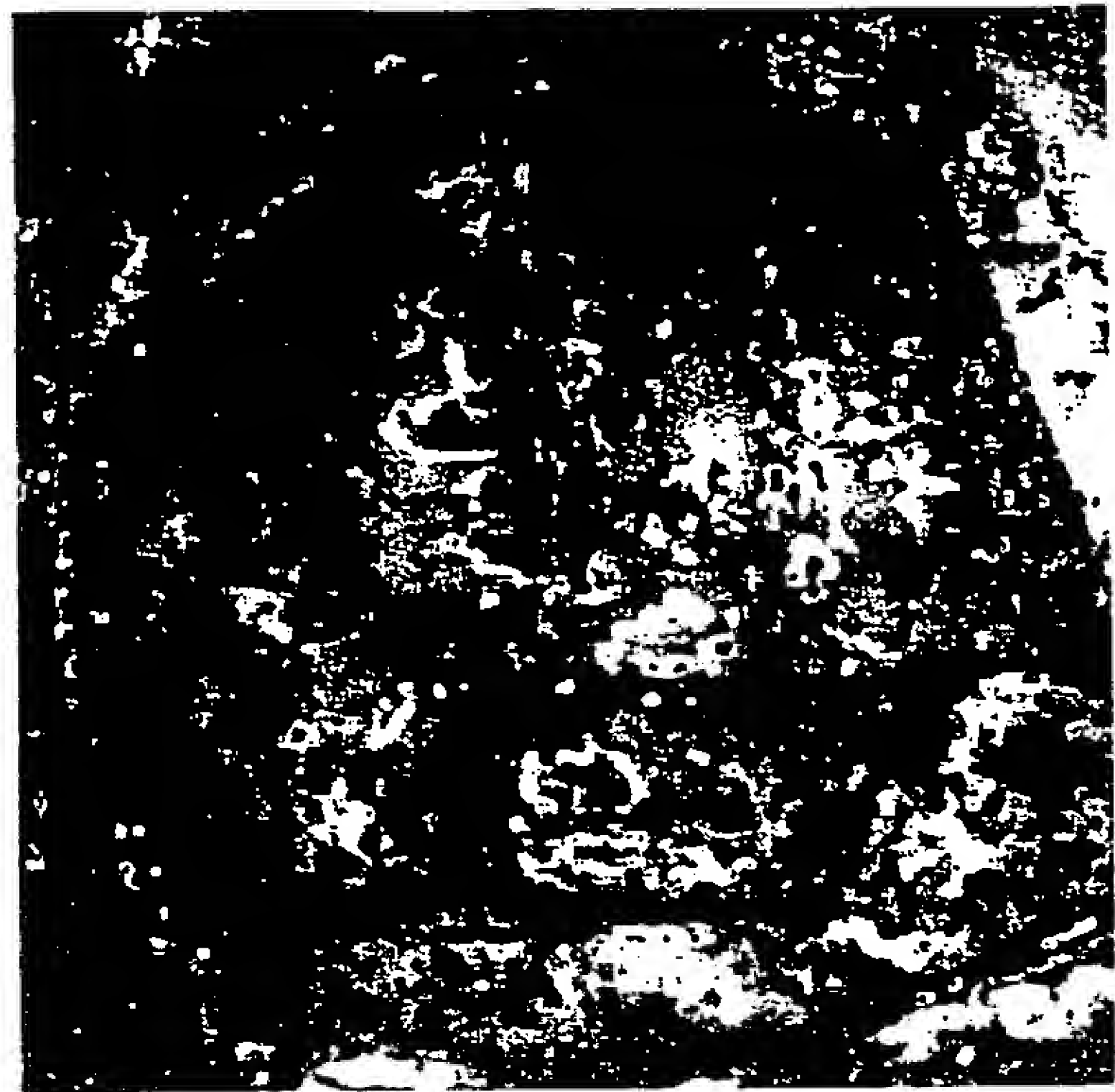

Fig. 41

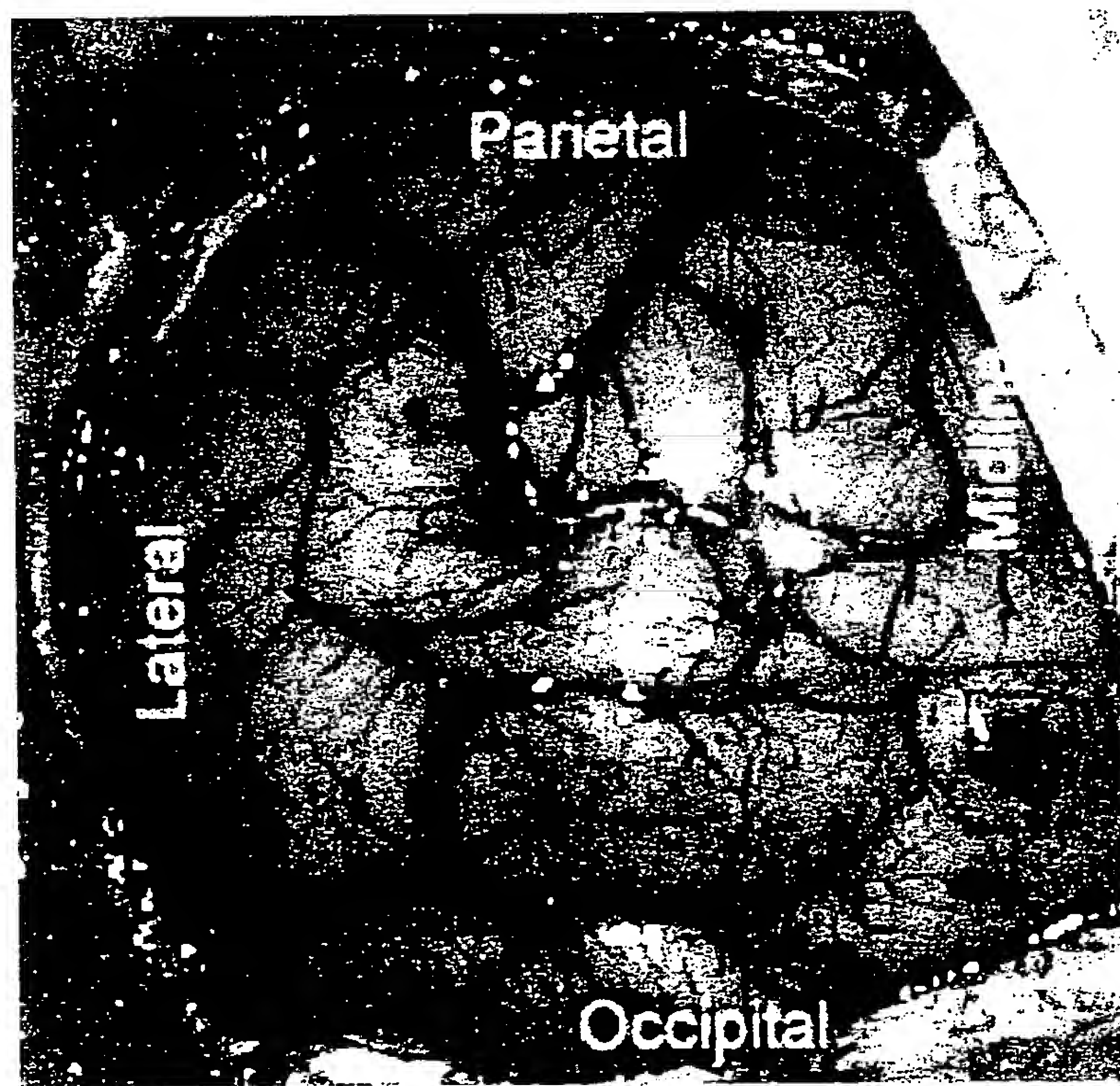

Fig. 42



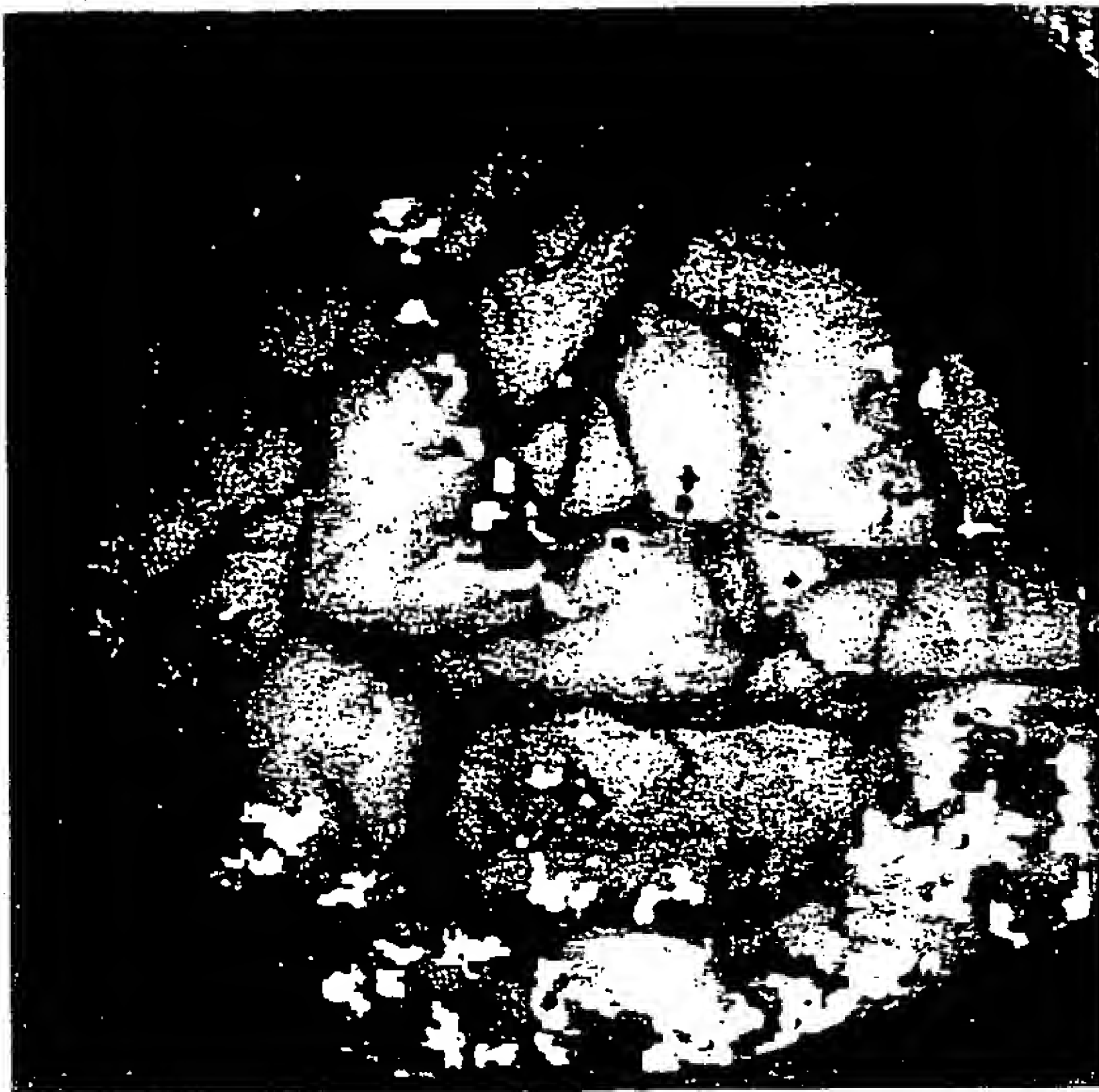

Fig. 43



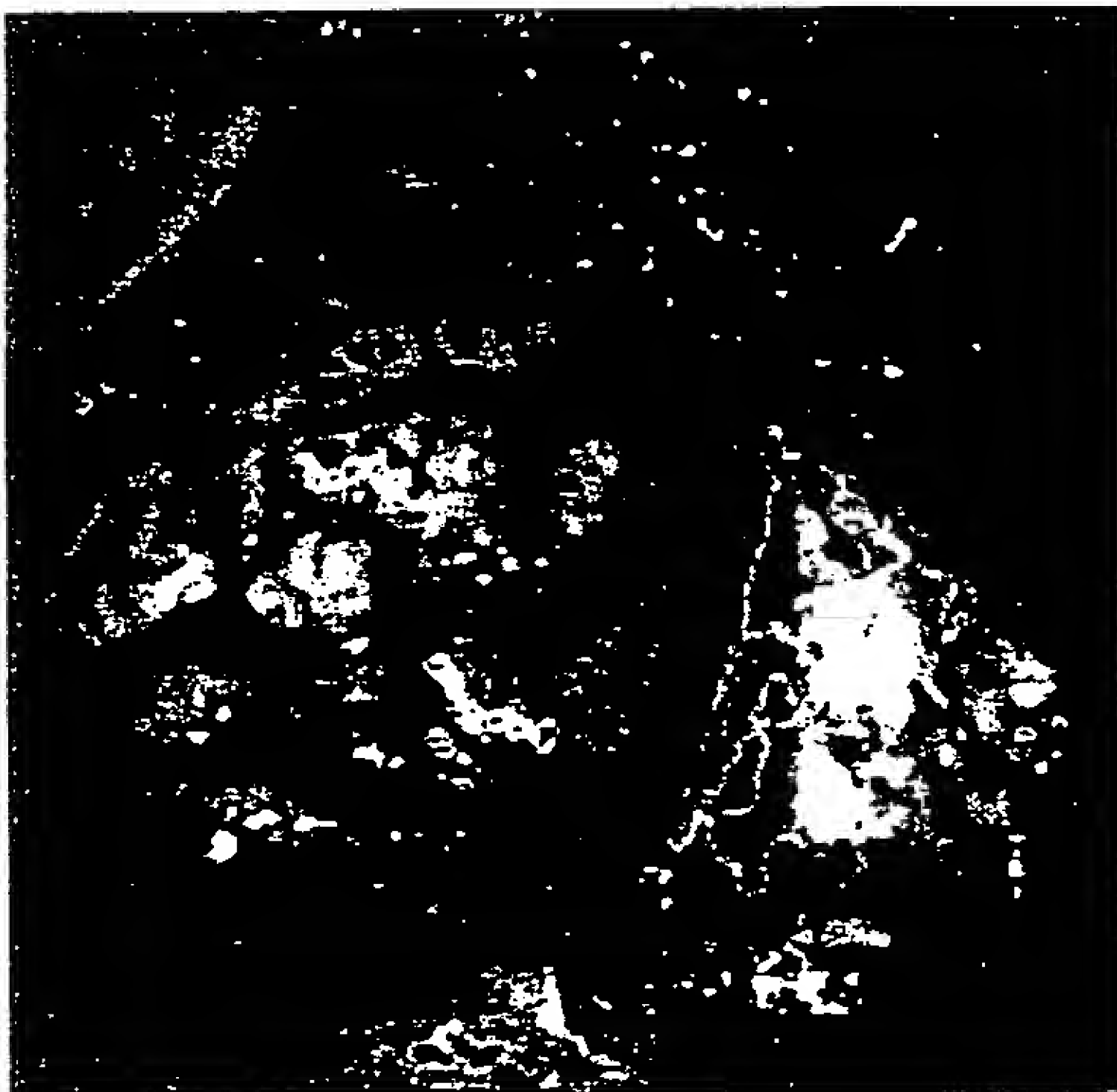

Fig. 44

Fig. 45

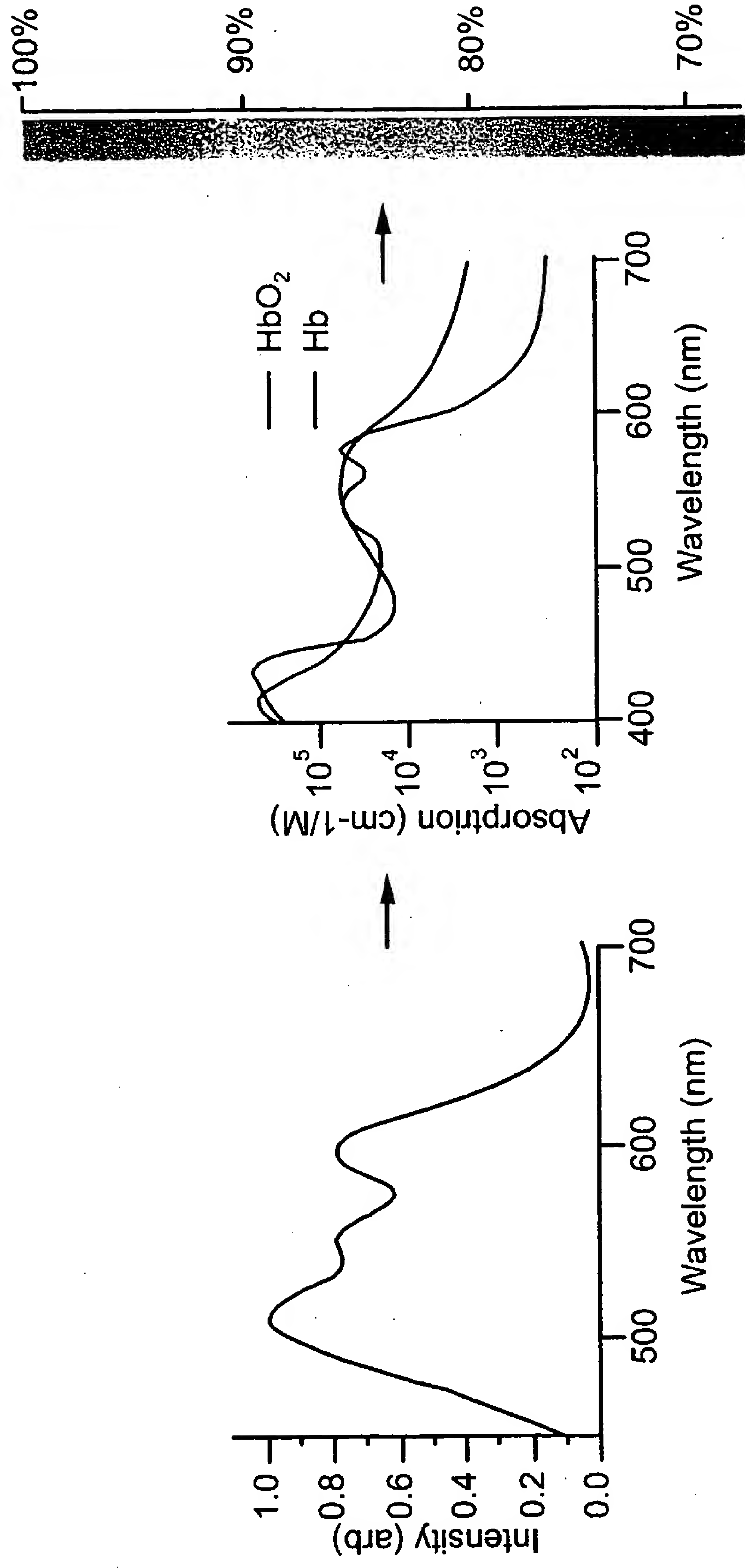

Fig. 46

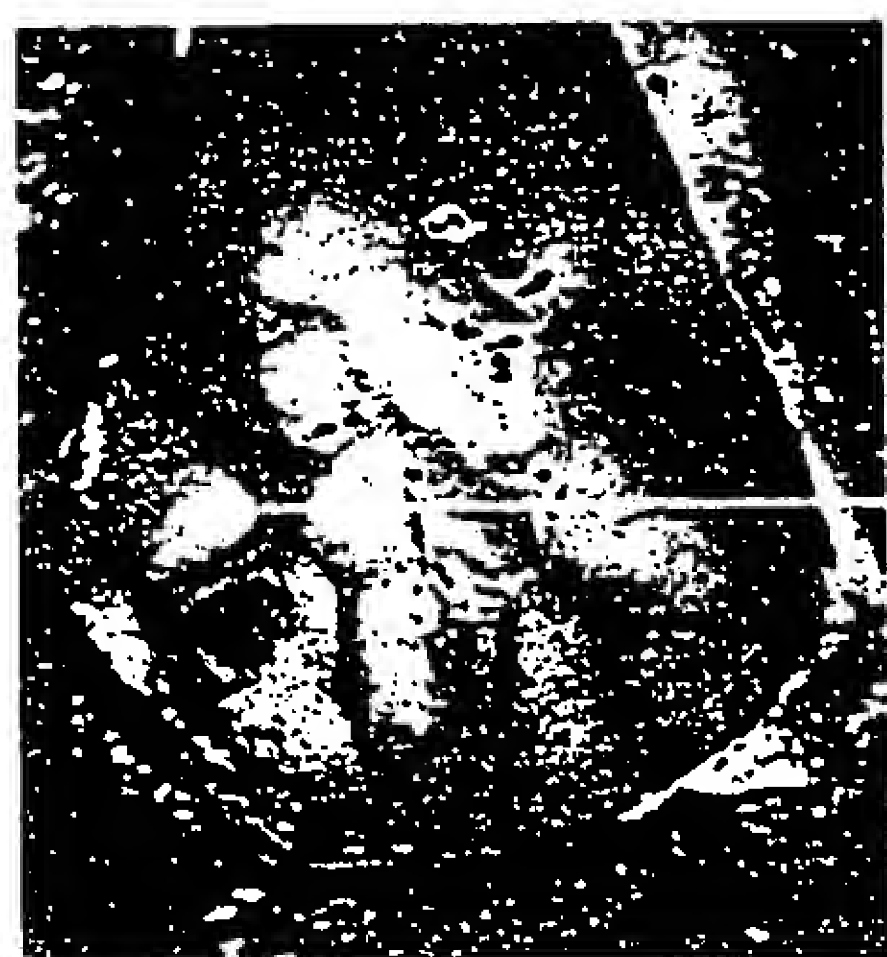

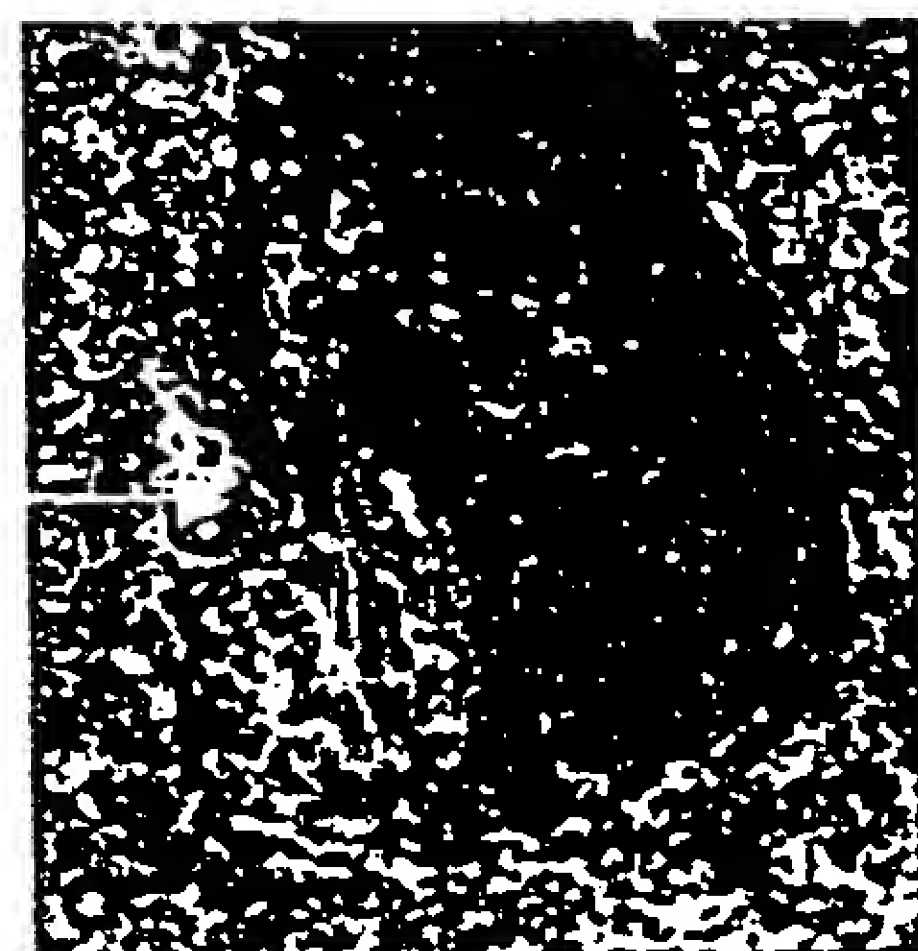

Fig. 47



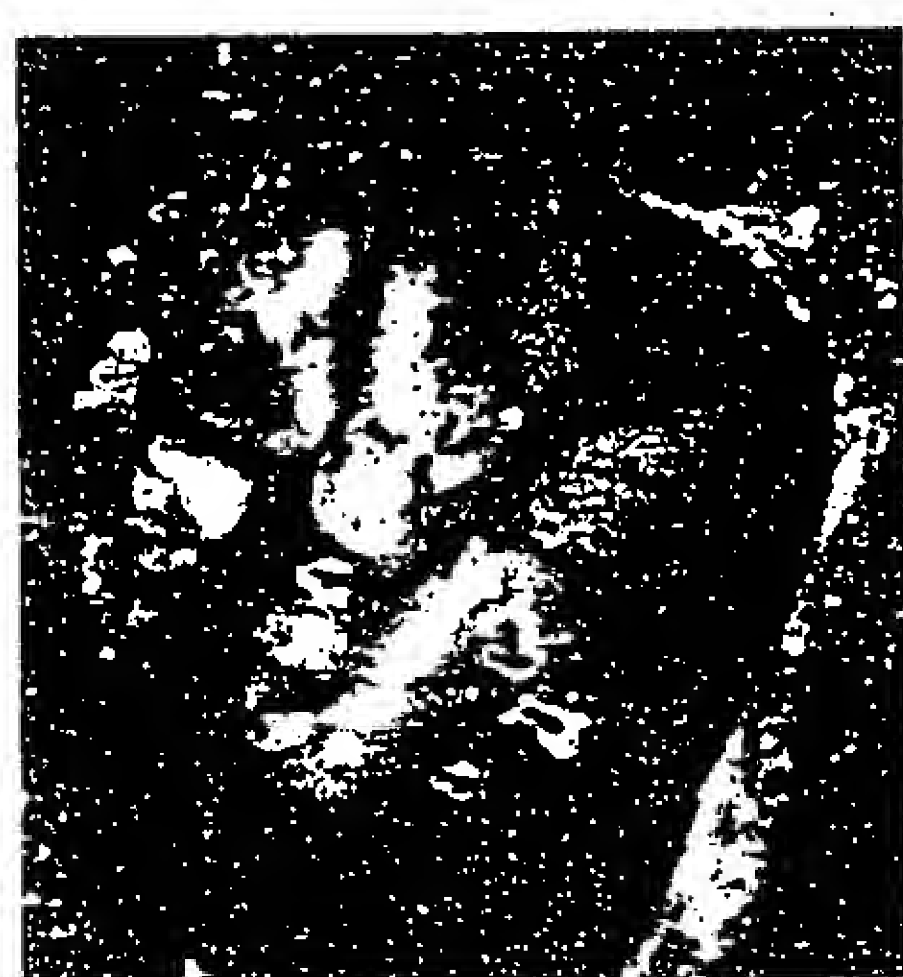

-



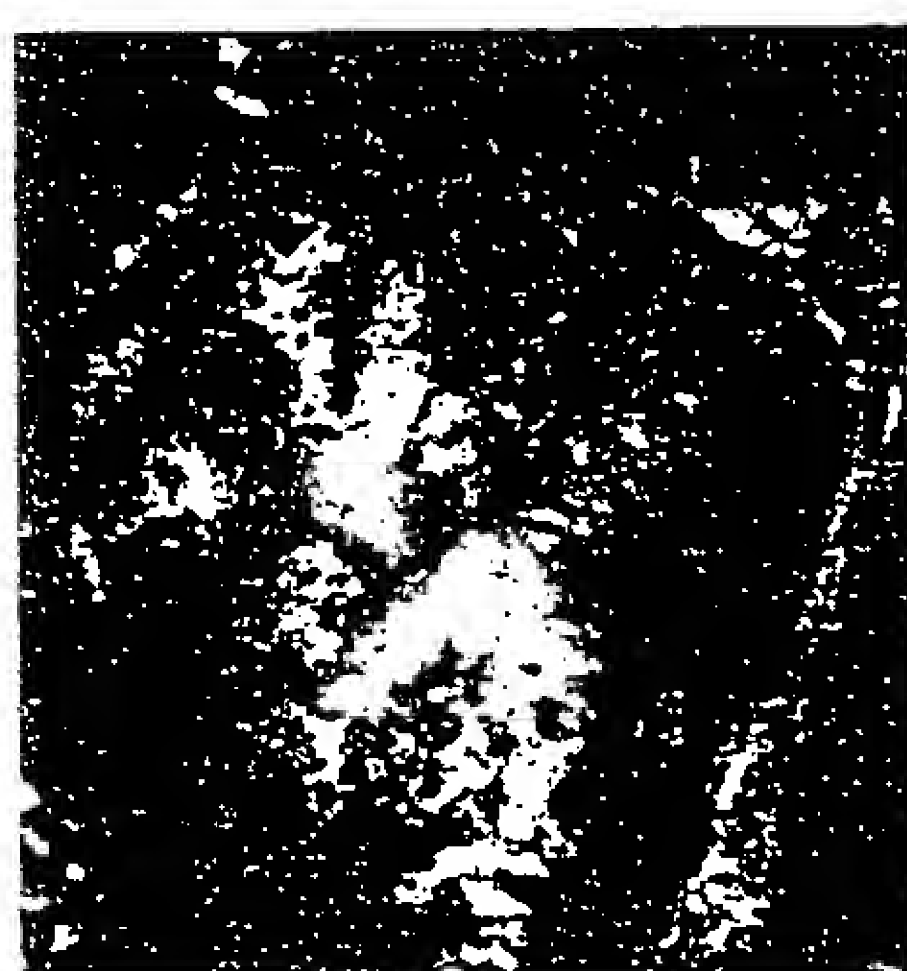

=



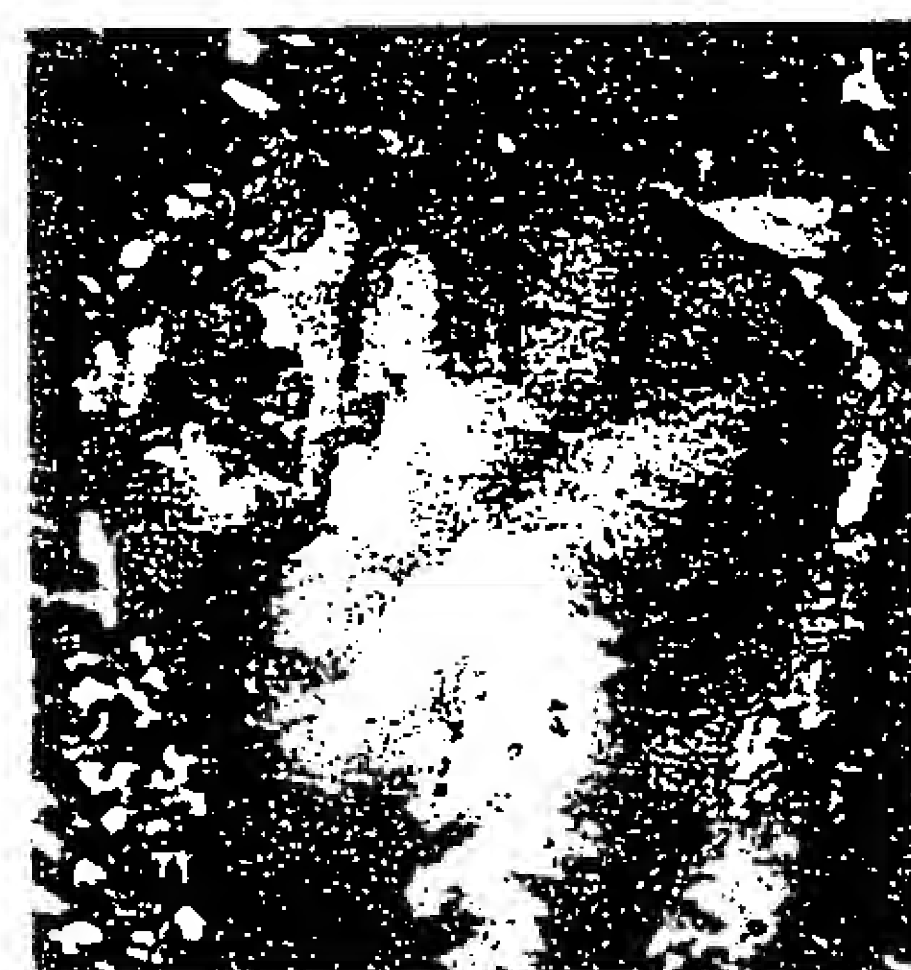

Fig. 48



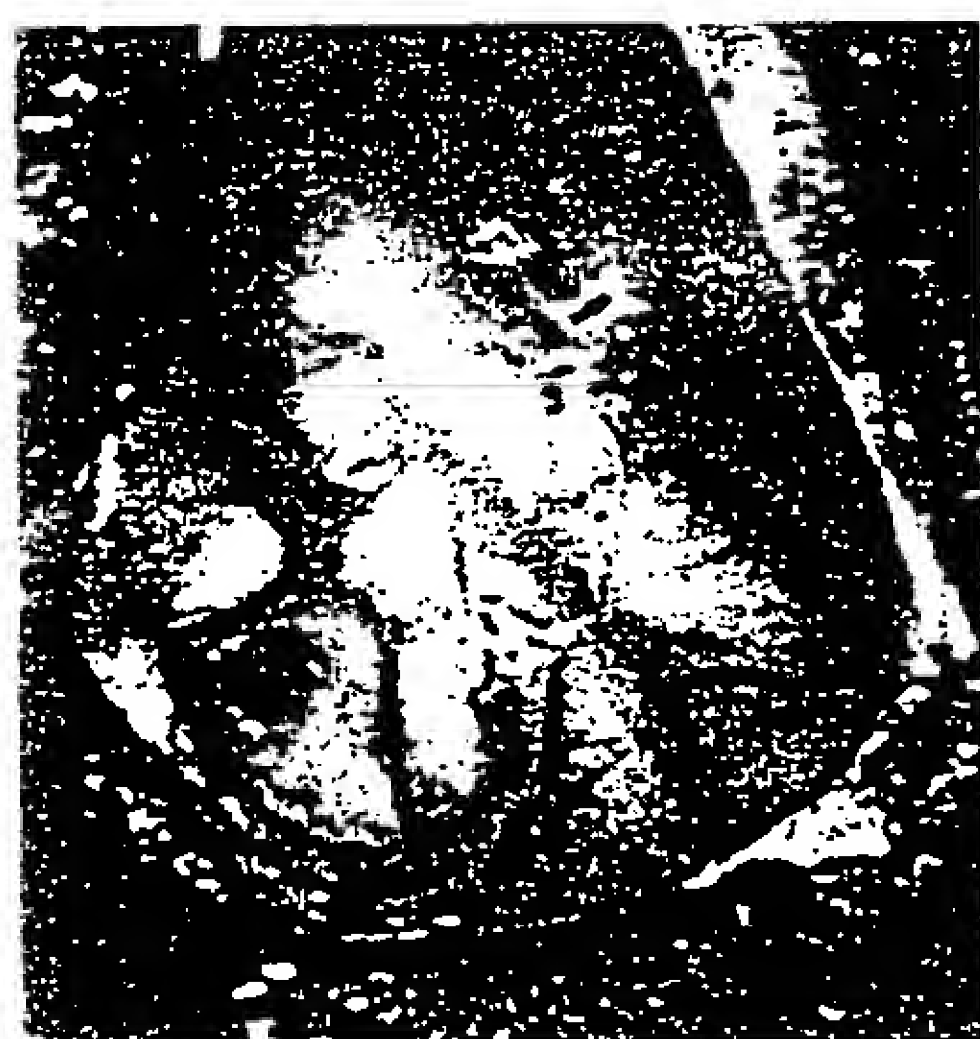

+



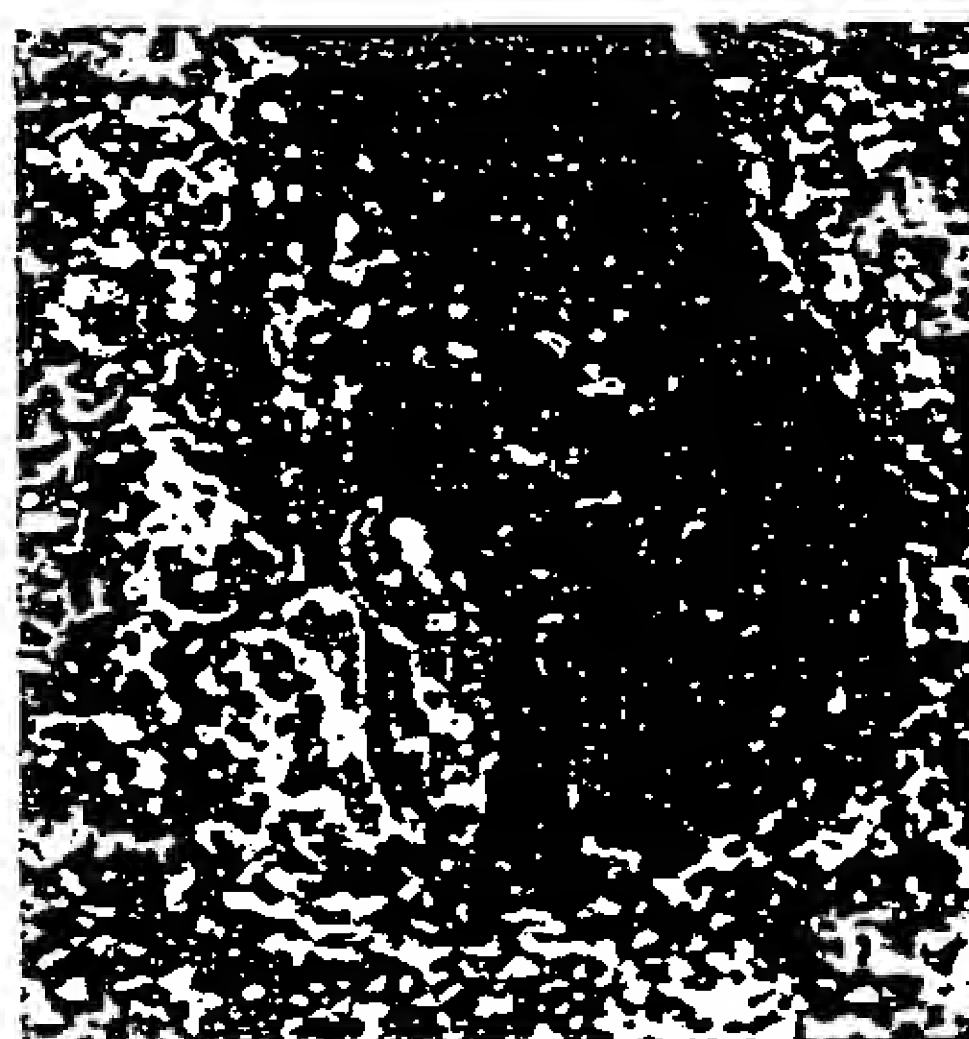

=



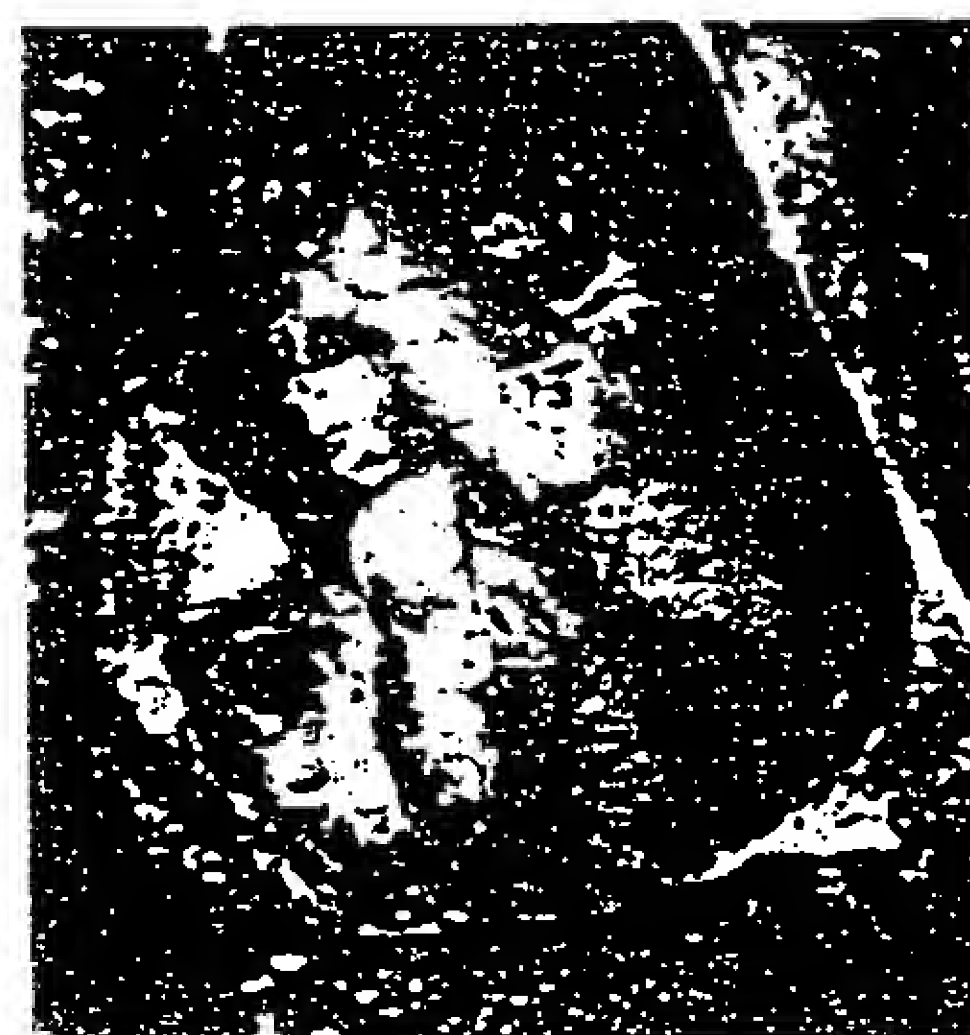

Fig. 49



1. The first thing I did was to go to the bank and get some money out of the machine. I was a bit nervous at first, but I got used to it. I was a bit nervous at first, but I got used to it.

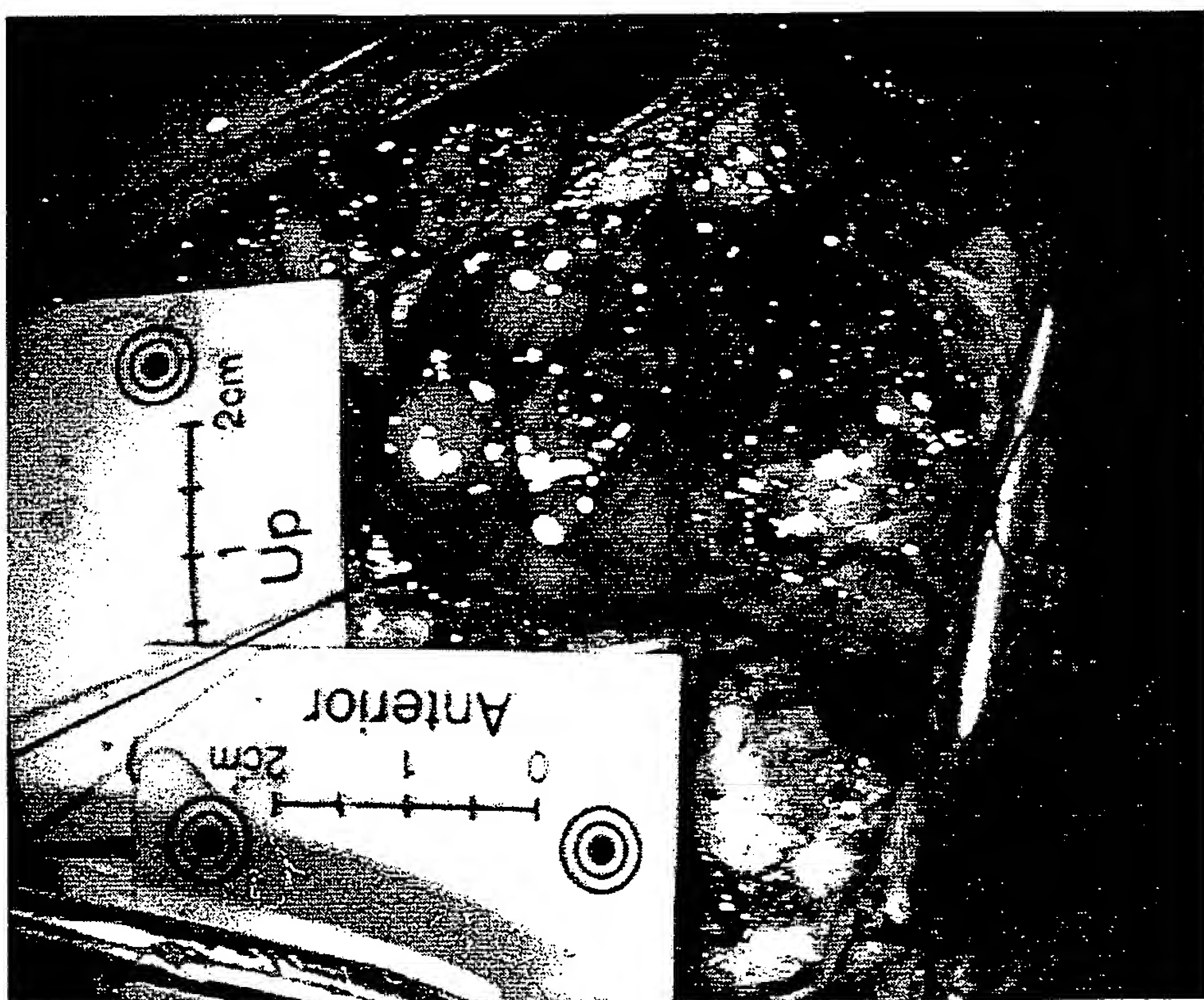

Fig. 50

Fig. 51a



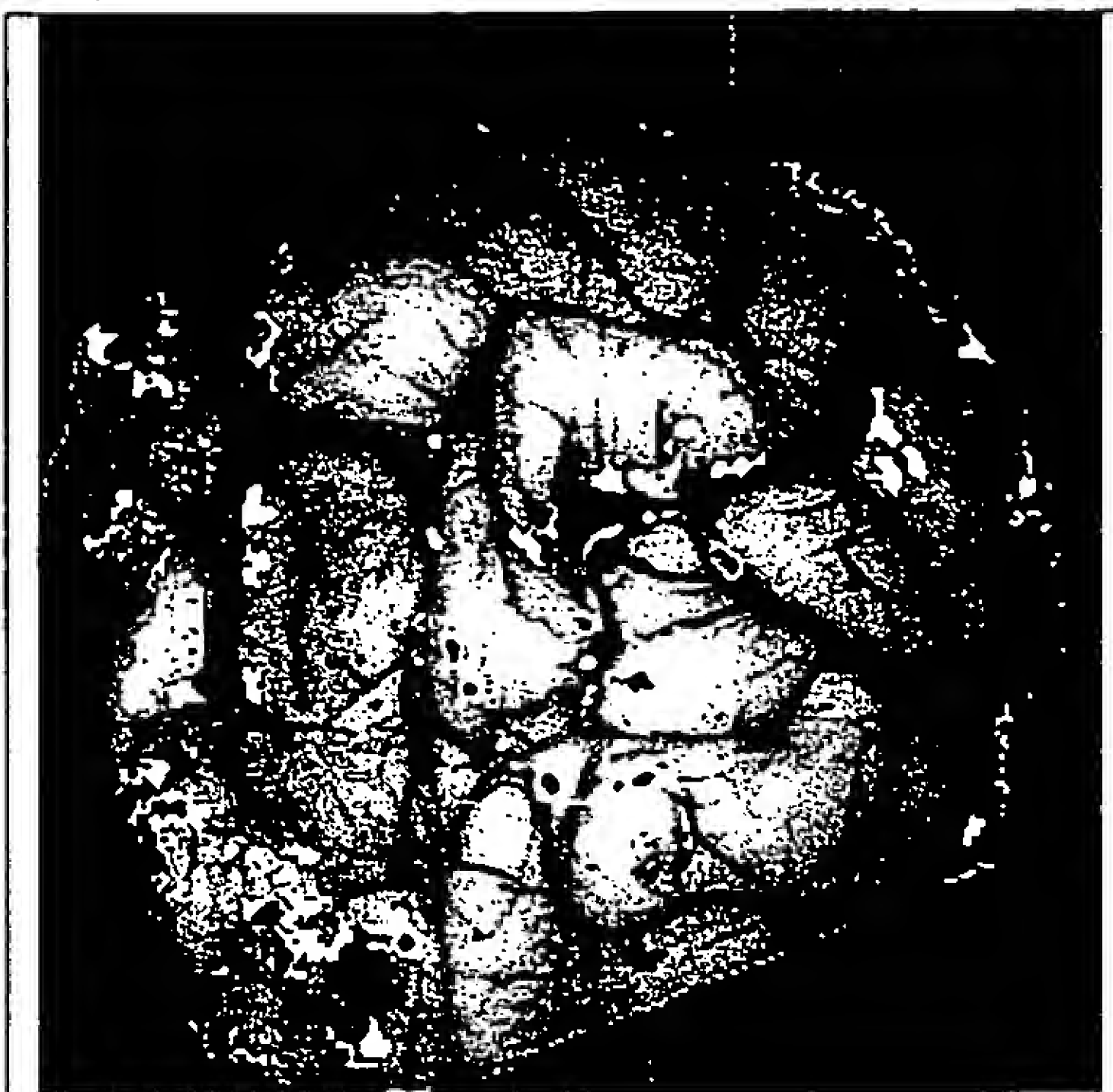

Fig. 51b



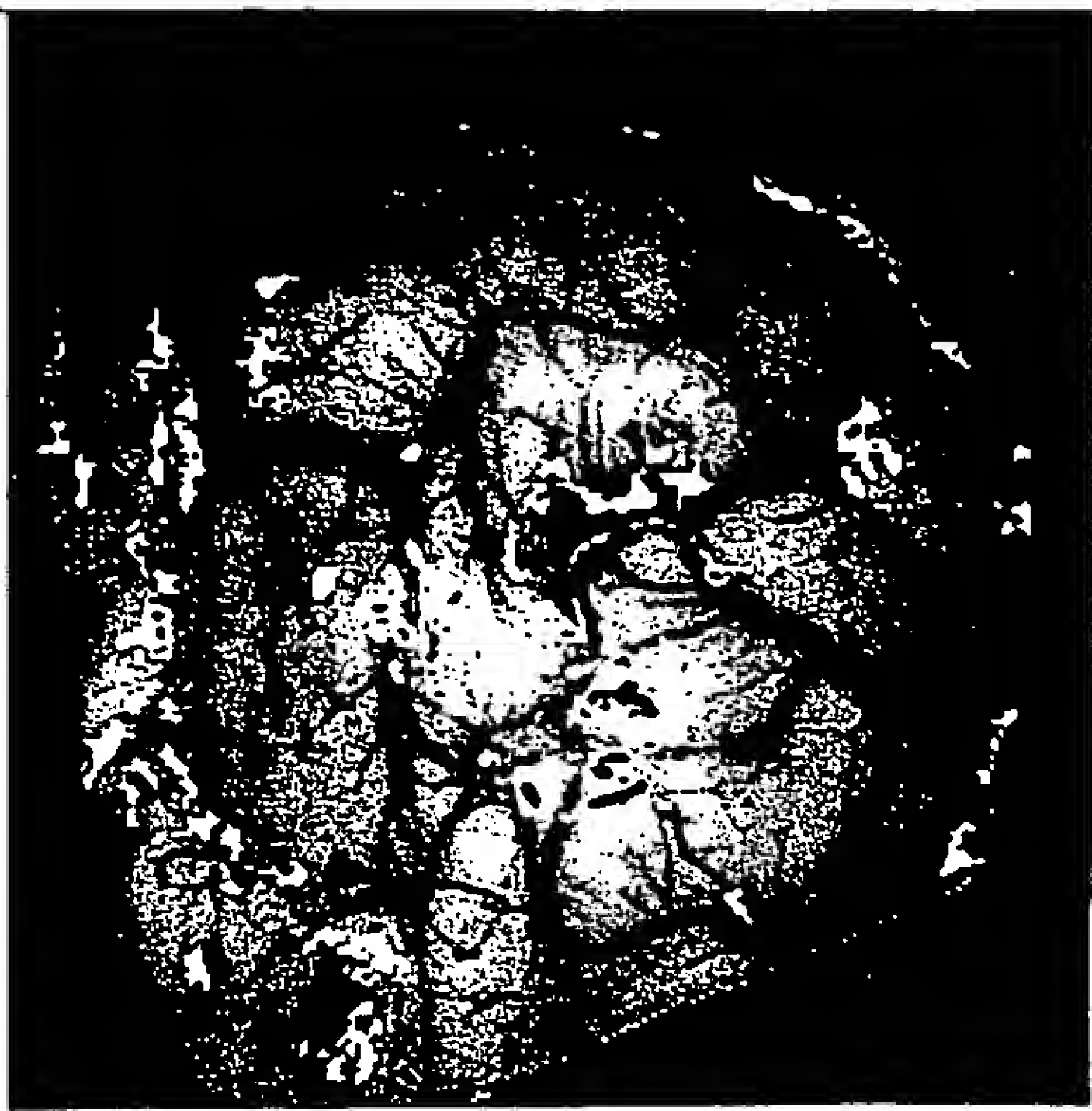

Fig 51c

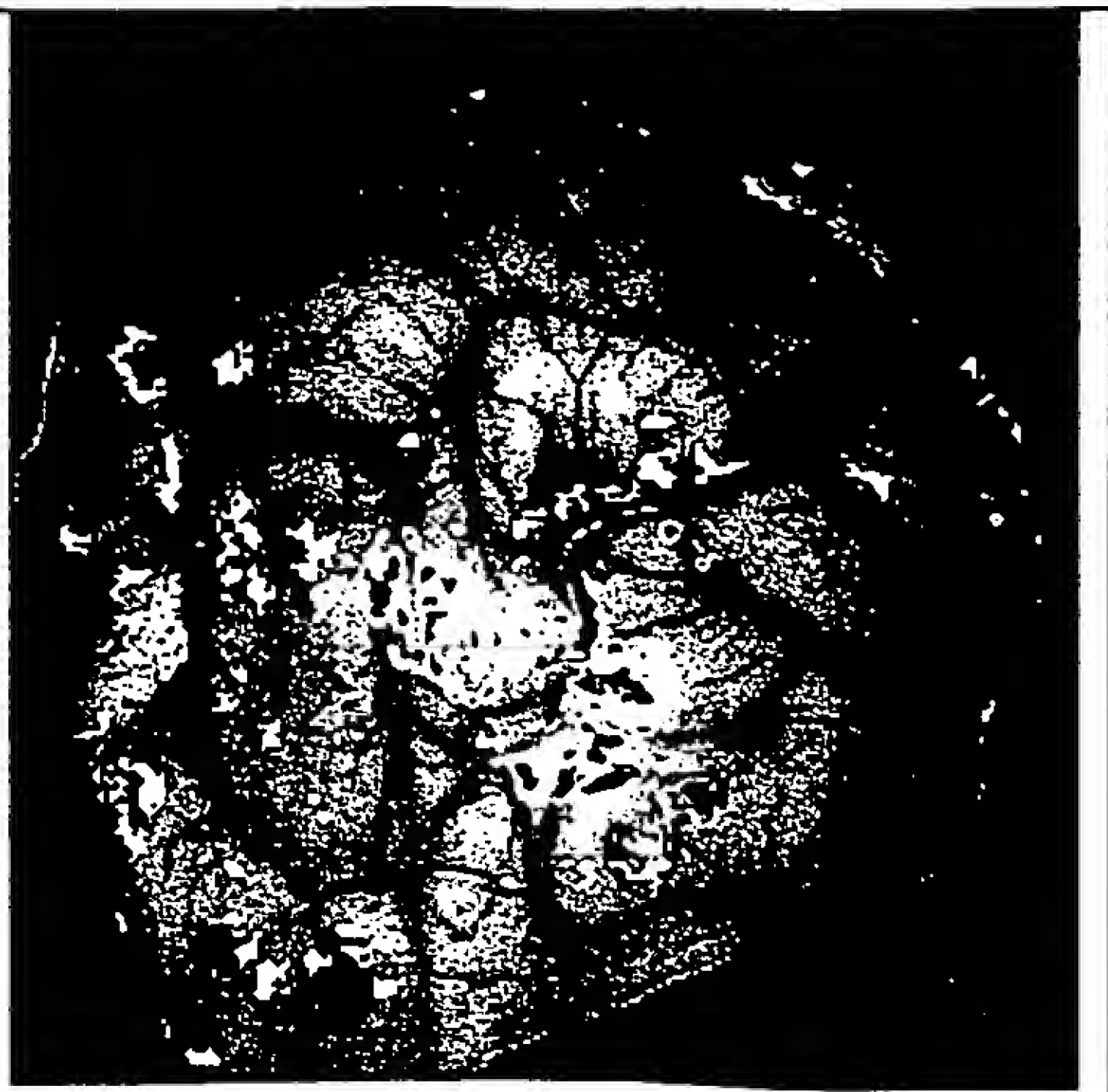

Fig. 51d.



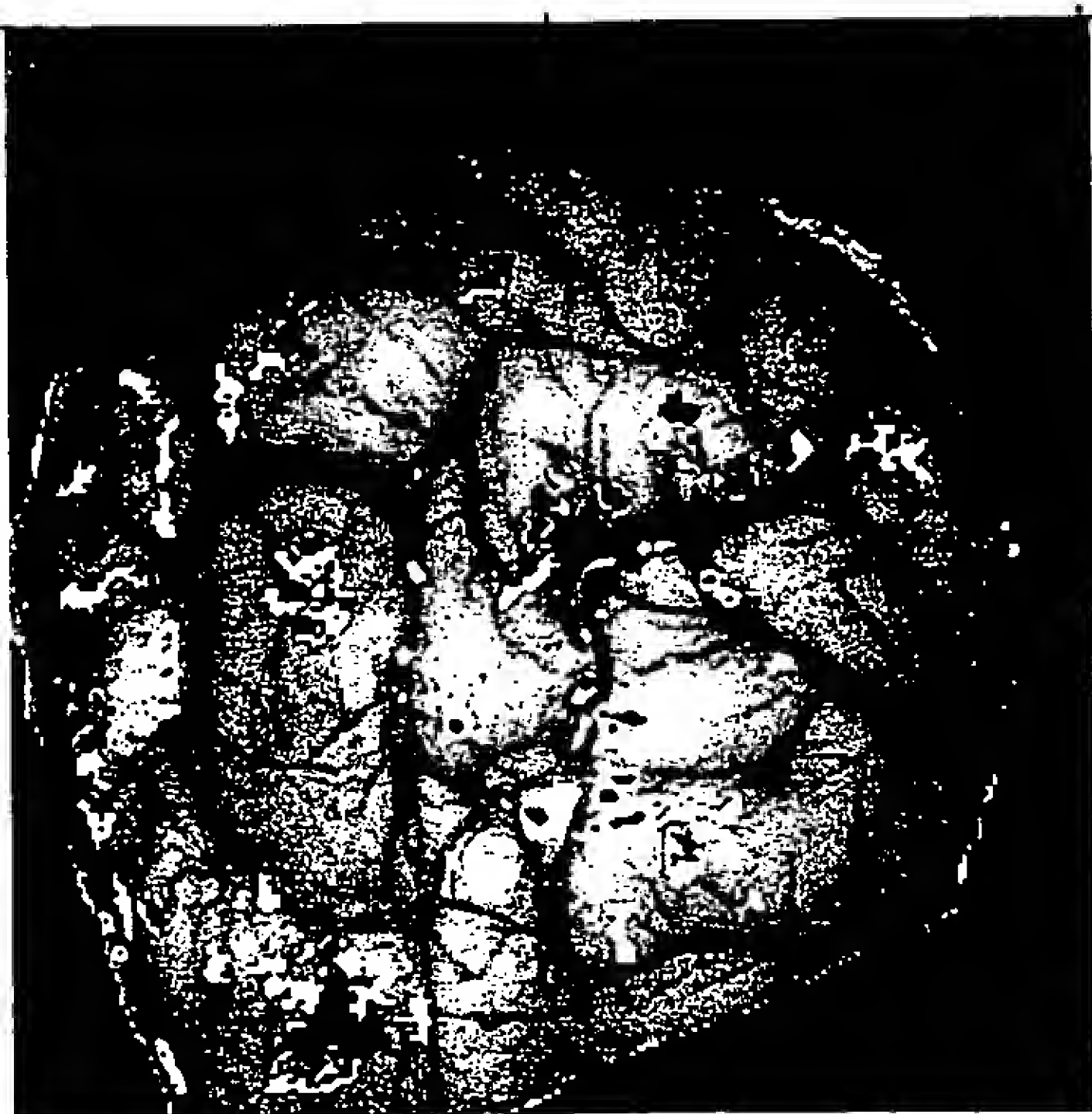

Fig. 51 e

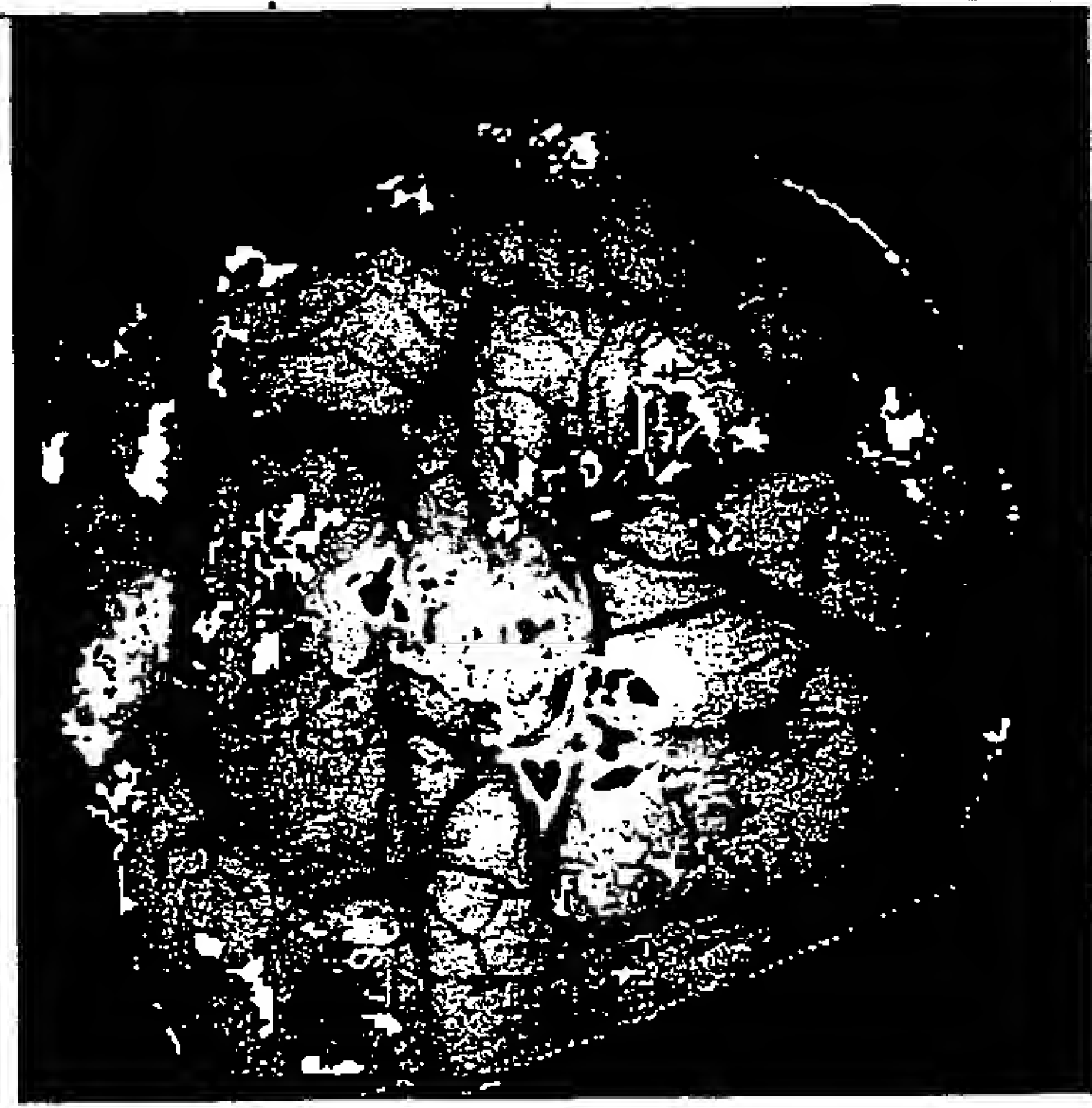

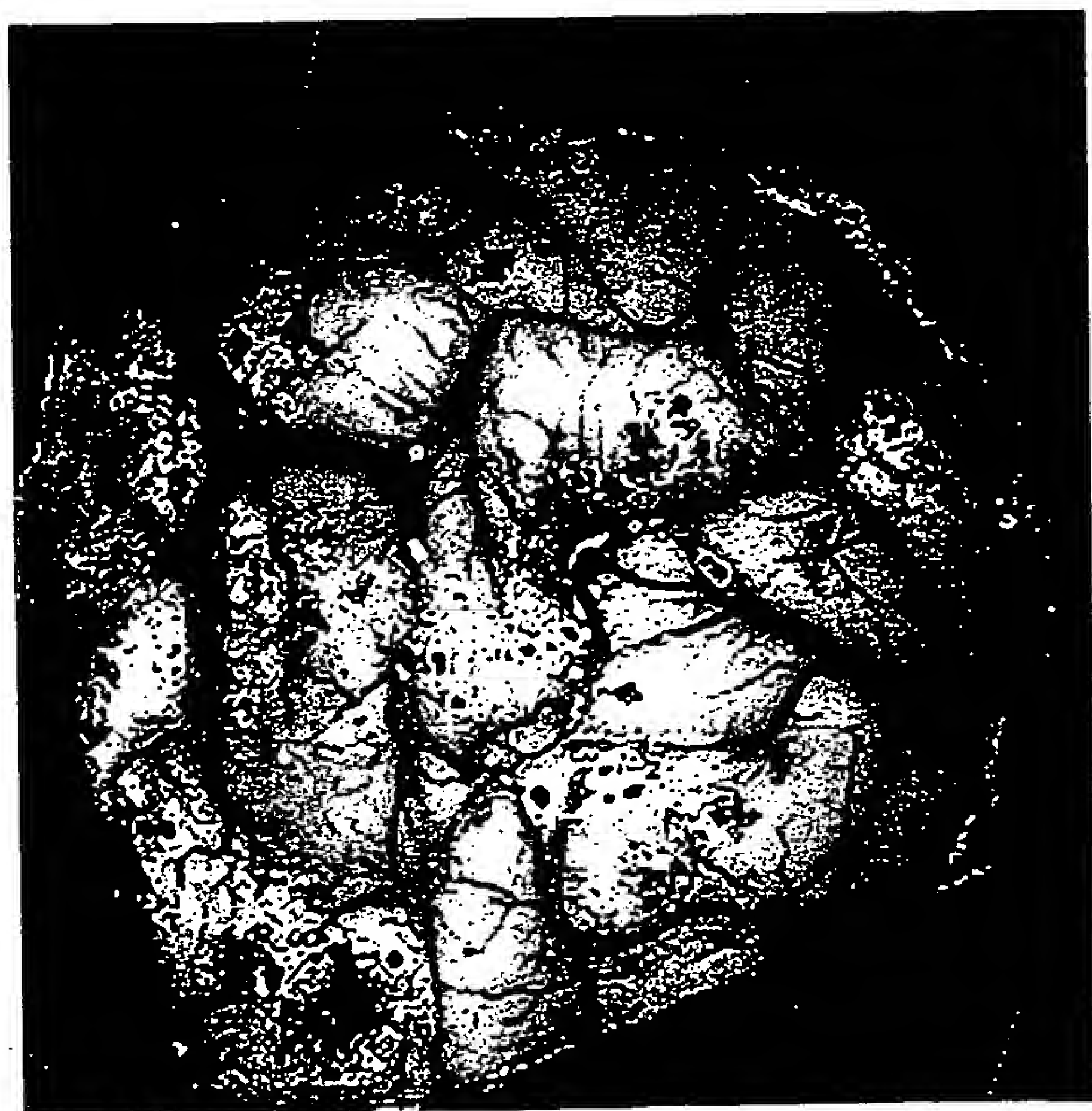

Fig. 52